Surgical Treatment of Solitary Malignant Melanoma Metastasis to the Pancreas – Single Department Experience and Literature Review

Luis Ferreira¹, Mar Achalandabaso¹, Henrique Alexandrino^{2,3}, Justin Geoghegan¹, Kevin Conlon^{1,4}

¹Department of HPB (Hepato-Pancreato-Biliary) and Liver Transplant, St Vincent's University Hospital, Dublin, Ireland

²Department of Surgery, HPB and Liver Transplant Unit, Hospital and University Center of Coimbra, Coimbra, Portugal

³Faculty of Medicine, University of Coimbra, Coimbra, Portugal

⁴Department of Surgery, Trinity College Dublin, Tallaght Hospital, Dublin, Ireland

ABSTRACT

Introduction Solitary malignant melanoma metastasis to the pancreas is rare and occurs in approximately 1% of patients with metastatic malignant melanoma. Historically, most patients are considered unresectable. However, resection of isolated metastasis could enable disease-free survival benefit, particularly in the absence of effective systemic therapies. **Methods** We present our department experience of pancreatic resection for isolated MM metastasis along with a review of the English published literature. Patients with extra-pancreatic disease and patients who did not undergo surgery were excluded. **Results and Discussion** A 46 year old woman, with a right arm MM excised nine years ago, presented to our unit with an isolated tail of the pancreas mass on routine follow-up computed tomography. Laparoscopic distal pancreatectomy and splenectomy were preformed and revealed a 28 mm metastatic MM, with negative resection margins. The patient is asymptomatic with no recurrence two years after the resection. No adjuvant treatment was given. The literature review revealed three case series and 22 case reports with a total of 38 patients. The follow-up ranged from 1-264 months with a 5 year survival of 37.5% reported. **Conclusions** In carefully selected patients surgery may offer an overall survival benefit. Resection of isolated pancreatic metastases should be considered as it may provide a significant survival benefit for a disease with high mortality and lack of effective systemic therapies. Multidisciplinary decision and treatment in high volume centres is mandatory.

INTRODUCTION

Malignant Melanoma (MM) is the 6^{th} most common cause of cancer in Western Europe (5^{th} in the United States) and the 16^{th} most common cause of cancer-related death in both Western Europe and the United States [1].

Solitary MM metastasis to the pancreas is rare and occurs in approximately 1% of patients with metastatic melanoma [2]. Historically most of these patients were

Received February 09th, 2019 - Accepted March 20th, 2019
Keywords Melanoma; Neoplasm Metastasis; Pancreas;
Pancreatectomy
Abbreviations BL biochemical leak; CT computed tomography;
CTLA-4 cytotoxic T lymphocyte antigen 4; DP distal pancreatectomy;
F female; FDG fluorodeoxyglucose; FDA food and drug
administration; IL interleukins; LDH lactate dehydrogenase; Lap
laparoscopic; M male; MM malignant melanoma; NK not known; PD
pancreaticoduodenectomy; PD-1 programmed cell death protein 1;
PPPD pylorus-preserving pancreaticoduodenectomy; S splenectomy;
TP total pancreatectomy
Correspondence Luis Ferreira
Department of HPB and Liver Transplant
St Vincent's University Hospital, Merrion Road
Dublin 4, Dublin, Ireland
Tel +012214000
E-mail luisferreira82@hotmail.com

deemed not suitable for resection. However, resection of isolated pancreatic metastasis could allow disease-free survival benefit, particularly in the absence of effective systemic therapies. We present a case of pancreatic resection for isolated malignant melanoma metastasis along with a review of the related literature.

MATERIALS AND METHODS

The authors systematically reviewed the published literature up to January 2019 using PubMed and following the PRISMA guidelines [3]. The search was performed under the following Medical Subject Headings (MeSH) terms: melanoma, metastases, pancreas, and pancreatectomy. All the literature published in the English language was reviewed and the references were cross-checked for additional studies. Most were case reports. Patients with extra-pancreatic disease (diagnosed and treated before or at the time of diagnosis of pancreatic metastases) and patients who did not undergo surgery were excluded. The following data were obtained from each study: authors, year of publication, number of patients, age and gender, primary site, interval between primary and metastases, tumour size, surgery performed follow-up, outcome and recurrence.

RESULTS

A forty-six-year-old, Caucasian, female patient with previous history of right arm MM was referred to our Unit after a pancreatic mass was detected in her routine follow-up with thoracoabdominopelvic Computed Tomography (CT).

In 2007 she had underwent excision of a MM from the right arm staged as a pT1b, Breslow thickness of 0.5 mm, with no lymphovascular or perineural invasion, or micro satellite lesions identified; mitotic rate was 1 per 10 HPF.

In 2015, she presented with right side axilla lymphadenopathy for which she underwent unilateral axillary dissection. The pathology report revealed a deposit of metastatic malignant melanoma, 67 mm, likely representing a replaced lymph node. Extra-capsular extension was not identified. Immuno-phenotyping was consistent with metastatic MM (S100+; melanin A-). A further 12 nodes sampled were negative for tumour. She received adjuvant treatment with interferon alpha-2b.

In 2016, on a follow up CT scan, a new isolated hypodense lesion in the tail of the pancreas measuring 1.7 cm was identified **(Figure 1)**.

A 18F-flurodeoxyglucose (FDG) positron emission tomography revealed a 2 cm focus of markedly increased FDG uptake in the tail of the pancreas, consistent with a solitary metastasis, with no other hypermetabolic suspicious areas identified **(Figure 2)**.

The patient was referred to our Unit at this time and in a multidisciplinary meeting the decision was made to proceed with a laparoscopic distal pancreatectomy and splenectomy. The patient did not have any other medical history, medication or allergies. She also had a recent brain CT and oesophagogastroduodenoscopy, both of which were normal.

She underwent a laparoscopic distal pancreatectomy and splenectomy in February 2017. She made an

uneventful recovery and was discharged home four days after the surgery with a surgical abdominal drain in situ, due to a Biochemical Leak (BL) pancreatic fistula [4]. She was reviewed in our out-patient clinic one week after discharge and the drain was removed.

Pathology report revealed a deposit of metastatic tumour in the pancreas consistent with metastatic malignant melanoma, 28 mm maximum dimension. Lymphovascular invasion was present. Two lymph nodes out of 21 were positive for metastatic melanoma. The resection margins were negative. The spleen was normal **(Figure 3)**.

The patient is currently well with no signs of recurrence two years after the resection and is undergoing followup at her local hospital. She did not receive any adjuvant treatment.

The literature search revealed three case series (more than two patients) and 22 single case reports, for a total of 38 patients with isolated MM metastases to the pancreas (Table 1). Among these patients, 11 had a primary skin MM, fivehadocular MM, one had nasal cavity MM, another had or al cavity MM and in 20 the primary site was not reported. The interval between the primary diagnosis and development of metastases ranged from 0-408 months. The surgeries performed were: nine pancreaticoduodenectomies; seven pylorus-preserving pancreaticoduodenectomies; one laparoscopic pancreaticoduodenectomy; one open distal pancreatectomy; four open distal pancreatectomies with splenectomy; one open distal pancreatectomy, splenectomy and total gastrectomy; three laparoscopic distal pancreatectomies with splenectomy; one total pancreatectomy and in eleven cases the surgical procedure performed was not reported. A five-year survival rate of 37.5% was reported in one of the case series [5]. Recurrent disease was observed in 11 patients, 14 had no recurrence and 13 had no information regarding recurrent disease. Sixteen patients were alive, 10 patients had died and in 12 patients no information was available.

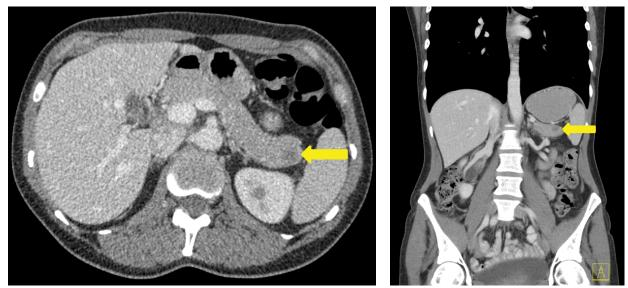

Figure 1. CT scan with a new isolated hypodense lesion in the tail of the pancreas measuring 1.7 cm.

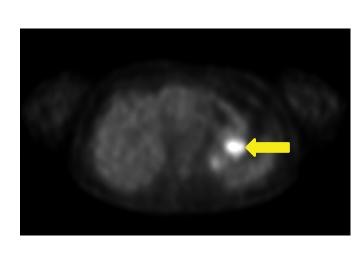

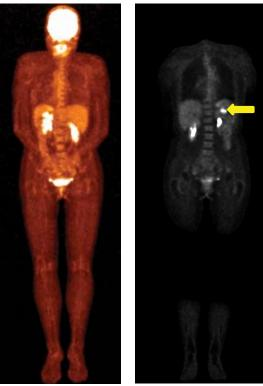

Figure 2. PET-scan with a 2 cm focus of markedly increased FDG uptake in the tail of the pancreas.

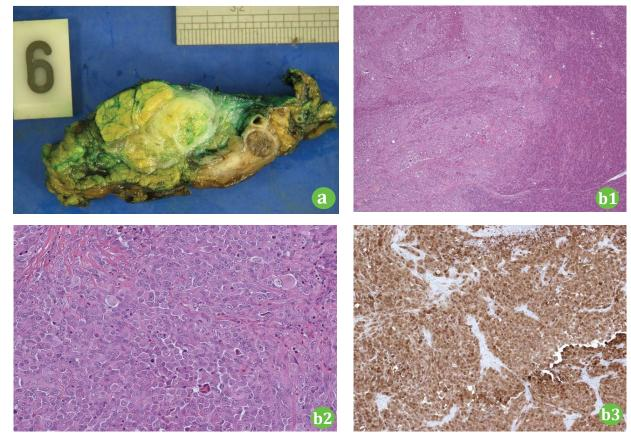

Figure 3. (a). Macroscopic image of tumour cut surface of resected specimen. **(b).** Histopathological appearance of resected tumour; **(b1).** Hematoxylin and eosin staining with tumour predominantly on the left with occasional residual pancreatic tissue and non-involved pancreas on the right (10x lens); **(b2).** Hematoxylin and eosin staining demonstrating a high mitotic rate (20x lens); **(b3).** Positive immunohistochemical staining of S-100 protein (10x lens).

DISCUSSION

Malignant Melanoma is the 6th most common cause of cancer in Western Europe (5th in the United States) and the 16th most common cause of cancer-related death in both Western Europe and the United States [1]. According to

the SEER program the incidence of MM has dramatically increased (7.89/100000 in 1975 – 25.23/100000 in 2017) [6] and in 2017 it is estimated that there will be 87,110 new cases of cutaneous melanoma and 9,730 people will die of this disease [7]. MM is the most rapidly increasing

malignancy in men, and the 2nd most common cancer in women, surpassed only by lung cancer. The median age at diagnosis is 59 years and the lifetime risk of developing MM is 1 in 53 for men and 1 in 34 for women. Overall, a patient loses 20.4 years of potential life as a result of MM mortality compared to 16.6 for all malignancies [8].

Risk factors include male sex, age above 60, phenotypic predisposition, previous personal or family history of MM, use of immunosuppression and environmental factors [8].

The outcomes of MM depend, as with other malignancies, on the stage at presentation according to the TNM classification [8]. In the United States, it is estimated that 84% of patients will present with localized disease, 9% with regional disease, and 4% with metastatic disease [8]. Patients with stage IV disease can be further subdivided into those with only cutaneous metastases (IVa), lung metastases (IVb), or other visceral metastases (IVc) with associated 5-year survival rates of 18.8%, 6.7%, and 9.5%, respectively [9]. MM frequently metastasizes to the Gastrointestinal (GI) tract, with studies showing GI tract involvement in 50% to 60% of patients with MM at autopsies. However, a clinical diagnosis of GI involvement is only made in 1.5% to 4.4% [10]. Although these patients continue to have a poor prognosis, with a mean survival of 8-10 months [9], long-term survival after complete resection for GI tract metastases is reported [5, 11].

Metastatic tumours to the pancreas represent about 2% of all pancreatic malignancies [12, 13, 14]. According to a review of 418 patients with secondary tumours of the pancreas, the site of origin was renal cell carcinoma (70%), followed by MM (9.1%), colorectal cancer (8.9%), breast cancer (4.5%), sarcoma (4.3%), and lung cancer (3.1%) [12]. In another review of 243 patients with resected metastatic pancreatic tumours, the site of origin was renal cell cancer (61.7%), colorectal cancer (7.8%), melanoma (4.9%), sarcoma (4.9%), lung cancer (3.3%), gastric cancer (3.3%), gallbladder cancer (3.3%), and breast cancer (2.5%) [15].

Solitary MM metastasis to the pancreas is rare and occurs in approximately 1% of patients with metastatic melanoma [2]. Historically, most of these patients were offered either systemic or palliative treatment and were deemed unsuitable for resection. This was partly due to the fact that the 5-year survival was less than 10% and there was considerable morbidity and mortality associated with pancreatic surgery [2, 16, 17]. On the other hand, with the combined evolution of imaging techniques and surgical expertise, these resections have been effectively and safely performed with improvements in survival [16, 17, 18, 19]. Fletcher *et al.* achieved a 5-year survival of 18%, with a median survival of 15 months, following complete resection of solitary pancreatic metastases from MM [20].

Still, the role of resection in the management of isolated metastatic MM involving the pancreas is not well defined [18, 21].

Another factor to be taken into consideration is systemic therapies for melanoma. They have evolved

slowly since the approval of dacarbazine by the U.S. Food and Drug Administration (FDA) in the seventies. Highdose interferon alpha-2b was sanctioned in the nineties for the adjuvant treatment of patients with MM. During that period, Fletcher *et al.* stated that surgical resection provides 5-year survival rates superior to any available nonsurgical therapy [20]. Since then, many other therapies have been or are being developed, namely, BRAF inhibitors, systemic and intralesional IL-2, Imiquimod/toll-like receptor activation, *Bacillus Calmette-Guérin*, interferon therapy, cancer vaccines, oncolytic vaccines, and adoptive cell therapy. More recently, the newer biologic agents, such as anti-CTLA4 therapy and anti-PD-1 have made an enormous impact on melanoma therapy [22].

Despite all the extensive research and drug development in the field of MM treatment, Duetsch et al. in a large study published in 2017 including 1623 patients with abdominal MM metastases, demonstrated that patients treated with surgical resection had better overall survival and that systemic treatment with newer agents did not have a significant effect on survival [23]. Several other authors have also found that long-term survival can be achieved when complete resection of pancreatic metastases is undertaken, typically in patients with renal cell cancer but also in patients with other primaries [11, 18, 19, 21, 24, 25]. Furthermore, some case reports, of patients undergoing pancreatic resection for isolated metastases from MM, support the idea that this approach improves overall survival [5, 26, 27, 28, 29]. One must also consider the benefits of a drug free period after surgical resection with curative intent.

When reviewing the literature, the authors identified few case series and single case reports in the surgical treatment of patients with isolated pancreatic MM metastases. Although pancreatic resections for juxta pancreatic MM metastases have been reported, these were excluded from our analysis [30]. Given the inherent difficulties in performing randomized prospective clinical trial in the management of this disease, it appears that in carefully selected patients with isolated pancreatic metastases amenable to complete resection, surgery may offer an overall survival benefit [5, 11, 18, 19, 21, 24, 25, 26, 27, 28, 29]. When selecting which patients should undergo surgery four principles should be considered. First, the patient age and comorbidities [23]; second, the tumour biology (primary site/pathology report of primary/ interval between primary and metastases) [2, 9, 10, 20, 23, 31, 32]; third the preoperative workup (imaging/LDH) [9, 10, 32, 33, 34, 35, 36]; and fourth a complete resection of all identifiable disease should be achievable [10, 20, 23].

Finally, given the rarity of this indication, the authors suggest that a large-scale multi-institutional, prospectively updated survey on surgical treatment of pancreatic metastases (in as much as the Livermet Survey for colorectal cancer liver metastases) could provide a more expanded knowledge on the prognostic factors involved, thus aiding in the decision-making process.

Authors	Year of publication	Number patients	0,	Primary site	Interval (Years)	Tumour size (cm)	Surgery	Follow-up (Months)	Outcome	Recurrence
Johansson et al. [37]	1970	1	79/F	Ocular	12	NK	PD	11	Alive	No
Bianca et al. [38]	1992	1	48/M	NK	NK	3	PD	12	Alive	Yes
Brodish et al. [39]	1993	1	75/F	Skin	34	5	DP+S	8	Alive	Yes
Harrison et al. [26]	1997	1	NK	NK	NK	NK	PD	108	Alive	No
Medina-Franco et al. [40]	1999	1	60/M	NK	NK	8	PPPD	6	Dead	Yes
Wood <i>et al</i> . ^[5]	2001	8	NK	NK	NK	NK	NK	5-year survival rate 37.5%	NK	NK
Hiotis et al. ^[19]	2002	1	NK	NK	NK	NK	PD	NK	Dead	Yes
Nikfarjam et al ^{. [12]}	2003	1	55/M	Ocular	13	NK	ТР	7	Alive	No
Carboni <i>et al</i> . ^[41]	2004	1	55/F	Sk n	9	8	PD	4	Dead	Yes
Crippa <i>et al</i> . ^[16]	2006	1	36/ F	Skin	2.7	NK	PPPO	14	Dead	Yes
Eidt et al. ^[17]	2007	4	NK	NK	4	8	PPPO	76	Alive	No
			NK	NK	14	5	PPPO	30	Alive	No
			NK	NK	3	7	PPPO	12	Dead	Yes
			NK	NK	4	5	PPPO	25	Dead	Yes
Reddy et al. [18]	2008	3	NK	NK	NK	Median 4	NK	NK	Median survival time of 0.9 year	NK
Vaaefi et al. ^[42]	2010	1	57/F	Ocular	28	2.2	Lap DP+S	NK	NK	NK
Lanitis et al. ^[27]	2010	1	69/M	Skin	5	4.5	PD	96	Alive	No
He <i>et al</i> . ^[43]	2010	1	39/M	Ocular	5	18	DP+S	25	Alive	No
Partale et al. [44]	2011	1	43/F	Skin	7	L7	DP+S	NK	Aline	No
Goyal et al. ^[45]	2012	2	73/F	Skin	22	4	PPPO	3	Dead	NK
			69/M	NK	NK	4.5	DP+S with total gastrectomy	26	Dead	Yes
Sugimoto <i>et al.</i> [31]	2013	1	46/M	Nasal	1.5	3.3	DP+S	10	Dead	Yes
Larsen <i>et al</i> . ^[28]	2013	1	37/F	Skin	5	NK	PD	264	Alive	No
Birnbaum <i>et al</i> . ^[29]	2013	1	, 45/ F	Skin	16	6	PD	96	Alive	No
De Moura et al. ^[46]	2016	1	58/F	Ocular	0	4	PD	NK	Alive	No
Yagi <i>et al</i> . ^[47]	2017	1	55/M	Oral cavity	0.5	2.8	DP	4	Dead	Yes
Mehta <i>et al</i> . ^[48]	2017	1	58/F	Skin	8	3.5	Lap DP+S	1	Alive	No
Liu <i>et al</i> . ^[49]	2018	1	54/M	Skin	6	3.1	Lap PO	6	Alive	No
Current	2019	1	46/ F	Skin	9	2.8	Lap DP+S	24	Alive	No
Total		38								

Table 1. Literature review-cases of pancreatic resection for solitary malignant melanoma metastasis to the pancreas (N=38).

DP distal pancreatectomy; F female; Lap laparoscopic; M male; NK not known; PD pancreaticoduodenectomy; PPPO pylorus-preserving pancreaticoduodenectomy; S splenectomy; TP total pancreatectomy

CONCLUSIONS

The authors fully acknowledge the limitations of this review. As stated above, the literature review revealed a heterogeneous collection of retrospective small case series and single case reports; the time interval between the first and the last article is nearly fifty years, with all the developments and expertise gained in the fields of adjuvant treatment and surgery. Furthermore, it is well recognised that cases/series with poorer outcomes are usually not reported in the literature; and we are also aware of the short follow-up in the case we describe. Nonetheless, there is sufficient encouraging experience with resection of isolated pancreatic metastases from MM that it should be considered in selected patients, as it may provide a significant survival benefit for a disease with high mortality and lack of effective systemic therapies. Multidisciplinary decision and treatment in high volume centres is mandatory.

Conflict of Interest

All authors are in agreement with the contents of the manuscript. There is no conflict of interest.

References

1. Globocan - Cancer Today n.d. http://gco.iarc.fr/today/home.

2. Nikfarjam M, Evans P, Christophi C. Pancreatic resection for metastatic melanoma. HPB 2003; 5:174–9. [PMID: 18332980]

3. Moher D, Liberati A, Tetzlaff J, Altman DG, PRISMA Group. Preferred Reporting Items for Systematic Reviews and Meta-Analyses: the PRISMA Statement. J Clin Epidemiol 2009; 62: 1006-12. [PMID: 19631508]

4. Bassi C, Marchegiani G, Dervenis C, Sarr M, Abu Hilal M, Adham M, et al. The 2016 update of the International Study Group (ISGPS) definition and grading of postoperative pancreatic fistula: 11 Years After. Surgery 2017; 161:584–91. [PMID: 28040257]

5. Wood TF, DiFronzo LA, Rose DM, Haigh PI, Stern SL, Wanek L, et al. Does complete resection of melanoma metastatic to solid intraabdominal organs improve survival? Ann Surg Oncol 2001; 8:658–62. [PMID: 11569781]

6. Horner MJ, Ries LAG, Krapcho M, Neyman N, Aminou R, Howlader N, et al. SEER Cancer Statistics Review, 1975-2006, National Cancer Institute 2009:2000.

7. National Cancer Institute - SEER stat facts. Patient Manag n.d.

8. Nelson WG, De Marzo AM, Isaacs WB. Prostate cancer. N Engl J Med 2003; 349:366-81. [PMID: 12878745]

9. Balch CM, Gershenwald JE, Soong SJ, Thompson JF, Atkins MB, Byrd DR, et al. Final version of 2009 AJCC melanoma staging and classification. J Clin Oncol 2009; 27:6199–206. [PMID: 19917835]

10. McLoughlin JM, Zager JS, Sondak VK, Berk LB. Treatment options for limited or symptomatic metastatic melanoma. Cancer Control 2008; 15:239–47. [PMID: 18596676]

11. Gutman H, Hess KR, Kokotsakis JA, Ross MI, Guinee VF, Balch CM. Surgery for abdominal metastases of cutaneous melanoma. World J Surg 2001; 25:750–8. [PMID: 11376411]

12. Sperti C, Polizzi ML, Beltrame V, Moro M, Pedrazzoli S. Pancreatic resection for metastatic melanoma. Case report and review of the literature. J Gastrointest Cancer 2011; 42:302–6. [PMID: 20524082]

13. Stankard CE, Karl RC. The treatment of isolated pancreatic metastases from renal cell carcinoma: a surgical review. Am J Gastroenterol 1992; 87:1658–60. [PMID: 1442695]

14. Z'graggen K, Fernández-del Castillo C, Rattner DW, Sigala H, Warshaw AL. Metastases to the pancreas and their surgical extirpation. Arch Surg 1998; 133:413-417; discussion 418-419. [PMID: 9565122]

15. Reddy S, Wolfgang CL. The role of surgery in the management of isolated metastases to the pancreas. Lancet Oncol 2009; 10:287–93. [PMID: 19261257]

16. Crippa S, Angelini C, Mussi C, Bonardi C, Romano F, Sartori P, et al. Surgical treatment of metastatic tumors to the pancreas: A single center experience and review of the literature. World J Surg 2006; 30:1536–42. [PMID: 16847716]

17. Eidt S, Jergas M, Schmidt R, Siedek M. Metastasis to the pancreasan indication for pancreatic resection? Langenbecks Arch Surg 2007; 392:539–42. [PMID: 17242893]

18. Reddy S, Edil BH, Cameron JL, Pawlik TM, Herman JM, Gilson MM, et al. Pancreatic Resection of Isolated Metastases from Nonpancreatic Primary Cancers. Ann Surg Oncol 2008; 15:3199–206. [PMID: 18784960]

19. Hiotis SP, Klimstra DS, Conlon KC, Brennan MF. Results after pancreatic resection for metastatic lesions. Ann Surg Oncol 2002; 9:675–9. [PMID: 12167582]

20. Fletcher WS, Pommier RF, Lum S, Wilmarth T. Surgical Treatment of Metastatic Melanoma. Am J Surg 1998; 175:413–7. [PMID: 9600290]

21. Showalter SL, Hager E, Yeo CJ. Metastatic Disease to the Pancreas and Spleen. Semin Oncol 2008; 35:160–71. [PMID: 18396201]

22. Maverakis E, Cornelius LA, Bowen GM, Phan T, Patel FB, Fitzmaurice S, et al. Metastatic melanoma – A review of current and future treatment options. Acta Derm Venereol 2015; 95:516–24. [PMID: 25520039]

23. Deutsch GB, Flaherty DC, Kirchoff DD, Bailey M, Vitug S, Foshag LJ, et al. Association of Surgical Treatment, Systemic Therapy, and Survival in Patients With Abdominal Visceral Melanoma Metastases, 1965-2014 : Relevance of Surgical Cure in the Era of Modern Systemic Therapy. JAMA Surg 2017; 111:980–4. [PMID: 28384791]

24. Varker K a, Muscarella P, Wall K, Ellison C, Bloomston M. Pancreatectomy for non-pancreatic malignancies results in improved survival after R0 resection. World J Surg Oncol 2007; 5:145. [PMID: 18162131]

25. Zerbi A, Ortolano E, Balzano G, Borri A, Beneduce AA, Di Carlo V. Pancreatic Metastasis from Renal Cell Carcinoma: Which Patients Benefit From Surgical Resection? Ann Surg Oncol 2008; 15:1161–8. [PMID: 18196343] 26. Harrison LE, Merchant N, Cohen AM, Brennan MF. Pancreaticoduodenectomy for nonperiampullary primary tumors. Am J Surg 1997; 174:393–5. [PMID: 9337160]

27. Lanitis S, Papaioannou N, Sgourakis G, Seitz A, Zacharakis E, Karaliotas C. Prolonged survival after the surgical management of a solitary malignant melanoma lesion within the pancreas: A case report of curative resection. J Gastrointest Liver Dis 2010; 19:453–5. [PMID: 21188341]

28. Larsen AK, Krag C, Geertsen P, Jakobsen LP. Isolated malignant melanoma metastasis to the pancreas. Plast Reconstr Surgery Glob Open 2013; 1:e74. [PMID: 25289269]

29. Birnbaum DJ, Moutardier V, Turrini O, Gonçalves A, Delpero JR. Isolated pancreatic metastasis from malignant melanoma: is pancreatectomy worthwile? J Surg Tech Case Rep 2013; 5:82–4. [PMID: 24741425]

30. Belágyi T, Zsoldos P, Makay R, Issekutz Á, Oláh A. Multiorgan Resection (Including the Pancreas) for Metastasis of Cutaneous Malignant Melanoma. JOP 2006; 7:234–40. [PMID: 16525211]

31. Sugimoto M, Gotohda N, Kato Y, Takahashi S, Kinoshita T, Shibasaki H, et al. Pancreatic resection for metastatic melanoma originating from the nasal cavity: A case report and literature review. Anticancer Res 2013; 33:567–74. [PMID: 23393350]

32. Bhatia S, Tykodi SS, Thompson JA. Treatment of metastatic melanoma: an overview. Oncology (Williston Park) 2009; 23:488–96. [PMID: 19544689]

33. Brady MS, Akhurst T, Spanknebel K, Hilton S, Gonen M, Patel A, et al. Utility of preoperative [(18)]f fluorodeoxyglucose-positron emission tomography scanning in high-risk melanoma patients. Ann Surg Oncol 2006; 13:525–32. [PMID: 16474909]

34. Fogarty GB, Tartaglia C. The utility of magnetic resonance imaging in the detection of brain metastases in the staging of cutaneous melanoma. Clin Oncol 2006; 18:360–362. [PMID: 16703756]

35. Fuster D, Chiang S, Johnson G, Schuchter LM, Zhuang H, Alavi A. Is 18F-FDG PET more accurate than standard diagnostic procedures in the detection of suspected recurrent melanoma? J Nucl Med 2004; 45:1323– 7. [PMID: 15299056]

36. Perng P, Marcus C, Subramaniam RM. 18F-FDG PET/CT and melanoma: Staging, immune modulation and mutation-targeted therapy assessment, and prognosis. Am J Roentgenol 2015; 205:259–70. [PMID: 26204273]

37. Johansson H, Krause U, Olding L. Pancreatic metastases from a malignant melanoma. Scand J Gastroenterol 1970; 5:573-5. [PMID: 5474426]

38. Bianca A, Carboni N, Di Carlo V, Falleni M, Ferrero S, Liverani C, et al. Pancreatic malignant melanoma with occult primary lesion. A case report. Pathologica 1992; 84:531–7. [PMID: 1491895]

39. Brodish RJ, McFadden DW. The pancreas as the solitary site of metastasis from melanoma. Pancreas 1993; 8: 276–8. [PMID: 8460104]

40. Medina-Franco H, Halpern NB, Aldrete JS. Pancreaticoduodenectomy for metastatic tumors to the periampullary region. J Gastrointest Surg 1999; 3: 119-22. [PMID: 10457332]

41. Carboni F, Graziano F, Lonardo MT, Lepiane P, Santoro R, Lorusso R, et al. Pancreaticoduodenectomy for pancreatic metastatic melanoma. J Exp Clin Cancer Res 2004; 23: 539–43. [PMID: 15595647]

42. Vagefi PA, Stangenberg L, Krings G, Forcione DG, Wargo JA. Ocular melanoma metastatic to the pancreas after a 28-year disease-free interval. Surgery 2010; 148:151–4. [PMID: 19744448]

43. He MX, Song B, Jiang H, Hu XG, Zhang YJ, Zheng JM. Complete resection of isolated pancreatic metastatic melanoma: a case report and review of the literature. World J Gastroenterol 2010; 16:4621–4. [PMID: 20857537]

44. Portale TR, Di Benedetto V, Mosca F, Trovato MA, Scuderi MG, Puleo S. Isolated pancreatic metastasis from melanoma. G Chir 2011; 32:135–7. [PMID: 21453593]

45. Goyal J, Lipson EJ, Rezaee N, Edil BH, Schulick R, Wolfgang CL, et al. Surgical Resection of Malignant Melanoma Metastatic to the Pancreas: Case Series and Review of Literature. J Gastrointest Cancer 2011; 43:431– 6. [PMID: 21912850]

46. De Moura DT, Chacon DA, Tanigawa R, Coronel M, Cheng S, Artifon ÉL, et al. Pancreatic metastases from ocular malignant melanoma: the use of endoscopic ultrasound-guided fine-needle aspiration to establish a definitive cytologic diagnosis: a case report. J Med Case Rep 2016; 10:332. [PMID: 27906105]

47. Yagi T, Hashimoto D, Taki K, Yamamura K, Chikamoto A, Ohmuraya M, et al. Surgery for metastatic tumors of the pancreas. Surg Case Rep 2017; 3:31. [PMID: 28214950]

48. Mehta M, Omer E. Isolated Metastatic Melanoma to the Pancreas Diagnosed by Endoscopic Ultrasonography: A Case Report. JOP 2017; 18:144-6.

49. Liu X, Feng F, Wang T, Qin J, Yin X, Meng G, et al. Laparoscopic pancreaticoduodenectomy for metastatic pancreatic melanoma: A case report. Medicine (Baltimore) 2018; 97:e12940. [PMID: 30383642]