Fibrin Glue Closure for Intractable Pancreatic Fistulae after Pancreaticoduodenectomy

Kojun Okamoto, Isamu Koyama, Kiyoka Hara, Masayasu Aikawa, Katsuya Okada, Yukihiro Watanabe, Mitsuo Miyazawa

Department of Gastroenterological Surgery, Saitama International Medical Center, Saitama Medical University, Saitama, Japan

ABSTRACT

Context: Treatment of pancreatic fistulae after pancreaticoduodenectomy is extremely important because it determines the patient's postoperative course. In particular, treatment of Grade B cases should be conducted in a timely manner to avoid deterioration to grade C. **Objective** We report the successful treatment of six cases of postoperative intractable, Grade B pancreatic fistulae, in which fistula closure was achieved through the use of tissue adhesive. **Methods** Six subjects presented at our hospital with Grade B pancreatic fistulae after pancreaticoduodenectomy. In all cases, the drain amylase values were high immediately after the operation, and the replacement of the drain was enforced. Closure of the fistula was performed by pouring tissue adhesive into the fistula from the drain, after the fistula had been straightened. **Results** Closure of the fistula was achieved in all six cases at the first attempt. The average fistula length was 13.2 cm, the average volume of pancreatic fluid discharge just before treatment was 63.3 ml, the average amylase value in the drainage was 40338.5 IU/L, and the subjects were discharged from hospital an average of 8.8 days after treatment. There were no recurrences after treatment. **Conclusion** Intractable pancreatic fistulae can be effectively treated using the tissue adhesive method.

INTRODUCTION

Pancreaticoduodenectomy is an operative method with many postoperative complications compared with other surgical procedures. In particular, postoperative pancreatic fistulae may develop and can result in extension of postoperative hospital stay or in-hospital death. The International Study Group for Pancreatic Fistula (ISGPF) has proposed definitions and classifications for pancreatic fistulae and other common morbidities that occur after pancreatic surgery [1]. It is very important that patients with Grade B pancreatic fistulae receive prompt and adequate medical treatment to prevent deterioration to Grade C, which can lead to post-operative death. Tissue adhesive has been used effectively to treat other types of fistulae, including bronchial and gastrointestinal fistulae [2-8]. In this report, we have studied in more detail the outcomes of using tissue adhesives for pancreatic fistula closure.

MATERIALS AND METHODS

This report concerns six patients who underwent pancreaticoduodenectomy at our hospital between April

Received September 24th, 2014 – **Accepted** November 28th, 2014 **Keywords** Fibrin Tissue Adhesive; Pancreaticoduodenectomy; Pancreas

Correspondence Kojun Okamoto

Department of Gastroenterological Surgery, Saitama International Medical Center, Saitama Medical University, 1397-1 Yamane, Hidaka-shi, Saitama, 350-1298, Japan

Phone +81-984-4111 **Fax** +81-984-4741

E-mail kokamoto@saitama-med.ac.jp

2007 and July 2013. All patients developed persistent postoperative pancreatic fistulae, which were classified as Grade B according to the ISGPF definitions and underwent treatment using tissue adhesive. Among the six cases, there were two of pancreatic cancer, one of intraductal papillary mucinous neoplasm, one of a gastrointestinal stromal tumor of the duodenum, one of cancer of the ampulla of vater, and one of mixed-adenoneuroendocrine carcinoma of the pancreas. The reconstruction method of pancreaticoduodenectomy included one case of the pancreatico gastrostomy and five cases of the pancreatico jejunostomy. We performed the pancreatico gastrostomy by the invagination method. And we performed the pancreatico jejunostomy by duct and parenchyma-towhole layer of jejunum anastomosis and full thickness pancreas-to-seromuscular ieiunal anastomosis. Immediately after the operation, in all cases the amylase value of the pancreatic fluid drainage was high, and led to a diagnosis of pancreatic fistula.

For pancreatic fluid drainage, 19Fr of Braked Drain™ (ETHICON, Inc.USA) (Figure 1a) was used; it was replaced with a Nelaton catheter™ (NIPRO Co., Ltd., Japan) one week or more after the operation (Figure 1b). The 19Fr drain was initially replaced with a 16Fr-diameter drain, and then the diameter of the drain was gradually narrowed to 10Fr. In many cases, the postoperative volume of fluid drainage decreases gradually and drain removal will become possible. However, for our six cases drain removal was difficult due to persistent drainage of pancreatic fluid, and fistula closing was performed using tissue adhesive.

The six cases that underwent the treatment had remained in hospital for an average of 54.2 ± 32.9 days post-

pancreaticoduodenectomy until the fistulae were closed using this tissue adhesive method. The fistula closing could not be carried out whilst the cavity surrounding the pancreatico jejunostomy remained (Figure 1c). We injected fibrin glue from the drain which we narrowed to 10Fr, when the cavity had disappeared, and the fistula had been straightened (Figure 1d). Then the fistula closing could only be performed.

The tissue adhesive used for fistula closure was BOLHEAL™ 5cc (Teijin Pharma Ltd., Japan). It was applied so that the entire length of the fistula could be closed from just before the pancreatico jejunostomy, from where the fistula had been generated. If the tissue adhesive is allowed to flow into the main pancreatic duct, it may result in acute pancreatitis. On the other hand, if the adhesive is poured at a place too far from the main pancreatic duct, a dead space will arise. Therefore, to avoid either of these complications, it is advised with this technique that the adhesive is injected at a point about 1cm away from the main pancreatic duct.

Also, we used lyophilized human blood coagulation factor XIII concentrate other than performing drainage and using fibrin glue.

ETHICS AND STATISTICS

For statistical software, Graph Pad Prism 5 (MDF Co., Ltd. Japan) was used. Data were expressed as the mean \pm standard deviation.

RESULTS

The results are summarized in Table 1. Successful closure of the fistula was achieved in all six cases at the first attempt. The average length of the treated fistulae was 13.2 ± 5.1

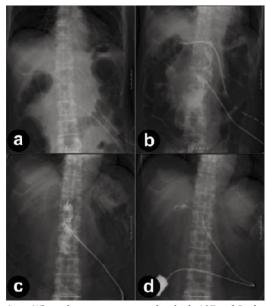

Figure 1. a. When the operation was finished, 19Fr of Braked Drain (ETHICON, Inc.USA) was placed on the upper and lower sides of pancreaticoduodenectomy portion. b. These were replaced with a Nelaton catheter™ (NIPRO Co., Ltd., Japan) one week or more after the operation. c. The fistula closing cannot be carried out whilst the cavity surrounding the pancreaticojejunostomy portion remains. d. The fistula closing was performed at the time that the cavity disappeared and the fistula straightened.

cm. The average amylase value in the drainage just before treatment was 40338.5 \pm 38122.9 IU/L, and the volume of drainage averaged 63.3 \pm 20.8 ml. No cases of pancreatitis or abscess formation were found after treatment. Patients were discharged from hospital an average of 8.8 \pm 5.0 days after treatment for fistula closure (Table 1). We followed up the patients by CT every three months, but there were no cases of recurrence after treatment.

DISCUSSION

The pancreatic fistula grading defined by ISGPF [1] is widely accepted and many surgeons use it for diagnostic treatment. Among the treatment options, it is important to consider those aimed at Grade B cases, where intensive therapeutic intervention will determine a patient's short-term prognosis. Failure of treatment for cases of Grade B may lead to in-hospital death due to a shift to Grade C. It may also lead to long-term hospitalization and make the social reintegration of the patient difficult.

For pancreatic fistula treatment using tissue adhesive, as performed here, we employed the method of directly injecting fibrin glue into the fistula. The successful closure of fistulae (vesicovaginal) using fibrin glue was first reported by Petterson [2]. However, we had also reported a case where fibrin glue, created from the autologous blood of the patient, was successful in fistula closure [9] and realized the efficacy of the method. Since these reports, the efficacy of this method has been proved in bronchial fistula, gastrointestinal fistula, and alimentary canal suture insufficiency, etc [3-8]. Besides promoting early adhesion between tissues via the generated fibrin mass itself, the mechanism of fistula closure using fibrin glue is thought to stimulate penetration of the fibrin mass by fibroblasts. In turn, this series of actions will promote healing through the absorption of proteins, including fibronectin, and accelerate the production of collagen in the area of the wound [10].

All six cases of post-pancreaticoduodenectomy refractory fistulae, which we treated with tissue adhesive, responded well to treatment. Successful closure of the fistula was even achieved in a case where the volume of pancreatic juice discharge prior to treatment was 100 ml a day. Before we treated this patient, prolonged bed rest was required; after treatment, the patient was discharged from hospital within 8 days. Thus, this treatment was also considered to be effective in terms of shortening the length of hospital stay. We believe our results indicate that treatment of a pancreatic fistula using tissue adhesive is a simple and highly effective treatment.

The important thing for success with this treatment is that an angiographic examination of the gastrointestinal tract, including the pancreatic duct, is carried out before treatment. However, this method cannot be performed in cases where the alimentary canal side is completely closed or pancreatico jejunostomy is separated completely. After closing the fistula, it is important to make sure that

Table 1. Outcome of six cases with refractory fistulae undergoing treatment with tissue adhesive.

Case	Disease	Period of time between pancreaticoduodenectomy and application of tissue adhesive (days)	Length of fistula (cm)	Amylase value in the drainage (IU/L)	Volume of drainage (ml)	Time between tissue adhesive treatment and discharge of patient from hospital (days)
1	PC	38	6	67492	25	12
2	IPMN	107	8	3325	35	14
3	GIST of the duodenum	34	17	39055	86	2
4	PC	78	17	30594	93	8
5	AV	51	18	100000	52	4
6	MANEC	17	13	1565	89	13
Mean ± SD		54.2 ± 32.9	13.2 ± 5.1	40338.5 ± 38122.9	63.3 ± 20.8	8.8 ± 5.0

PC: pancreatic cancer,

IPMN; intraductal papillary mucinous neoplasm

GIST; gastrointestinal stromal tumor

AV; carcinoma of the ampulla of Vater

MANEC; mixed-adeno neuroendocrine carcinoma of pancreas

pancreatic juices can flow unhindered into the digestive tract before starting any medical treatment. Moreover, it is important to consolidate the fistula. Complicated fistulae, where several fistulae have been produced, are difficult to treat. Moreover, medical treatment is difficult for those cases where a cavity has formed along the route of fistula. It is key to the success of this treatment method that the fistula is straightened from the pancreatico jejunostomy portion to the skin. Moreover, generally, longer fistulae are also thought to be cured easily [11], and in our case one of the reasons for successful treatment was considered to be that the fistula length was comparatively long, at an average of 13.2cm. It is thought that the postoperative retention position of the drain is an important consideration, as the method involved pouring the tissue adhesive into the fistula via the drainage route placed at the time of operation.

Fibrin glue created by autologous blood, which has been successfully used as a tissue adhesive, is excellent in terms of safety and from the point of view that it can be made in large volumes [9]. However, it takes time to produce and it is not easy to use in a clinical setting. Commercially produced tissue adhesive, with an established safety profile is now a readily available alternative and, because only 5 ml are needed for treatment in most cases, it seems unnecessary to create large volumes of fibrin glue from autologous blood.

CONCLUSION

We have achieved successful closure of postoperative pancreatic fistulae using a tissue adhesive method. Furthermore, this success has been associated with good patient outcomes in Grade B cases. Medical treatment of pancreatic fistulae by tissue adhesive is effective and easy to perform. It should be considered as a treatment option, particularly in cases of intractable pancreatic fistulae that are at risk of progression to more serious grades.

Conflict of Interest

There are no conflicts of interest to declare.

References

- 1. Bassi C, Dervenis C, Butturini G, Fingerhut A, Yeo C, Izbicki J, et al. Postoperative pancreatic fistula: an international study group (ISGPF) definition. Surgery 2005; 138(1):8-13. [PMID: 16003309]
- 2. Pettersson S, Hedelin H, Jansson I, Teger-Nilsson AC. Fibrin occlusion of a vesicovaginal fistula. Lancet 1979; 28: 933. [PMID: 86711]
- 3. Goussard P, Gie RP, Kling S, Kritzinger FE, van Wyk J, Janson J, et al. Fibrin glue closure of persistent bronchopleural fistula following pneumonectomy for post-tuberculosis bronchiectasis. Pediatr Pulmonol 2008; 43: 721-5. [PMID: 18500738]
- 4. Athanassiadi K, Kalavrouziotis G, Bellenis I. Bronchopleural fistula after pneumonectomy: a major challenge. Acta Chir Hung 1999; 38: 5-7. [PMID: 10439084]
- 5. Lang H, Piso P, Stukenborg C, Raab R, Jähne J. Management and results of proximal anastomotic leaks in a series of 1114 total gastrectomies for gastric carcinoma. Eur J Surg Oncol 2000; 26: 168-71. [PMID: 10744938]
- 6. Rábago LR, Ventosa N, Castro JL, Marco J, Herrera N, Gea F. Endoscopic treatment of postoperative fistulas resistant to conservative management using biological fibrin glue. Endoscopy 2002; 34: 632-8. [PMID: 12173084]
- 7. Lippert E, Klebl FH, Schweller F, Ott C, Gelbmann CM, Schölmerich J, et al. Fibrin glue in the endoscopic treatment of fistula and anastomotic leakages of the gastrointestinal tract. Int J Colorectal Dis 2011; 26: 303-11. [PMC: 4055996]
- 8. Karvonen J, Gullichsen R, Salminen P, Grönroos JM. Endoscopic treatment of pseudocystocolonic fictula with fibrin glue. Gastrointest Endosc. 2010; 72: 664-5. [PMID: 20421099]
- 9. Okamoto K, Watanabe Y, Nakachi T, Kasuga T, Motohashi G, Chikazawa G. et al. The use of autologous fibrin glue for the treatment of postoperative fecal fistula following an appendectomy: report of a case. Surg Today 2003; 33: 550-2. [PMID: 14507004]
- 10. Kubo M, Van de Water L, Plantefaber LC, Mosesson MW, Simon M, Tonnessen MG, et al. Fibrinogen and fibrin are anti-adhesive for keratinocytes: a mechanism for fibrin eschar slough during wound repair. J Invest Dermatol 2001; 117(6): 1369-81. [PMID: 11886497]
- 11. Berry SM, Fischer JE. Classification and pathophysiology of enterocutaneous fistulas. Surg Clin North Am 1996; 76(5): 1009-18. [PMID: 8841361]