Early Resected Pancreatic Head Adenocarcinoma with Development of Sole Osteoblastic/Osteolytic Metastatic Disease: A Case Report and Review of the Literature

Kevin Y Wang¹, Fatima Fayaaz², Jeffrey Chi², Patrick Lee³, Muhammad W Saif^{4*}

¹Department of Internal Medicine, Northshore University Hospital, 300 Community Drive, Manhasset NY, USA

²Department of Hematology Oncology, Northshore University Hospital, 300 Community Drive, Manhasset NY, USA

³Department of Radiology, Thomas Jefferson University Hospital, 111S 11th St, Philadelphia, PA, USA ⁴Professor, Department of Hematology Oncology, Northshore University Hospital, 300 Community Drive, Manhasset NY, USA

ABSTRACT

Pancreatic adenocarcinoma is associated with high rates of mortality due to a high rate of recurrence even in early stage resected disease. Metastatic disease of the pancreas usually presents initially with spread to the surgical bed, liver, and lungs, and further metastatic disease to the bone is rare. Here, we present a case of pancreatic cancer recurrence with isolated osteoblastic and osteolytic bone metastasis without visceral organ spread in a patient with early stage resected pancreatic head adenocarcinoma. We review the literature for such cases and propose possible mechanisms and treatments.

INTRODUCTION

Pancreatic adenocarcinoma is a significant cause of morbidity and mortality. While only representing 3.2% of all new cancer diagnoses in 2021, it is responsible for 7.9% of cancer deaths with a 5 year survival of 10.8% (2011-2017) [1]. Pancreatic cancer is the 3rd leading cause of death behind lung cancer (23%) and colorectal cancer (9%) [1]. The current 5-year relative survival rates for localized, regional, and advanced stages are 37%, 12%, and 3%, respectively [2] The median overall survival (OS) is 6.7-11.1 months for advanced disease compared to 25-28 months in early-stage disease [3-5]. Even for patients with locally resectable disease, pancreatic adenocarcinoma has a high recurrence and metastases rate, with typical areas being the surgical bed, liver, and lungs [6]. Further metastatic disease to the bone is rare, usually presenting as osteolytic metastasis, and is reported to occur in around 3% of cases [7]. Cases of isolated metastatic disease to the bone is much rarer and is the subject of the following case.

CASE PRESENTATION

An 81-year-old female with a history of mild dementia, Systemic Lupus Erythematosus, multiple pulmonary

Received July 23rd, 2021; Accepted August 04th, 2021

Keywords: Pancreas; Pancreatic cancer **Correspondence** Muhammad W Saif

Northwell Cancer Institute, Monter Cancer Center,

North New Hyde Park, New York, USA

Tel: +6464779400

E-mail: wsaif@northwell.edu

emboli and deep venous thrombi, was initially diagnosed with stage IB pancreatic head adenocarcinoma in the spring of 2019. She initially presented with symptoms of abdominal pain. Imaging of the abdomen with ultrasound, MRI, and CT scans showed double duct sign with no discrete pancreatic masses. FNA biopsies showed atypical cell pathology. Endoscopic US showed pancreatic head mass 11 x 14 mm without evidence of local vessel invasion [Figure 1]. Ca 19-9 was initially normal, with repeat Ca 19-9 level at >2000 U/mL (reference range 0-37 U/mL). Patient underwent Whipple surgery with removal of a 3x2.5cm pancreatic head tumor with negative surgical margins. Pathology was consistent with invasive moderately differentiated pancreatic ductal adenocarcinoma. There were 17 lymph nodes negative for carcinoma consistent with stage 1B (pT2N0M0) disease. Ca 19-9 returned to normal levels. Repeat PET-CT and CT scans showed no signs of recurrent disease.

However, around 1 years after Whipple surgery, the patient's Ca 19-9 markers rose to 69 U/mL and then 210 U/mL which prompted a PET-CT scan which showed mixed sclerotic and lytic lesions with new hyper metabolic focus in the upper cervical spine [Figure 2]. This prompted MRI imaging of the cervical and thoracic spine which showed focal marrow replacing lesions in the C3 as well as subtle enhancement in the T9 and T11 vertebral bodies suggestive of osseous metastasis [Figure 3]. Repeat PET-CT also confirmed new metastatic disease [Figure 2]. Correspondingly, the patient developed abdominal pain and shoulder pain with loss of weight and lack of appetite

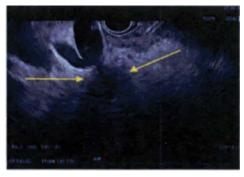

Figure 1. Endoscopic ultrasound shows a shadowing hypoechoic mass (11x14mm) at the pancreatic head with associated upstream dilatation of the bile ducts.

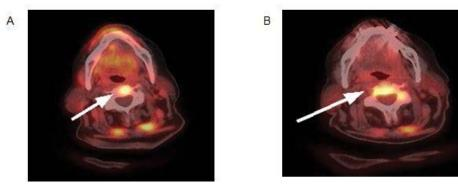

Figure 2. A) PET scan 13 months after resection of the primary pancreatic tumor shows a mixed sclerotic and lytic lesion with increased metabolic activity at the C3 vertebral body (arrow). (B) A follow-up study 4 months later shows increased size of the FDG avid lesion (arrow) with new extension into the left-sided facet, consistent with metastasis.

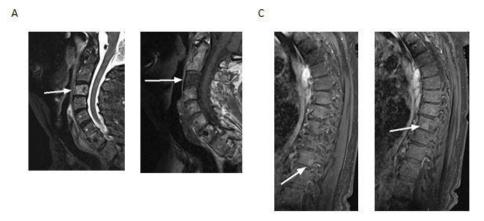

Figure 3. (A LEFT TO RIGHT) Sagittal STIR and T1 sequences of the cervical spine show diffuse marrow replacement of the C3 vertebral body (arrow), (C LEFT TO RIGHT) Sagittal post contrast sequences of the thoracic spine show subtle hyperenhancement of focal lesions in the T9 and T11 vertebral bodies suggesting additional sites of metastasis (arrows).

and was taking oxycodone as needed but the pain became persistent. Patient and family did not want chemotherapy and given her mild dementia, would not make a good candidate. Patient was referred to radiation oncology for palliative radiation to the bone, and hospice and palliative care referral for optimization of pain medications and quality of life.

DISCUSSION

In a retrospective analysis of pancreatic cancer with skeletal metastases, out of 323 patients, 7 patients (2.2%) were identified with bony metastatic disease [8]. Out of these 7, none had exclusive bone metastatic disease and 6 presented with concurrent liver metastatic disease and one with peritoneal metastatic disease. For the bone

metastases, most were treated with bisphosphonates. Systemic chemotherapy was also usually administered as is the standard for metastatic pancreatic cancer [8]. Palliative radiation is another option in patients presenting with pain from bony metastases to ameliorate symptoms. In a retrospective cohort study describing use of palliative radiation therapy to metastatic pancreatic cancer, 33 patients with bone metastasis were treated with radiation with most receiving 3000 cGy in 10 fractions with a median treatment duration of 15 days [9].

Only three cases of bone metastases without visceral organ involvement is reported in the literature [Table 1]. Interestingly, two of the cases eventually developed biopsy proven cutaneous metastatic disease [6, 10, 11]. One case presented 7 years following Whipple's surgical resection

Table 1. Review of pancreatic cancer cases with bone metastatic disease as first metastatic.

Author	Initial bone location and progression	Stage at diagnosis	Osteoblastic or osteolytic
Saif MW ¹⁰ Saif MW ¹¹	Right clavicle-> left ischium, acetabulum, and femur-> bone progression-> skin metastatic disease	Stage IIB	Osteoblastic
Argentiero A ¹²	T11, L3 vertebrae, right iliac wing-> bone progression and liver metastatic disease	Stage IV	Osteoblastic/osteolytic
Pneumaticos SG ⁷	L3 vertebrae	Stage IV	Osteoblastic
Ray A ⁶	Right sacrum-> right ilium, right rib lesion, 1cm scalp skin metastasis	Stage III	Not elucidated

[6]. Two cases presented with back pain as the initial presenting symptom [7, 12]. The mechanism for pancreatic bony metastatic disease is unclear. Two possible theories include direct posterior extension of the primary tumor to the lumbar vertebrae or in our case, hematogenous spread to the Batson's vertebral vein plexus which bypasses the liver and the lungs [7, 10].

Unique aspects about our case include having the earliest stage of disease (stage 1B) prior to development of bony metastatic disease. However, early stage pancreatic cancer still has a high recurrence rate and development of metastatic disease even with potentially curative surgery, and overall 3 year survival for resected stage 1-2 pancreatic cancer is around 20-30% compared to 2-19% for stage 3-4 disease [13]. Unlike the above cases, we did not obtain a bone biopsy to confirm metastatic disease, however the positive PET-CT and MRI of the spine is highly suggestive for bone metastases and a bone biopsy in our case would not change clinical management.

Conclusion

Bone metastasis without visceral organ involvement is a rare manifestation of pancreatic cancer and back pain may be the first sign of presentation for pancreatic cancer. Pancreatic cancer with bone metastasis can occur with any stage of disease and recurrence is associated with poor morbidity and mortality as with other metastatic disease in pancreatic cancer.

Conflicts of Interest

The authors declare no conflicts of interest in association with the present study.

REFERENCES

- 1. NIH. Cancer of the pancreas-Cancer Stat Facts. 2021.
- 2. American cancer society. Key statistics for pancreatic cancer. 2021.
- 3. Von Hoff DD, Ervin T, Arena FP, Chiorean EG, Infante J, Moore M, et al. Increased survival in pancreatic cancer with nab-paclitaxel plus gemcitabine. NEJM. 2013; 369:1691-1703.
- 4. Conroy T, Desseigne F, Ychou M, Bouché O, Guimbaud R, Bécouarn Y, et al. FOLFIRINOX versus gemcitabine for metastatic pancreatic cancer. N Engl J Med. 2011; 364:1817-1825. [PMID: 21561347].
- 5. Neoptolemos JP, Palmer DH, Ghaneh P, Psarelli EE, Valle JW, Halloran CM, et al. Comparison of adjuvant gemcitabine and capecitabine with gemcitabine monotherapy in patients with resected pancreatic cancer (ESPAC-4): A multicentre, open-label, randomised, phase 3 trial. Lancet. 2017; 389:1011-1024.
- 6. Ray A. Bone metastasis as the only site of disease in a patient 7 years post treatment for a locally advanced pancreatic adenocarcinoma. JOP. 2018; 7.
- 7. Pneumaticos SG, Savidou C, Korres DS, Chatziioannou SN. Pancreatic cancer's initial presentation: Back pain due to osteoblastic bone metastasis. Eur J Cancer Care (Engl). 2010; 19:137-40. [PMID: 19708936].
- 8. Borad MJ, Saadati H, Lakshmipathy A, Hopper P, Jameson G, Von DD, et al. Skeletal Metastases in Pancreatic Cancer: A retrospective study and review of the literature. Yale J Biol Med. 2009; 82:1-6. [PMID: 19325940].
- 9. Habermehl D, Brecht IC, Debus J, Combs SE. Palliative radiation therapy in patients with metastasized pancreatic cancer-description of a rare patient group. Eur J Med Res 2014; 19:24. [PMID: 24887532].
- 10. Saif MW, Galanina N, Ravage-Mass L, Kaley K, Cornfeld D, Lamb L, et al. Bone metastasis as the only metastatic site in a patient with pancreatic cancer following distal pancreatectomy. Case Rep Med. 2010; 2010:634975. [PMID: 20862374].
- 11. Saif MW, Brennan M, Penney R, Hotchkiss S, Kaley K. Cutaneous metastasis in a patient with pancreatic cancer. JOP. 2011; 3.
- 12. Argentiero A, Calabrese A, Solimando AG, Notaristefano A, Panarelli MMG, Brunetti O. Bone metastasis as primary presentation of pancreatic ductal adenocarcinoma: A case report and literature review. Clin Case Rep. 2019; 7:1972-6. [PMID: 31624620].
- 13. Huang L, Jansen L, Balavarca Y, Babaei M, Geest L, Lemmens V, et al. Stratified survival of resected and overall pancreatic cancer patients in Europe and the USA in the early twenty-first century: A large, international population-based study. BMC Med. 2018; 16:125. [PMID: 30126408].