

DOI: 10.21767/2471-8157.100039

Severe Pulmonary Hypertension Secondary to Chronic Venous Thrombo-Embolic

Gabriele Cioni*

Department of Internal Medicine, Careggi Hospital, University of Florence, Italy

***Corresponding author:** Gabriele Cioni, Department of Internal Medicine, Careggi Hospital, University of Florence, via Sarzanese 4879, 55100, Maggiano, Lucca (LU), Italy, Tel: + 3398639927; Fax: +15135582884; E-mail: gabriele.cioni@unifi.it

Rec date: Dec 14, 2016; **Acc date:** Dec 18, 2016; **Pub date:** Dec 20, 2016

Citation: Cioni G. The Reduction in Total Mortality with Drug-Eluting Stents: Does Emperor has New Clothes? Interv Cardiol J 2016, 2:3.

Case Blog

Marked increase in the cardiac area with accentuation of the first arc of the left mediastinum. Severe pulmonary hypertension secondary to chronic venous thrombo-embolism. The patient was hospitalized for worsening of dyspnea after minor efforts. On admission, he was taking oral anticoagulation therapy and treatment with bosentan.

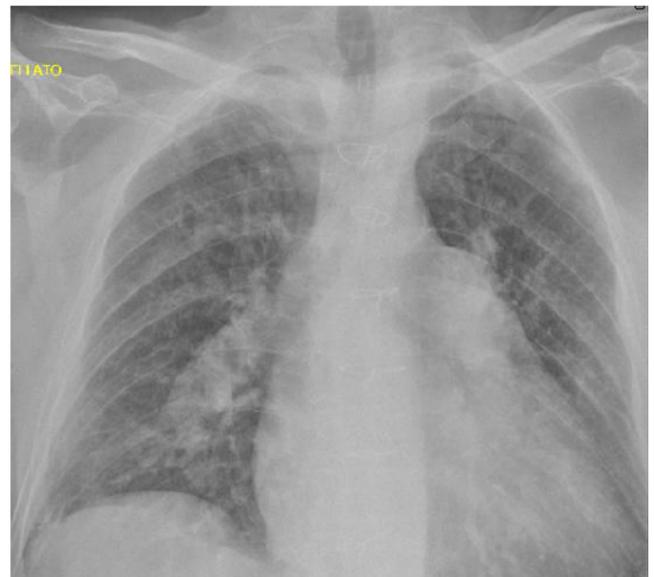

Figure 1 Severe Pulmonary Hypertension Secondary to Chronic Venous Thrombo-Embolic.