## **MULTIMEDIA ARTICLE - Clinical Imaging**

## **Movement of the Pancreas Associated with Change of Posture**

Deepak Kumar Bhasin, Surinder Singh Rana, Birinder Nagi, Saroj Kant Sinha, Kartar Singh

Department of Gastroenterology, Post Graduate Institute of Medical Education and Research (PGIMER), Sector 12. Chandigarh, India

Because of its deep retroperitoneal location, the pancreas and swellings arising from it have been considered to be immobile during respiration as well as during change of posture [1, 2]. However, we, as well as other authors worldwide, have demonstrated that the traditional belief of the immobility of the pancreas during respiration is not true and, indeed, the pancreas moves during respiration [3, 4, 5, 6]. The phenomenon of the movement of the pancreas when changing posture has also been reported earlier [7]. We were intrigued with the marked mobility of the pancreas which was encountered during change of posture in a 25-year-old female patient with idiopathic chronic calcific pancreatitis.

This 25-year-old female presented to us with acute abdominal pain of 24-hour duration. As a part of the diagnostic evaluation, abdominal

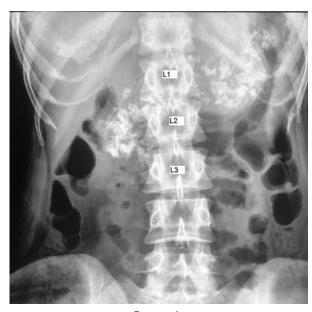

Image 1.

skiagrams were performed both in the erect and the supine position which showed dense pancreatic calcification. This pancreatic calcification demonstrated marked movement during change of posture from the supine to the erect position. Once the patient recovered from an acute episode of abdominal pain, the skiagrams of the abdomen were repeated in both erect and supine positions, with the patient holding her breath in mid-expiration, to confirm the movement of the pancreas during change of posture. The skiagrams were performed after repeated rehearsals of breath holding in the same phase of respiration (midexpiration) to negate the effect of respiration on the movement of the pancreas. The abdominal skiagram in the supine position showed dense calcification throughout the pancreas (Image 1). The abdominal skiagram in the erect position (Image 2) showed a

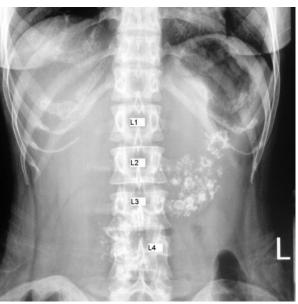

Image 2.

marked downward as well as a medial movement of the pancreas during change of posture from the supine to the erect position.

This phenomenon of movement of the pancreas during respiration as well as during change of posture dispels the traditional belief that the pancreas, being a retroperitoneal organ, is fixed and does not move either during respiration or during change of posture. This may have important implications for imaging, and guided diagnostic and therapeutic minimally invasive interventions such as focusing on pancreatic duct stones during treatment extracorporeal shockwave lithotripsy (ESWL) as well as accurate placement of the needle during percutaneous fine needle aspiration biopsy and other minimally invasive interventions.

Received February 24<sup>th</sup>, 2007 - Accepted March 29<sup>th</sup>, 2007

**Keywords** Cholangiopancreatography, Endoscopic Retrograde; Lithotripsy; Pancreatic Pseudocyst; Pancreatitis; Tomography, X-Ray Computed

**Conflict of interest** The authors have no potential conflicts of interest

**Correspondence** Deepak Kumar Bhasin 1041, Sector 24-B, Chandigarh 160 023, India

Phone: +91-172.272.5056; +91-172.271.5870

Fax: +91-172.274.4401

E-mail: deepakkbhasin@gmail.com; dkbhasind@hotmail.com

Document URL: http://www.joplink.net/prev/200707/03.html

## References

- 1. Williams PL, Warwick R, Dyson M, Bannister LH, eds. Gray's Anatomy. 37th edition. Edinburgh, UK: Longman Group, 1989; 1380-4.
- 2. Swain P. The gastrointestinal tract and abdomen. In: Swash M, ed. Hutchison's Clinical Method's. 20th edition, London: WB Saunders, 1995:75-116.
- 3. Bhasin DK, Rana SS, Jahagirdar S, Nagi B. Does the pancreas move with respiration? J Gastroenterol Hepatol 2006; 21:1424-7. [PMID 16911687]
- 4. Suramo I, Paivansalo M, Myllyla V. Cranio-caudal movements of the liver, pancreas and kidneys in respiration. Acta Radiol Diagn (Stockh) 1984; 25:129-31. [PMID 6731017]
- 5. Bryan PJ, Custar S, Haaga JR, Balsara V. Respiratory movement of the pancreas: an ultrasonic study. J Ultrasound Med 1984; 3:317-20. [PMID 6748150]
- 6. Bhasin DK, Rana SS, Chandail VS. The pancreas and respiration: oblivious to the obvious! JOP. J Pancreas (Online) 2006; 7:578-83. [PMID 17095836]
- 7. Morgan RA, Dubbins PA. Pancreatic and renal mobility. Clin Radiol 1992; 45:88-91. [PMID 1737435]