# Metastatic Lymph Node Impostor in Pancreatic Cystadenocarcinoma

Charles KF Vu<sup>1</sup>, Fuju Chang<sup>2</sup>, Laura Doig<sup>1</sup>, John Meenan<sup>1</sup>

<sup>1</sup>Department of Gastroenterology, and <sup>2</sup>Department of Histopathology, Guy's and St Thomas' Hospitals. London, United Kingdom

### **ABSTRACT**

**Context** Lymph node involvement in pancreatic cancer is a predictor of poor patient long-term survival. The detection of multiple metastatic peri-pancreatic nodes by EUS-FNA may dissuade the surgeon from undertaking a curative pancreatic resection.

Case report We report an interesting case of a man with chronic lymphocytic leukemia, who presented with the diagnostic problem of a pancreatic solid-cystic lesion and multiple malignant-looking peri-pancreatic adenopathy on EUS. EUS-FNA yielded chronic lymphocytic leukaemia involvement in the peri-pancreatic lymph nodes and a markedly elevated CEA in the cystic fluid. The absence of adenocarcinoma involvement of the lymph nodes prompted surgery on the pancreatic lesion with a curative intent. Pancreatic mucinous cystadenocarcinoma was diagnosed and a sub-total pancreatectomy was performed with clear resection margins. All 30 resected peri-pancreatic lymph nodes lymphocytic leukemia showed chronic involvement only.

Conclusions This case illustrates that abnormal lymphadenopathy adjacent to a primary pancreatic lesion may not necessarily be due to the latter. Systemic lymphoproliferative disease, as in this case, can masquerade as metastatic adenocarcinoma lymph nodes on EUS. EUS-FNA is useful in diagnosing lympho-proliferative disease.

## INTRODUCTION

Lymph node metastases occur commonly in patients with pancreatic cancer, even in cases with small lesions [1]. The presence of such nodes may sway management away from surgery. Lymphadenopathy (with the criteria of circularity, homogeneity, relative hypoechointensity, size greater than 1 cm, and proximity to the primary lesion) on EUS associated with cystic lesions of the pancreas, in particular may not be a significant predictor of malignancy [2]. The situation is further complicated in the presence of co-pathology. We describe a case of mucinous pancreatic cystadenocarcinoma and peri-pancreatic lymphadenopathy with interesting findings.

### **CASE REPORT**

A 74-year-old man with a history of chronic lymphocytic leukemia and previous squamous cell carcinoma of the tongue, was admitted with the sudden onset of right-sided, lower abdominal pain. The abdominal examination revealed moderate tenderness in the right lower quadrant with no evidence of peritonism. The rectal examination revealed hard feces. The full blood examination which was consistent with chronic lymphocytic leukemia, showed the following results: hemoglobin 12.1 g/dL (reference range: 12.0-16.0 g/dL), white cell 26 x10<sup>9</sup>/L (reference range 4.0-11.0 x10<sup>9</sup>/L), lymphocytes 18 x10<sup>9</sup>/L (reference range: 1.2-3.3 x10<sup>9</sup>/L),

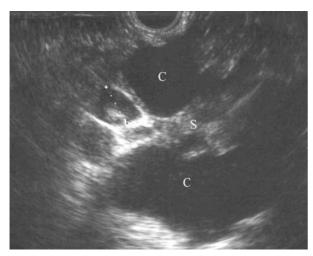

**Figure 1.** Linear EUS showing the pancreatic cystic (C) lesion with a solid (S) component and a 10 mm adjacent lymph node (dotted line) with a hyperechoic center.

platelet 146 x10<sup>9</sup>/L (reference range: 150-400 x10<sup>9</sup>/L), blood film-mature lymphocytosis. Serum amylase was normal. A CT scan of the abdomen showed fecal loading throughout the colon but no other abnormality in the ileocecal region. An incidental 4 cm mass in the tail of the pancreas was noted with no peripancreatic lymphadenopathy. He was treated empirically for constipation with phosphate enema, with resolution of symptoms. A colonoscopy was normal.

Prior to presentation, he was on regular follow-up after resection of a squamous cell carcinoma of the tongue eight years ago. There had been no history of recurrence. Chronic lymphocytic leukemia was diagnosed six years before and he had finished a course treatment with chlorambucil prednisolone four months preceding admission. He had enjoyed relatively good health and had not lost any weight prior to this presentation.

The patient underwent a linear EUS for further evaluation of the pancreatic mass. A 4 cm cyst with a solid component and adjacent lymph nodes were noted in the tail of the pancreas (Figures 1 and 2). There was no discernible cyst wall and no vascular invasion. Of six peri-cystic lymph nodes seen (sizes ranging from 9 to 11 mm), all were rounded, had sharp borders and were generally hypoechoic apart from two with

distinct hyperechoic linear centres. Two lymph nodes with hypoechoic centers were aspirated using a 22-gauge needle (EchoTip Ultrasound Needle, Wilson-Cook Medical Winston-Salem, NC, USA) cytological analysis under EUS guidance. Two needle passes were made into the center of each of the two lymph nodes with 10 mL of syringe suction. EUS-FNA of the cyst was also performed with a separate 19-gauge needle (EchoTip Ultrasound Needle, Wilson-Cook Medical Inc., Winston-Salem, NC, USA) under antibiotic prophylaxis. A single pass was initially made into the center of the cyst for fluid aspiration and later, the solid component of the cyst was targeted. Eleven mL of mildly viscous clear fluid was aspirated and sent for CEA and amylase level quantification. Cytological smears and washings in formalin (for cell block and cytospin analysis) were prepared. The cyst showed amorphous proteinaceous material consistent with mucin and a few slightly atypical epithelial cells, but the latter were deemed non-diagnostic. The lymph node FNA showed closely packed lymphocytes which looked normal morphologically under microscopy, but the immunochemistry stained strongly for B-cells (CD79a and CD20) as well as CD5 and CD23 (Figure 3), consistent with chronic lymphocytic leukemia. There was no definite cytopathological evidence of adenocarcinoma in either the cyst or lymph node on FNA.

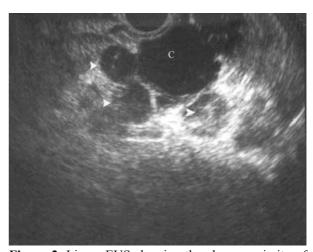

**Figure 2.** Linear EUS showing the close proximity of the lymph nodes (arrowheads) to the cyst (C).

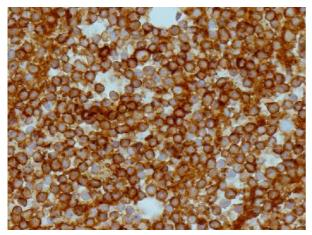

**Figure 3.** Section of the cell-block from a lymph node FNA showing a monotonous population of positive CD23 staining lymphocytes (Immunostain, magnification x40).

The biochemical analysis of the cyst fluid was as follows: CEA 4,147  $\mu$ g/L, amylase 10,278 U/L. The high CEA, suspicious EUS morphology, the presence of mucin on FNA, and FNA-negative nodes prompted surgical exploration.

A sub-total pancreatectomy with removal of the pancreatic tail lesion and the adjacent lymph nodes was performed. Histological analysis revealed a 4 cm mucinous cystadenocarcinoma (Figure 4) with clear margins of resection. All 30 resected lymph nodes (18 superior pancreatic, 6 inferior pancreatic, 5 perihilar and 1 omental) showed abnormal architecture with replacement by a monotonous population of small lymphoid cells, consistent with chronic lymphocytic leukemia. Immunochemical staining of the resected nodes was similar to that of the FNA nodes. The final pathological diagnosis was R0 resection of a T2 N0 M0 (TNM classification, UICC) mucinous [3] cystadenocarcinoma of the pancreas with coexisting chronic lymphocytic leukemia lymph

The patient recovered uneventfully from the operation and was referred back to the hematological unit for follow-up of the chronic lymphocytic leukemia.

#### DISCUSSION

Although the possibility of squamous cell carcinoma metastasis (in view of the patient's past history) was entertained, this was thought unlikely because of the cystic nature of the pancreatic mass and its location in the tail of the pancreas. Metastasis to the pancreas is generally uncommon, with renal cell carcinoma amongst the commonest primaries [4, 5].

Chronic lymphocytic leukemia is a systemic disease that may affect any lymphatic organ in the body. The index patient did not have any palpable cutaneous lymphadenopathy. Chronic lymphocytic leukemia had selectively involved the bone marrow and retroperitoneal nodes, with the latter masquerading as metastatic pancreatic cancer nodes.

The usefulness of FNA in the diagnosis of lymphoproliferative disease is well recognized [6, 7]. Recent developments in flow cytometry and immunocytochemistry may have increased the diagnostic yield of FNA after initial doubts regarding the ability of FNA in subclassifying certain types of lymphoproliferative disease [8]. The success rate of percutaneous FNA cytology ranges

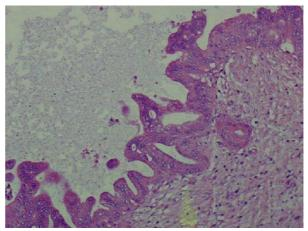

**Figure 4.** Pancreatic mucinous cystadenocarcinoma with atypical glandular epithelium and mucin in the cystic lumen (hematoxylin and eosin stain, magnification X10).

from 80-90% in the diagnosis of non-Hodgkin's lymphoma and from 67.5-86% in its subtyping [6].

EUS-FNA is a safe and an effective way of cytological specimen obtaining from otherwise difficult-to-access peri-intestinal lymph nodes [9, 10]. It is usually done as part of the staging process, a classic example being esophageal cancer and celiac nodes. Studies have also shown EUS-FNA to be superior to EUS alone in diagnosing malignant lymph nodes [11, 12]. The use of EUS-FNA in diagnosing metastatic lymph nodes from lymphoproliferative disease is not as extensive as for adenocarcinoma. In a of 38 patients with suspected study gastrointestinal lymphoma and enlarged nodes, overall sensitivity, lymph the specificity and accuracy of EUS-FNA cytology with cytometry/immunocytochemistry were 74%, 93%, and 81%, respectively [13]. The same study also concluded that the yield of EUS-FNA was bv selective improved the cytometry/immunocytochemistry compared to those done without.

Vascular invasion is the commonest factor used in determining the resectability of pancreatic malignancy. Lymph node involvement in pancreatic cancer is a predictor of poor patient long-term survival [14, 15, 16]. Controversy persists in the Western medical literature as to whether radical lymphadenectomy improves patient survival. The detection of multiple metastatic peri-pancreatic nodes by EUS-FNA may dissuade the surgeon from undertaking a curative pancreatic resection.

### **CONCLUSION**

This case illustrates that lymphadenopathy, despite being "malignant"-looking and in close proximity, may not necessarily be due to metastatic spread from the primary lesion. Concomitant lymphoproliferative disease may masquerade as metastatic lymphadenopathy.

Received January 5<sup>th</sup>, 2005 - Accepted January 21<sup>st</sup>, 2005

**Keywords** Biopsy, Fine-Needle; Cystadenocarcinoma; Cystadenocarcinoma, Mucinous; Endosonography; Leukemia, Lymphatic Diseases; Lymphocytic, Chronic; Pancreas

## Correspondence

John Meenan
Department of Gastroenterology
First Floor College House
St Thomas' Hospital
Lambeth Palace Road
London SE1 7EH
United Kingdom

Phone: +44-207.188.2499 Fax: +44-207.188.2484

E mail: john.meenan@gstt.sthames.nhs.uk

#### References

- 1. Tsuchiya R, Oribe T, Noda T. Size of the tumour and other factors influencing prognosis of carcinoma of the head of the pancreas. Am J Gastroenterol 1985; 80:459-62. [PMID 4003374]
- 2. Ahmad NA, Kochman ML, Lewis JD, Ginsberg GG. Can EUS alone differentiate between malignant and benign cystic lesions of the pancreas? Am J Gastroenterol 2001; 96:3295-300. [PMID 11774939]
- 3. Sobin LH, Wittekind CH. TNM Classification of Malignant Tumours. 6th Edition. New York, NY, USA: Wiley, 2002.
- 4. Faure JP, Tuech JJ, Richer JP, Pessaux P, Arnaud JP, Carretier M. Pancreatic metastasis of renal cell carcinoma: presentation, treatment and survival. J Urol 2001; 165:20-2. [PMID 11125354]
- 5. Adsay NV, Andea A, Basturk O, Kilinc N, Nassar H, Cheng JD. Secondary tumors of the pancreas: an analysis of a surgical and autopsy database and review of the literature. Virchows Arch 2004; 444:527-35. [PMID 15057558]
- 6. Das DK. Value and limitations of fine-needle aspiration cytology in diagnosis and classification of lymphomas: a review. Diagn Cytopathol 1999; 21:240-9. [PMID 10495316]
- 7. Stewart CJR, Duncan JA, Farquharson M, Richmond J. Fine needle aspiration cytology diagnosis of malignant lymphoma and reactive lymphoid hyperplasia. J Clin Pathol 1998; 51:197-203. [PMID 9659259]

- 8. Katz RL. Cytologic diagnosis of leukemia and lymphoma. Values and limitations. Clin Lab Med 1991; 11:469-99. [PMID 1873967]
- 9. Wiersema MJ, Vilmann P, Giovannini M, Chang KJ, Wiersema LM. Endosonography-guided fine-needle aspiration biopsy: diagnostic accuracy and complication assessment. Gastroenterology 1997; 112:1087-95. [PMID 9097990]
- 10. Williams DB, Sahai AV, Aabakken L, Penman ID, van Velse A, Webb J, et al. Endoscopic ultrasound guided fine needle aspiration biopsy: a large single centre experience. Gut 1999; 44:720-6. [PMID 10205212]
- 11. Bhutani MS, Hawes RH, Hoffman BJ. A comparison of the accuracy of echo features during endoscopic ultrasound (EUS) and EUS-guided fine-needle aspiration for diagnosis of malignant lymph node invasion. Gastrointest Endosc 1997; 45:474-9. [PMID 9199903]
- 12. Vazquez-Sequeiros E, Norton ID, Clain JE, Wang KK, Affi A, Allen M, et al. Impact of EUS-guided fine-needle aspiration on lymph node staging in

- patients with esophageal carcinoma. Gastrointest Endosc 2001; 53:751-7. [PMID 11375583]
- 13. Ribeiro A, Vazquez-Sequeiros E, Wiersema LM, Wang KK, Clain JE, Wiersema MJ. EUS-guided fine-needle aspiration combined with flow cytometry and immunocytochemistry in the diagnosis of lymphoma. Gastrointest Endosc 2001; 53:485-91. [PMID 11275890]
- 14. Benassai G, Mastrorilli M, Quarto G, Cappiello A, Giani U, Forestieri P, Mazzeo F. Factors influencing survival after resection for ductal adenocarcinoma of the head of the pancreas. J Surg Oncol 2000; 73:212-8. [PMID 10797334]
- 15. Ahmad NA, Lewis JD, Ginsberg GG, Haller DG, Morris JB, Williams NN, et al. Long term survival after pancreatic resection for pancreatic adenocarcinoma. Am J Gastroenterol 2001; 96:2609-15. [PMID 11569683]
- 16. Kedra B, Popiela T, Sierzega M, Precht A. Prognostic factors of long-term survival after resective procedures for pancreatic cancer. Hepatogastroenterology 2001; 48:1762-6. [PMID 11813619]