Echo-Enhanced Ultrasonography:Is It the Future Gold Standard of Imaging in Acute Pancreatitis?

Emilio Brocchi, Fabio Piscaglia, Miriam Bonora, Natascia Celli, Annamaria Venturi, Lorenzo Fantini, Paola Tomassetti, Roberto Corinaldesi, Raffaele Pezzilli

Department of Internal Medicine and Gastroenterology, Sant'Orsola-Malpighi Hospital, Alma Mater Studiorum, University of Bologna. Bologna, Italy

Summary

We report the imaging of a patient in whom the diagnosis of acute pancreatitis and the assessment of disease severity was carried out ultrasonography. echo-enhanced Contrast-enhanced computed tomography confirmed the echo-enhanced ultrasonography picture. Echo-enhanced ultrasonography may become the imaging technique of choice in assessing the severity of acute pancreatitis since it is easy to perform, safe and lends itself to emergency situations. Most importantly, this technique should be also useful for following-up patients and it may be also an alternative to MRI in those patients in contrast-enhanced computed tomography cannot be carried out.

Introduction

At present, contrast-enhanced computed tomography (CECT) is the technique of choice to confirm the diagnosis of acute pancreatitis; furthermore the computed tomography severity index [1] is at present largely applied to classify the severity of the illness. Echo-enhanced ultrasonography (EEUS) has recently been proposed as a reliable method for staging the severity of acute pancreatitis [2]. We report the imaging of a patient with acute pancreatitis in whom

the severity assessment was made by EEUS and confirmed by CECT.

Case Report

An 81-year-old female, was admitted to the our Emergency Room because of persistent epigastric pain of 6-hour duration radiating to the back.

Two months previously, during a check-up examination, a diagnosis of gallstones had been made using ultrasonography. She had been treated with ACE-inhibitors for arterial hypertension and with proton pump inhibitors for non-erosive gastroesophageal reflux disease. She had never smoked, and did not drink coffee or alcohol.

admission. abdominal examination On showed a tenderness of the epigastrium; neurological cardiopulmonary and examinations Her blood were normal. pressure was 130/80 mmHg and the electrocardiogram showed no alterations. The results of a routine blood analysis are reported in Table 1. In particular, increased activity of serum pancreatic enzymes were found. A chest X-ray did not reveal any alterations and plain abdominal X-ray showed an ileus. A microlithiasis of the gallbladder and an enlarged pancreatic gland were found at ultrasonography. The diagnosis of acute pancreatitis was made and the patient was treated medically.

Table 1. Biochemical findings of the patient on admission.

	Value	Reference range
Leucocytes	13.590 x10 ³ /μL	$4.8-8.5 \times 10^3/\mu L$
Hemoglobin	14.0 g/dL	13.0-16.0 g/dL
Hematocrit	40.8%	40-54%
Total bilirubin	2.9 mg/dL	0-1.2 mg/dL
Amylase	2,464 U/L	0-220 U/L
Lipase	9,204 U/L	0-270 U/L
Glucose	1.01 g/L	0.60-1.10 g/L
Albumin	3.5 g/dL	Greater than 3.2 g/dL
PaO_2	95 mmHg	Greater than 90 mmHg
Calcium	8.5 mg/dL	8.0-11.5 mg/dL
Alkaline phosphatase	265 U/L	98-280 U/L
Gamma-glutamyl transpeptidase (GGT)	34 U/L	0-50 U/L
Creatinine	0.8 mg/dL	0.50-1.2 mg/dL
AST	36 U/L	0-37 U/L
ALT	71 U/L	0-40 U/L
CA 19-9	6 mL^{-1}	$0-37 \text{ mL}^{-1}$
C-reactive protein (after 48 hours)	16.4 mg/dL	0- $0.8 mg/dL$

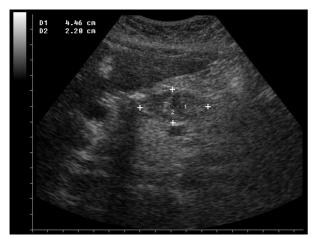

Image 1

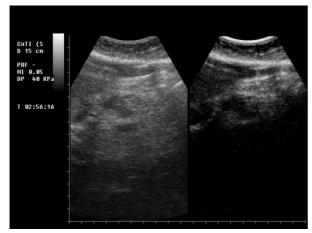

Videoclip of Movie 1

Two days later, due to the persistence of pain and an increased plasma concentration of C-reactive protein (16.4 mg/dL, reference range: 0-0.8 mg/dL), but without any physical signs of deterioration, an EEUS was carried out.

(Image 1 and Videoclip of Movie 1). Twelve hours later, we also performed a CECT (Image 2).

The pain progressively disappeared over a three day period, and the patient was discharged from the hospital 15 days later. Another EEUS examination was carried out and the patient was cholecystectomized. At present, the patient is still alive; she is in good health, and she has had no relapses of acute pancreatitis.

Imaging Comments

The EEUS showed a hypoechogenic mass of the pancreas of about 45 mm, compatible with necrosis of the pancreatic parenchyma (Image

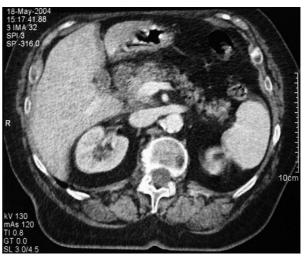

Image 2

1 and Videoclip of Movie 1), the Wirsung duct with a diameter of 2.5 mm, an inflammatory lymph node at the hepatic hilus, and complete obstruction of the splenic vein. The CECT (Image 2) performed after 12 hours confirmed the findings seen at EEUS showing an enlarged head of the pancreas with edema of the peripancreatic fat and necrosis of the pancreatic parenchyma.

Conclusions

EEUS may become the imaging technique of choice in assessing the severity of acute pancreatitis since it is easy to perform, safe and lends itself to emergency situations. Most importantly, this technique should be also useful for following-up patients and it may be also an alternative to MRI in those patients in whom CECT cannot be carried out.

Received August 5th, 2005 – Accepted August 24th, 2005

Keywords Image Enhancement; Pancreatitis, Acute Necrotizing; Tomography, Spiral Computer; Ultrasonography **Abbreviations** CECT: contrast-enhanced computed tomography; EEUS: echo-enhanced ultrasonography

Correspondence

Raffaele Pezzilli Department of Internal Medicine Sant'Orsola-Malpighi Hospital Via Massarenti, 9 40138 Bologna Italy

Phone: +39-051.636.4148 Fax: +39-051.549.653 E-mail: pezzilli@aosp.bo.it

References

- 1. Balthazar EJ, Robinson DL, Megibow AJ, Ranson JH. Acute pancreatitis: value of CT in establishing prognosis. Radiology 1990; 174:331-6. [PMID 2296641
- 2. Rickes S, Uhle C, Kahl S, Kolfenbach S, Moenkemueller K, Effenberger O, Malfertheiner P. Echo-enhanced ultrasound: a new valid initial imaging approach for severe acute pancreatitis. Gut 2005; July 20. [PMID 16033880