iMedPub Journals www.imedpub.com

DOI: 10.21767/2472-1158.100059

Journal of Clinical Epigenetics ISSN 2472-1158 **2017** Vol.3 No.S2:25

Carcinoma of Ampulla of Vater: Carcinogenesis and Immunophenotypic Evaluation

Abstract

The ampulla of Vater represents the epithelial junction of the main pancreatic duct and the distal bile duct, surrounded by the pancreatic head and duodenum parenchyma. Ampullary carcinoma can arise either from the intestinal epithelium or the epithelium covering the pancreatobiliary ducts. Many tumors develop from pre-existing adenomas, others evolve from precursor intraepithelial neoplasia supporting that two histological subtypes have different carcinogenesis. Thus, the question arises of classifying ampullary adenocarcinomas as the immunophenotypic pattern allowing a better understanding of the clinical implications of this neoplasm.

Keywords: Ampulla of Vater; Adenocarcinoma; Immunohistochemistry; Carcinogenesis; Immunophenotypic

Received: July 22, 2017; Accepted: July 29, 2017; Published: August 03, 2017

Introduction

Ampullary carcinomas are rare neoplasms that originate within the ampullary complex, distally the confluence of the common bile duct and pancreatic duct. The incidence of ampullary adenocarcinomas is 4 to 6 cases per one million inhabitants per year, with a higher incidence in men (0.7/100,000) than in women (0.45/100,000) [1-3]. It accounts for less than 1% of all gastrointestinal tract tumors [4], and about 6% to 30% of periampular neoplasms [5]. Although better prognosis than other periampullary cancer, it is often difficult to distinguish the primary origin of the tumor in this region before the surgery, leaving the final diagnosis, most often through the pathology of the surgical specimen. It is a transition region between the ductal epithelium of the biliary tract and intestinal epithelium, the main histological subtypes being pancreatobiliary and intestinal. This classification has an important impact on the prognosis of patients and associated with lymph node involvement, histological grade and resectability influence the overall survival of the same [2,6-9].

Carcinogenesis: Genetic and Epigenetic Factors

The ampulla of Vater is a region of encounter of two types of epithelia (intestinal mucosa contiguous to the mucosa of the distal bile ducts), being stimulated by several digestive enzymes and chemical substances that constantly attack it, making it an

Victor Domingos Lisita Rosa¹*, Fernanda Maris Peria¹ and Mariângela Ottoboni Brunaldi²

- 1 Division of Clinical Oncology, Ribeirão Preto Medical School, University Hospital, University of São Paulo, Brazil
- 2 Division of Pathology, Ribeirão Preto Medical School, University Hospital, University of São Paulo, Brazil

*Corresponding author: Victor Domingos Lisita Rosa

victor_lisita@yahoo.com.br

Victor Domingos Lisita Rosa, Division of Clinical Oncology, Ribeirão Preto Medical School, University Hospital, University of São Paulo, Ribeirão Preto, Brazil.

Tel: (55 16)3602-1000

Citation: Rosa VDL, Peria FM, Brunaldi MO (2017) Carcinoma of Ampulla of Vater: Carcinogenesis and Immunophenotypic Evaluation. J Clin Epigenet. Vol.3 No.S2:25

area more susceptible for the development of neoplasm, that is, a transition epithelium constantly mechanically and chemically affected [10].

This is the most frequent site of adenomas and malignant tumors of the whole small intestine. In the same way, as in the colon, most ampullary carcinomas originate from preexisting adenomas with chromosomal instability, and develop through the process of carcinogenesis known as "adenoma-carcinoma" sequence [11].

This sequence is a model for the development of carcinoma from adenomatous lesions. This sequence is a carcinoma development model from adenomatous lesions. Several studies support this theory for ampullary adenocarcinomas such as, for example, the presence of residual adenoma up to 90% of adenocarcinomas ampullary [12], history of adenoma resection in 30% of patients with carcinoma of the ampulla of Vater [13] and the presence of carcinoma in situ in about 40% of the resected adenomas of this region [4]. Some cases of ampullary adenocarcinoma are related to polypoid syndromes such as Familial Adenomatous Polyposis (FAP), whose risk of developing neoplasia is 100 to 200 times greater than in the general population. The ampulla of Vater is the second region more likely to develop cancer in patients with FAP, behind colorectal region. Patients with ampullary adenocarcinoma associated with FAP usually present the disease earlier, on average in the fifth decade of life [14]. Early screening with endoscopy is an important factor for diagnosis of ampullary lesions in initial stages in patients with FAP.

More rarely, other genetic syndromes are also associated with ampullary adenocarcinoma, as Lynch syndrome (hereditary nonpolyposis colorectal cancer- HNPCC), Neurofibromatosis type I and Muir-Torre syndrome [12,15,16]. Histomolecular changes may occur not only at a specific point, but also over the entire exposed mucosa. Such changes, named "field cancerization" are also discussed in the pathogenesis of ampullary adenocarcinoma [17]. As example, the association of two or more primary tumors (synchronous and metachronous), the presence of neoplasia associated with squamous intraepithelial lesions and also the appearance of a second primary cancer after initial treatment. Therefore, the diagnosis of epithelial malignant lesions should address not only the isolated tumor, but the entire field where developed. A population-based study with database of Survellaince Epidemiology and End Results (SEER) reported data that support this theory for periampullary neoplasms. Ampulla of Vater, pancreas and bile ducts have the same embryonic origin (foregut) and this possibly relates to the coexistence of intraepithelial lesions and cancer in this region as well as association of two primary neoplasms [18]. Three studies showed the presence of pancreatic intraepithelial lesion (PanIN) in patients with ampullary carcinoma. The first study showed high-grade intraepithelial neoplasia in pancreatic ducts 22% of resected tumors [17]. Other found high-grade PanIN in seven of seventeen patients [19]. Lastly, others authors reported that the incidence of PanIN was similar between pancreatic adenocarcinomas and ampullary adenocarcinomas [20].

Although these studies have not been reported histological types it is possible to hypothesize that the pathogenesis of ampullary adenocarcinomas is different according to histology. It is inferred that intestinal-type ampullary adenocarcinomas evolve from the adenoma-carcinoma sequence as occurs in colorectal tumors, while pancreatic-type tumors are thought to evolve from precursor intraepithelial neoplasia as well as from pancreatic neoplasms.

Phenotypic Evaluation

Histologically, most tumors are adenocarcinomas and rarely present differentiation mucinous, papillary or adenoescamosa [1,21].

Ampular large tumors usually involve multiple structures, hindering their classification. Just as large tumors of the head of the pancreas, bile duct or duodenum may grow and involve the ampulla of Vater resembling a primary neoplasm ampullary [22].

The ampullary carcinoma can originate from the epithelium of the confluence of bile and pancreatic ducts, as well as the epithelium of the duodenal mucosa. Histopathologic evaluation may vary depending on the protocols adopted by the institutions and also depending on the individual experience of the pathologist (interobserver variability). The report assessed the pathologist about periampullary cancer is extremely important to confirm the diagnosis, determining prognosis, selection of potential patients for clinical trials of adjuvant treatment, as well as providing radiological and surgical correlation and collect data for records of population-based epidemiology and câncer [22].

Kimura et al described two histopathological patterns of ampulla of Vater adenocarcinomas: intestinal type and pancreaticobiliary type (Figure 1) [23]. The intestinal type is similar to the tubular adenocarcinoma of the colon or stomach, and probably has its origin in the duodenal mucosa. In contrast, pancreaticobiliary type appears to originate from the epithelium of the same name, given the frequent papillary arrangements found in this tissue type [23]. Albores-Saavedra et al. reviewed these criteria and classified the ampullary tumors according to histological findings [1].

Intestinal adenocarcinoma is the most prevalent among the usual types of ampullary neoplasia. Several studies have associated clinical and biological behavior of the ampullary carcinoma intestinal tumors [1,23-30]. Among the reasons are: the highest frequency of intestinal type in most studies **(Table 1)**, the process of carcinogenesis by chromosomal instability ("adenoma-carcinoma" sequence), as is observed in colorectal cancers. Furthermore, patients with FAP has a significant increase in the incidence of ampullary carcinoma in the general population, suggesting that the mechanism of carcinogenesis similar to intestinal tumors [31]. Other similarities between the neoplasms are: frequency K-ras mutation approximately 37% [32] and the consistent expression of cyclooxygenase-2 (COX-2) in 78% of cases [33].

The pancreatobiliary type is also associated with advanced disease than the intestinal type [23] and also a higher incidence of perineural invasion. Long-term survival after surgical treatment is reported as being significantly higher in patients with intestinal type than pancreatobiliary type [1,26-28].

It should be taken into account that the isolated histological analysis is subjective with considerable interobserver variability. Although morphologic definitions for typing ampullary are established, the presence of mixed forms often presents a challenge in the application of definitions. In addition, in cases of undifferentiated or poorly differentiated tumors, the distinction of the histological type may cause confusion [34]. Thus, to avoid bias in studies evaluating treatment and prognosis of ampullary carcinoma, a rigorous methodology should be established to control interobserver variability and to obtain reliable data, such as immunohistochemical evaluation.

Immunohistochemical analysis has potential utility in ampullary carcinoma classification as the different immunophenotypes. The ampullary tumors typically exhibit the same profile immunohistochemical markers of epithelial tissue which originated. Potentially useful markers to define intestinal versus pancreatobiliary differentiation are cytokeratin 7, cytokeratin 20, Mucin 1, Mucin 2 and CDX2.

Journal of Clinical Epigenetics ISSN 2472-1158

2017 Vol.3 No.S2:25

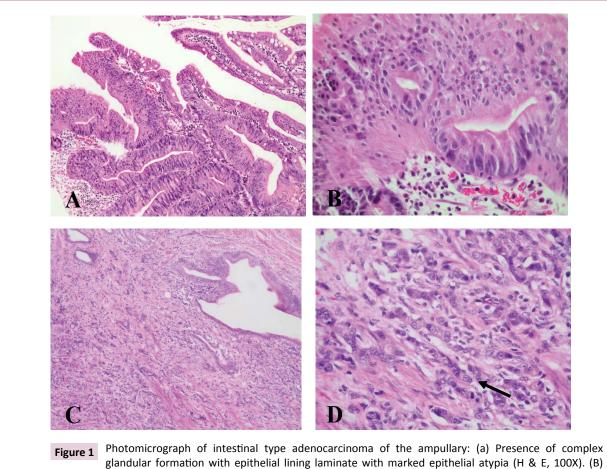

Figure 1 Photomicrograph of intestinal type adenocarcinoma of the ampullary: (a) Presence of complex glandular formation with epithelial lining laminate with marked epithelial atypia (H & E, 100X). (B) Detail of neoplastic glandular epithelium lining (arrow) (H&E, 400X magnification).Photomicrograph of a adenocarcinoma of the ampullary pancreatobiliary subtype. (C) Presence of neoplastic cells in cordonais arrangements, irregularly distributed in desmoplastic stroma (H & E, 100X). (D) Details cell (arrow) (H&E, 400X magnification).

Year	Ν	Intestinal (%)	Pancreatobiliary (%)	Outhers (%)
1994	51	25	75	-
2000	140	49	21	30
2004	55	27	44	29
2008	34	73.5	26.5	-
2008	118	46	45	9
2008	41	68.3	31.7	-
2009	170	47	24	21
2010	43	73	20	24
2014	313	22	55	23
2016	106	47.2	28.3	24.5

Table 1 Ampullary adenocarcinoma: distribution according histopathological type.

Indeed, markers of intestinal and pancreatobiliary lineage individually have no ability to discriminate histological types of ampullary carcinomas, therefore combination immunohistochemical panels have been proposed for these types. The main and most panels used are described by Chang et al. [35] and Ang et al. [34].

Five markers (CDX2, MUC1, MUC2, CK7, and CK20) were evaluated in the panel proposed by Chang et al. However, only two markers (CDX2 and MUC1) were used in the histological classification and prognostic evaluation using three independent patient cohorts. In this study, pancreaticobiliary phenotype (defined to MUC1 and CDX2) was associated with a worse clinical outcome [35].

Ang et al. proposed a panel of four immunohistochemical markers (MUC1, CK20, CDX2 and MUC2) for evaluation of ampullary adenocarcinomas and they found that with this panel, confirmation of histological typing in most cases it was possible, especially in cases whose histology was mixed and poorly differentiated carcinomas. In this study did not evaluate the

clinical behavior and development of these tumors, histological conducted only immunohistochemical and correlation [34].

For these reasons, the support immunohistochemistry for morphological classification of ampullary carcinoma is highly desirable, especially for tumors with lower differentiation. The combination of several markers panels are useful to better delineate these tumor cell line.

Conclusion

Differences in histolomorphological classifications make it difficult

References

- 1 Albores-Saavedra J, Schwartz AM, Batich K, Henson DE (2009) Cancers of the ampulla of vater: demographics, morphology, and survival based on 5,625 cases from the SEER program. J Surg Oncol 100: 598-605.
- 2 Benhamiche AM, Jouve JL, Manfredi S, Prost P, Isambert N, et al. (2000) Cancer of the ampulla of Vater: results of a 20-year population-based study. Eur J Gast and Hep 12: 75-79.
- 3 Neoptolemos JP, Talbot IC, Carr-Locke DL, Shaw DE, Cockleburgh R, et al. (1987) Treatment and outcome in 52 consecutive cases of ampullary carcinoma. Br J Surg 74: 957-961.
- 4 Winter JM, Cameron JL, Olino K, Herman JM, Jong MC, et al. (2010) Clinicopathologic analysis of ampullary neoplasms in 450 patients: implications for surgical strategy and long-term prognosis. J Gastrointest Surg 14: 379-387.
- 5 Brennan MF (1995) Surgical management of peripancreatic cancer. In: Bland KL, Karakoukis CP, Copeland EM (eds.) Atlas of Surgical Oncology, WB Saunders Company, Philadelphia.
- 6 Defrain C, Chang CY, Srikureja W, Nguyen PT, Gu M, et al. (2005) Cytologic features and diagnostic pitfalls of primary ampullary tumors by endoscopic ultrasound-guided fine-needle aspiration biopsy. Cancer 105: 289-297.
- 7 Zhou J, Zhang Q, Li P, Shan Y, Zhao D, et al. (2013) Prognostic relevance of number and ratio of metastatic lymph nodes in resected carcinoma of the ampulla of Vater. Chin J Cancer Res 25: 735-742.
- 8 Morris-Stiff G, Alabraba E, Tan YM, Shapey I, Bhati C, et al. (2009) Assessment of survival advantage in ampullary carcinoma in relation to tumour biology and morphology. Eur J Surg Oncol 35: 746-750.
- 9 Sakata J, Shirai Y, Wakai T, Ajioka Y, Akazawa K, et al. (2011) Assessment of the nodal status in ampullary carcinoma: the number of positive lymph nodes versus the lymph node ratio. World J Surg 35: 2118-2124.
- 10 Cattel RB, Pyrtek LJ (1949) An appraisal of pancreatoduodenal resection: a follow-up study of 61 cases. Ann Sur 129: 840-848.
- 11 Fischer HP, Zhou H (2000) Pathologie der Papilla Vateri. In: Doerr W, Seifert G, Uehlinger E (eds.) Spezielle Pathologische Anatomie: Pathologie der Leber und der Gallenwege (2nd edn.). Springer, Berlin Heidelberg New York Tokyo, pp: 1219-1257.
- 12 Fischer HP, Zhou H (2004) Pathogenesis of carcinoma of the papilla of Vater. J Hepatobiliary Pancreat Surg 11: 301-309.
- 13 Adler DG, Qureshi W, Davila R, Gan SI, Lichtenstein D, et al. (2006). The role of endoscopy in ampullary and duodenal adenomas. Gastrointest Endosc 64: 849-854.

to evaluate and compare clinical studies of ampullary carcinomas. This fact, the histological division into two main types is necessary for therapeutic and prognostic comparison of this neoplasia. The immunohistochemical panels were then developed to establish the intestinal versus pancreatobiliary histological patterns in order to better stratify the ampullary adenocarcinomas and establish appropriate management protocols. We believe that the better characterization of the molecular mechanisms of different ampullary carcinoma phenotypes will provide not only a better understanding of this disease, but also the possibility of discovering new therapeutic targets.

- 14 Galle TS, Juel K, Bülow S (1999) Causes of death in familial adenomatous polyposis. Scand J Gastroenterol 34: 808-812.
- 15 Costi R, Caruana P, Sarli L, Violi V, Roncoroni L, et al. (2001) Ampullary adenocarcinoma in neurofibromatosis type 1. Case report and literature review. Mod Pathol 14: 1169-1174.
- 16 Matthews JJ, Roberts R, O'Reilly DA, Schick S, Kingsnorth AN (2002) Muir-Torre syndrome: a case for surveillance of the ampulla of Vater. Digest Surg 19: 65-66.
- 17 Liu TH, Chen J, Zeng XJ (1983) Histogenesis of pancreatic head and ampullary region carcinoma. Chin Med J 96: 167-174.
- 18 O'Connel JB, Maggard MA, Manunga J, Tomlinson JS, Reber HA, et al. (2008) Survival after resection of ampullary carcinoma: a national population-based study. Ann Surg Oncol 15: 1820-1827.
- 19 Tuncer E, Turk NS, Araci S, Düzcan SE, Demirkan NC (2011) Expression of p16 protein and cyclin D1 in periampullary carcinomas. Turk J Pathol 27: 17-22.
- 20 Agoff SN, Crispin DA, Bronner MP, Dail DH, Hawes SE, et al. (2001) Neoplasms of the ampulla of Vater with concurrent pancreatic intraductal neoplasia: a histological and molecular study. Mod Pathol 14: 139-143.
- 21 Morini S, Perrone G, Borzomati D (2013) Carcinoma of the ampulla of Vater: morphological and immunophenotypical classification predicts overall survival. Pancreas 42: 60-66.
- 22 Pomianowska E, Grzyb K, Westgaard A, Clausen OP, Gladhaug IP, et al. (2012) Reclassification of tumour origin in resected periampullary adenocarcinomas reveals underestimation of distal bile duct cancer. Eur J Surg Oncol 38: 1043-1050.
- 23 Kimura W, Futakawa N, Yamagata S, Wada Y, Kuroda A, et al. (1994) Different clinicopathologic findings in two histologic types of carcinoma of papilla of Vater. Jpn J Cancer Res 85: 161-166.
- 24 Sonoue H, Suda K, Nobukawa B (2008) Does ampullary carcinoma arise from distended glands in the papilla od Vater? J Hepatobiliary Pan 15: 161-168.
- 25 Zhou J, Zhang Q, Li P (2014) Prognostic factors of carcinoma of the ampulla of Vater after surgery. Tumour Biol 35: 1143-1148.
- 26 Westgaard A, Tafjord S, Farstad IN, Inger N, Cvancarova, et al. (2008) Pancreatobiliary versus intestinal histologic type of differentiation is an independent prognostic factor in resected periampullary adenocarcinoma. BMC Cancer 8: 170.
- 27 Ruemmele P, Dietmaier W, Terracciano L, Tornillo L, Bataille F, et al. (2009) Histopathologic features and microsatellite instability of

cancers of the papilla of Vater and their precursor lesions. Am J Surg Pathol 33: 691-704.

- 28 Kawabata Y, Tanaka T, Nishisaka T, Inao T, Nishi T, et al. (2010) Cytokeratin 20 (ck20) and apomucin 1 (MUC1) expression in ampullary carcinoma: correlation with tumor progression and prognosis. Diagn Pathol 5: 75.
- 29 MDoepker MP, Thompson ZJ, Centeno BA, Kim RD, Wong J, et al. (2016) Clinicopathologic and survival analysis of resected ampullary adenocarcinoma. J Clin Oncol 114: 170-175.
- 30 Balci S, Basturk O, Saka B (2015) Substaging nodal status in ampullary carcinomas has significant prognostic value: proposed revised staging based on an analysis of 313 well-characterized cases. Ann Surg Oncol 22: 4392-4401.
- 31 Kadmon M, Tandara A, Herfarth C (2001) Duodenal adenomatosis in familial adenomatous polyposis coli. A review of literature and

results from the Heidelberg Polyposis Register. Int J Colorect Dis 16: 63-75.

- 32 Howe JR, Klimstra DS, Cordon-Cardo C (1997) K-ras mutation in adenomas and carcinomas of the ampulla of Vater. Clin Cancer Res 3: 129-133.
- 33 Perrone G, Santini D, Zagami M (2006) COX-2 expression of ampullary carcinoma: correlation with different histotypes and clinicopayhological parameters. Virch Archiv 449: 334-340.
- 34 Ang DC, Shia J, Tang LH (2014) The utility of immunohistochemistry in subtyping adenocarcinoma of the ampulla of Vater. Am J Surg Pathol 38: 1371-1379.
- 35 Chang DK, Jamieson NB, Johns AL (2013) Histomolecular phenotypes and outcome in adenocarcinoma of the ampulla of Vater. J Clin Oncol 31: 1348-1356.