Portal Vein Bleeding after Pancreatectomy: Diagnosis and Stent Graft Repair - A Consecutive Case Series

Kojiro Suzuki^{1,2}, Tomoki Ebata³, Tomohiro Komada², Masaya Matsushima², Takashi Mizuno³, Tsuyoshi Igami³, Gen Sugawara³, Yukihiro Yokoyama³, Shinji Naganawa², Masato Nagino³

¹Department of Radiology, Aichi Medical University, 1-1 Yazako Karimata, Nagakute, 480-1195, Japan ²Department of Radiology, Nagoya University Graduate School of Medicine, 65 Tsurumai-cho, Showaku, Nagoya, 466-8550, Japan

³Division of Surgical Oncology, Department of Surgery, Nagoya University Graduate School of Medicine, 65 Tsurumai-cho, Showa-ku, Nagoya, 466-8550, Japan

ABSTRACT

Objective Postoperative bleeding is a severe complication that can occur after pancreatectomy. Bleeding mainly arises from peripancreatic arteries, but the portal venous system can also rarely cause bleeding. This study assessed portal vein bleeding after pancreatectomy. **Methods** Between November 2013 and August 2016, five patients (three males, two females; median age, 75 years; age range, 66-78 years) with postoperative portal vein bleeding underwent stent graft repair. Angiography and fistulography were performed in four and five patients, respectively. Patients were retrospectively analyzed with regard to radiological findings and clinical outcome. **Results** All patients developed pancreatic leakage after surgery. Angiography demonstrated portal vein pseudoaneurysm in one patient and no evidence of bleeding in the other three patients. Fistulography demonstrated the peritoneal cavity with pancreatic leakage connecting with the portal venous system in all five patients. Stent grafts achieved hemostasis with portal flow preservation in all patients. Four patients were discharged and one patient died of multiorgan failure in hospital. **Conclusions** Fistulography is useful to depict sources of portal vein bleeding. Stent grafts appear to offer effective treatment for portal vein bleeding after pancreatectomy.

INTRODUCTION

Despite declining mortality rates after pancreatic surgery, postoperative bleeding remains one of the most serious complications, particularly in high-volume centers [1, 2, 3]. Bleeding occurs in 1-8% of cases, but accounts for 11-38% of mortality [4, 5, 6]. The peripancreatic vascular structures that may be sources of bleeding are mainly the stump of the gastroduodenal artery, hepatic artery, splenic artery, or a branch of the superior mesenteric artery [1, 3, 4, 5, 6]. Although quite a rare occurrence, the portal venous system can also be a source of postoperative bleeding. The frequency of portal vein bleeding after pancreatectomy is reportedly <1% (0.1-0.7%) [7, 8, 9]. Like arterial bleeding, portal vein bleeding also can cause morbidity [7].

With recent advances in interventional procedures, embolization and stent grafts have been widely used, gaining acceptance for the treatment of arterial

Received April 28th, 2017-Accepted May 10th, 2017
Keywords Aneurysm, False; Pancreas; Pancreatectomy; Portal vein
Correspondence Kojiro Suzuki
Department of Radiology
Aichi Medical University
1-1 Yazako Karimata, Nagakute
480-1195, Japan
Tel +81-561-62-3311
Fax +81-561-63-3268
E-mail kojiro@aichi-med-u.ac.jp

bleeding after pancreatectomy. Systematic reviews comparing endovascular therapy and laparotomy for postpancreatectomy bleeding have revealed that hemostasis stays about the same (endovascular therapy, 76-80%; laparotomy, 73-76%). However, the mortality rate associated with endovascular therapy appears lower than that with laparotomy (20-22% vs. 43-47%, respectively) [10, 11].

As to bleeding from the portal vein, no case series appear to have been reported. We describe herein the five consecutive patients with intra-abdominal bleeding from the portal vein after pancreatectomy in which stent graft repair was performed.

MATERIALS AND METHODS

Patients

Our institutional review board approved the retrospective collection of data and data analysis for this study, and the requirement for informed consent from the patients was waived. Between November 2013 and August 2016, five consecutive patients (three males, two females; median age, 75 years; age range, 66-78 years) with portal vein bleeding after pancreatic surgery underwent placement of a stent graft at the portal vein. The primary tumor was bile duct carcinoma in two patients, and gall bladder carcinoma, ampullary carcinoma, and metastatic pancreatic tumor from renal cell carcinoma in one patient each.

The resection procedure for the tumor was pancreaticoduodenectomy in three patients, extrahepatic bile duct resection and partial resection of the pancreatic head in one patient, and distal pancreatectomy in one patient. Two patients also underwent right hepatectomy and caudate lobectomy combined with resection and reconstruction of the portal vein.

Stent Graft Procedures

Placement of a stent graft was performed as follows. In the first patient, definitive surgical repair for portal vein bleeding was attempted at the start. However, surgical repair was difficult because of severe postoperative intraabdominal adhesions. The therapeutic strategy was thus changed intraoperatively to stent graft deployment. The portal venous system was accessed by an ultrasoundguided transhepatic approach. An 18-gauge Cliny ultrasound puncture needle (Create Medic, Yokohama, Japan) was placed into a peripheral portal vein branch of the left lateral segment of the liver. The Seldinger technique was used to place a 5-Fr sheath into the main portal vein. Direct portography was then performed using a 4-Fr catheter. The diameter and length of the portal vein and the superior mesenteric vein were measured. The 5-Fr sheath was exchanged for a 12-Fr sheath over a guidewire. Then, a stent graft was deployed from the superior mesenteric vein to the main portal vein. Post-dilatation was performed with a balloon catheter. At the end of the procedure, the punctured hepatic tract was closed with 0.035-inch coils.

In the remaining four patients, stent graft repair was planned from the start. The portal venous system was accessed by a transileocolic approach. The ileocolic vein was punctured with an 18-gauge needle under laparotomy. And, a 12-Fr sheath (n=2), 14-Fr sheath (n=1), or 10-Fr sheath (n=1) was inserted to the superior mesenteric vein over a guidewire. Direct portography was then performed using a 4-Fr catheter, and the diameter and length of the portal vein and superior mesenteric vein were measured. A stent graft was then deployed. Postdilatation was performed with a balloon catheter.

The stent graft was selected based on the diameters of the portal vein and superior mesenteric vein. A Gore Excluder contralateral leg endoprosthesis (W. L. Gore & Associates, Flagstaff, AZ) was used in four patients, and a Fluency stent graft (Bard, Tempe, AZ) was used in one patient.

In two patients, the bleeding site was near the confluence of the splenic vein and superior mesenteric vein. The splenic vein and inferior mesenteric vein were thus embolized with 0.035-inch coils and/or Amplatzer vascular plug (St Jude Medical, St Paul, MN) before stent graft deployment.

Assessments

Patients were analyzed with regard to clinical findings, diagnosis of portal vein bleeding, stent graft deployment,

and clinical outcome. To clarify the effects of stent graft repair, results were assessed with regard to technical success and clinical efficacy. Technical success was defined as exact deployment of the stent graft to cover the site of portal venous injury without complication, and preservation of portal flow at final angiography. Clinical efficacy was defined as freedom from portal vein bleeding after stent graft deployment.

RESULTS

Clinical and Radiological Findings

Clinical and radiological findings are summarized in **Table 1**. All five patients developed pancreatic leakage after pancreatectomy. According to the International Study Group on Pancreatic Fistula grading [12], four patients suffered grade B pancreatic leakage and one patient suffered grade C pancreatic leakage.

Intra-abdominal bleeding through the intraoperatively placed drains was identified 10-14 days (median, 11 days) after initial surgery. All patients were managed by transfusion of red blood cell and/or intravenous fluids. According to the International Study Group of Pancreatic Surgery grading [13], four patients suffered grade B bleeding and one patient suffered grade C bleeding.

Emergency angiography was performed as the initial management tool for intra-abdominal bleeding in four patients. Selective angiography of the celiac, common hepatic, and superior mesenteric artery demonstrated no evidence of arterial bleeding. Venous-phase selective angiography was also acquired as indirect portography. Indirect portography demonstrated no evidence of venous leakage. However, one patient showed pseudoaneurysm at the splenic vein near the confluence with the superior mesenteric vein (**Figure 1a, b**).

Following angiography to reposition and/or exchange the peripancreatic drain, traction was placed on the drains and contrast medium was injected via the drains in four patients. In three of these four patients, this contrast study showed communication between the peritoneal cavity and portal venous system, indicating portal vein bleeding (Figure 2a, b). In the other patient, no bleeding site was identified at that time and tentative bleeding repeated during follow-up. At 15 days after first bleeding, fistulography showed the portal vein and re-bleeding was present. In the remaining patient without angiography, bleeding occurred during fistulography, and the portal vein was demonstrated on fistulography. Finally, portal vein bleeding was diagnosed by fistulography in all patients. After fistulography, no patients developed severe infections such as bacteremia.

The bleeding site of the portal venous system was the main portal vein in two patients, the confluence of the superior mesenteric vein and portal vein in one patient, the stump of the splenic vein in one patient, and the splenic vein near the confluence in one patient. In four patients, the bleeding site was where the operatively placed

Table 1. Clinical and radiological findings.

Patient No.	Age/Sex	Primary tumor	Initial surgical procedure					Intra-	Diagnosis of PV bleeding	
			Type of pancreatectomy	Combined resection		Pancreatic fistula	PPH grading	abdominal bleeding after	Angiography	Fistulography
				Hepatectomy	PVR	grading ^b	grading ^c	surgery		
1	75/M	Distal bile duct carcinoma	PD	_a	-	В	С	11 days	-	+
2	69/F	Ampullary carcinoma	PD	-	-	В	В	13 days		+
3	66/M	Gallbladder carcinoma	PR of pancreatic head	RH	+	В	В	14 days	-	+
4	77/M	Metastatic pancreatic tumor	DP	PR of \$3, 8	-	В	В	10 days	-	+
5	78/F	Diffuse bile duct carcinoma	PD	RH	+	С	В	10 days	+ ^d	+

DP distal pancreatectomy with splenectomy; PD pancreaticoduodenectomy; PPH postpancreatectomy

hemorrhage; PR partial resection; PV portal vein; PVR portal vein resection and reconstruction; RH

right hepatectomy with resection of the caudate lobe and extrahepatic bile duct

^a Right hepatic lobe was previously resected due to liver metastasis from colon cancer

^b International Study Group on Pancreatic Fistula (ISGPF) definition

^c International Study Group of Pancreatic Surgery (ISGPS) definition

 $^{\rm d}\, {\rm Pseudoaneurysm}$ of portal venous system

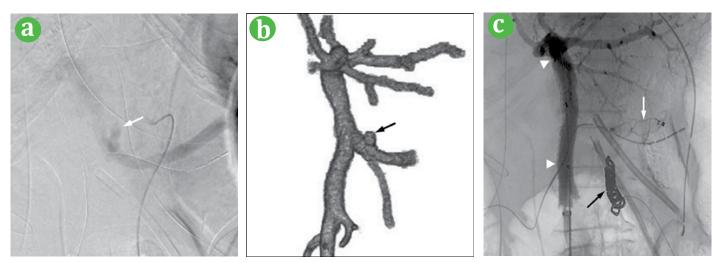

Figure 1. Patient No. 5: (a). Indirect portography after selective celiac arteriography and (b). 3-dimensional CT angiography show pseudoaneurysm of the splenic vein near the confluence (arrow). (c). Portography after stent graft deployment (arrowhead) shows good portal flow. The splenic vein (white arrow) and inferior mesenteric vein (black arrow) are embolized with a vascular plug and coils, respectively.

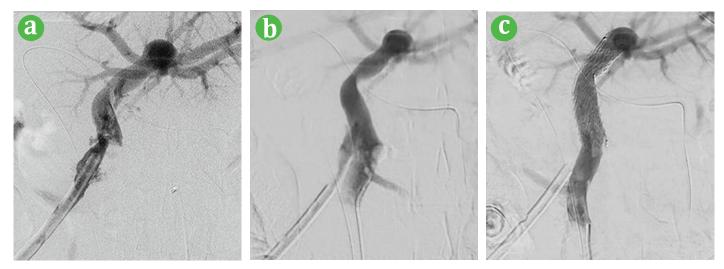

Figure 2. Patient No. 3: (a). Fistulography from the drain shows the cavity of the pancreatic leakage that communicates with the portal venous system. (b). Direct portography from the superior mesenteric vein shows contrast extravasation into the tract of the drain. (c). Portography after stent graft deployment shows no contrast extravasation and good portal flow.

peripancreatic drain crossed on both fistulography and computed tomography (CT) scan. In one patient with portal vein pseudoaneurysm, the bleeding site was separate from the drain, but was enclosed by pancreatic leakage.

Stent Graft Repair

The results of stent graft repair are summarized in **Table 2**. The interval between primary surgery and stent graft deployment was 10-25 days (median, 13 days). In all patients, stent grafts were successfully deployed to cover the site of portal venous injury. And, final portography after stent graft deployment showed good portal flow **(Figure 1c, 2c)**. Thus, clinical efficacy was achieved in all five patients.

Clinical Course

Clinical courses after stent graft placement are summarized in **Table 3**. The follow-up period was 2-23 months (median, 9 months). After the procedure, the patients remained free of further portal vein bleeding. Thus, clinical efficacy was achieved in all five patients. Four patients were discharge in good health, but the remaining patient died of multiorgan failure two months after placement of a stent graft.

During follow-up, patency of the stent graft was assessed by Doppler ultrasonography and/or contrastenhanced CT scan every three-six months. The stent graft was occluded with thrombus after 13 months in the first patient, and after four months in the second patient. The two earliest patients had not been receiving chronic anticoagulation therapy. Systemic anticoagulation therapy was initiated after stent graft occlusion. However, recanalization of portal flow was not achieved. The last three patients therefore received chronic anticoagulation

Table 2. Stent grafts for portal vein bleeding.

therapy using warfarin after placement of a stent graft. However, anticoagulation therapy was immediately discontinued in one of the three patients because of poor general condition. All three patients remained free of stent graft thrombus during follow-up.

DISCUSSION

Although the exact mechanisms underlying postpancreatectomy bleeding remain elusive, pancreatic leakage and localized infection are thought to represent major contributors [5, 14]. The effects of localized infection and pancreatic juices likely weaken and erode the blood vessel walls. Mechanical irritation by the drain is another cause of bleeding [15]. In our series, pancreatic leakage occurred in all patients, and the drain was in contact with the bleeding site in four of the five patients. Previous articles of portal vein bleeding have also reported bleeding sites in proximity to the drain [16, 17].

Indirect portography following selective arteriography could not detect a bleeding source in three of the four patients. Previous article has also reported postulated causes of false-negative angiography, including pauses in intermittent bleeding or a venous origin of bleeding, which is difficult to identify after arteriography [2]. In one patient, indirect portography could demonstrate pseudoaneurysm at the splenic vein. Burke *et al.* [17] reported a similar case in which portal vein pseudoaneurysm was diagnosed by indirect portography. When arteriography fails to identify a bleeding source, consideration of the possibility of bleeding from the portal venous system is also important.

On the other hand, fistulography was helpful to identify bleeding sites involving the portal venous system in all five patients. Fistulography demonstrated not only a cavity

Patient No.	SG after surgery	Bleeding site	Approach	PV diameter	SMV diameter	SG deployment	SG diameter	SG length	Combined embolization	Technical success
1	11 days	Confluence of SMV and SpV	Transhepatic	15 mm	13 mm	PV-SMV	16-14.5 mm	70 mm	IMV, SpV, LGV	Yes
2	13 days	Main PV	Transileocolic	9 mm	8 mm	PV	10 mm	40 mm	-	Yes
3	14 days	Main PV	Transileocolic	14 mm	11 mm	PV-left PV ^a	16-14.5 mm	70 mm	-	Yes
4	10 days	Stump of SpV	Transileocolic	15 mm	13 mm	PV-SMV	16-14.5 mm	70 mm	-	Yes
5	25 days	SpV	Transileocolic	13 mm	10 mm	PV-SMV	16-12 mm	70 mm	IMV, SpV	Yes

IMV inferior mesenteric vein; LGV left gastric vein; PV portal vein; SG stent graft; SMV superior mesenteric vein; SpV splenic vein ^aRight hepatic lobe had already been resected by intimal surgery

			-			
Patient No.	Clinical Efficacy	Discharge	SG Occlusion	Chronic Anticoagulation	Follow-Up	Cause Of Death
1	Yes	Yes	13 months	-	23 months (dead)	Recurrence
2	Yes	Yes	4 months	-	9 months (dead)	Liver failure
3	Yes	Yes	-	+	12 months (dead)	Recurrence
4	Yes	Yes	-	+	7 months (alive)	
5	Yes ^a	No	-	+ ^b	2 months (dead)	Multiorgan failure

SG stent graft

^a Arterial bleeding from the pancreatic cut surface was embolized five weeks after stent graft deployment

^b Anticoagulation was discontinued because of poor general condition

associated with leakage, but also the portal vein, indicating portal vein bleeding. Yoshida *et al.* [8] and Ginsburg *et al.* [16] also described the utility of fistulography to diagnose portal vein bleeding. Our study agrees with previous reports, and fistulography seems to offer the valuable modality to elucidate bleeding sites of the portal vein.

Choice of treatment for portal vein bleeding after pancreatectomy may depend on the clinical presentation. Reported approaches to treatment include surgical repair [9, 17], stent grafting [16], and temporary balloon occlusion and conservation [8]. In our first patient, we abandoned definitive surgical repair because of severe intra-abdominal adhesions. The treatment strategy was therefore changed to stent graft repair intraoperatively. Our experience with this patient led us to select stent grafts as the first-line treatment in the next four patients.

The use of stent grafts in the treatment of postoperative arterial bleeding appears feasible, effective, and safe [18, 19]. Stent grafts are now considered the first-line treatment for arterial bleeding under critical condition in which the consequences of hepatic artery or superior mesenteric artery occlusion may be disastrous. In the same manner as for arterial bleeding, the use of stent grafts for portal vein bleeding offers a reliable treatment option. In our series, all patients achieved hemostasis and avoided rebleeding from the portal vein. However, surgery remains a therapeutic option when endovascular procedures are not available.

To deploy a stent graft at the portal vein, either a transhepatic or a transileocolic approach can be applied. Other reports [16, 20, 21] have selected the percutaneous transhepatic approach. The merit of that approach is the reduced invasiveness compared to the transileocolic approach, because the transileocolic approach requires laparotomy. However, a transileocolic approach also has some advantages in patients with postsurgical bleeding. Laparotomy allows the treatment of factors that contribute to bleeding, such as anastomotic disruption or intra-abdominal collections.

The necessity of anticoagulation therapy after stent graft deployment at the portal vein remains unclear. Our first two patients were followed without chronic anticoagulation therapy, but the stent grafts were thrombosed after 13 months and 4 months, respectively. Later patients were therefore administered warfarin just in case. Although the follow-up periods were very short, the patency of the stent grafts has been preserved without thrombus. Further studies are required to evaluate the necessity of prophylactic anticoagulation therapy following stent graft deployment.

The present study showed limitations related to the retrospective design and small cohort size. This is because portal vein bleeding after pancreatectomy is quite a rare complication compared with arterial bleeding. Accumulation of further cases is thus necessary to assess the clinical features and efficacy of stent graft repair.

CONCLUSION

In conclusion, the portal vein has the potential to cause intra-abdominal bleeding after pancreatic surgery. Fistulography appears useful in diagnosing portal vein bleeding, and placement of a stent graft is available as a therapeutic option for portal vein bleeding after pancreatectomy.

Conflict of Interest

The authors declare that they have no conflict of interest.

References

1. Correa-Gallego C, BrennanMF, D'Angelica MI, Dematteo RP, Fong Y, Kingham TP, et al. Contemporary experience with postpancreatectomy hemorrhage: results of 1,122 patients resected between 2006 and 2011. J Am Coll Surg 2012; 215:616-21. [PMID: 22921325]

2. Wellner UF, Kulemann B, Lapshyn H, Hoeppner J, Sick O, Makowiec F, et al. Postpancreatectomy hemorrhage-incidence, treatment, and risk factors in over 1,000 pancreatic resections. J Gastrointest Surg 2014; 18:464-75. [PMID: 24448997]

3. Yekebas EF, Wolfram L, Cataldegirmen G, Habermann CR, Bogoevski D, Koenig AM, et al. Postpancreatectomy hemorrhage: diagnosis and treatment: an analysis in 1669 consecutive pancreatic resections. Ann Surg 2007; 246:269-80. [PMID: 17667506]

4. van Berge Henegouwen MI, Allema JH, van Gulik TM, Verbeek PC, Obertop H, Gouma DJ. Delayed massive haemorrhage after pancreatic and biliary surgery. Br J Surg 1995; 82:1527-31. [PMID: 8535810]

5. Tien YW, Lee PH, Yang CY, Ho MC, Chiu YF. Risk factors of massive bleeding related to pancreatic leak after pancreaticoduodenectomy. J Am Coll Surg 2005; 201:554-9. [PMID: 16183493]

6. Trede M, Schwall G. The complications of pancreatectomy. Ann Surg 1988; 207:39-47. [PMID: 3276272]

7. Treckmann J, Paul A, Sotiropoulos GC, Lang H, Ozcelik A, Saner F, et al. Sentinel bleeding after pancreaticoduodenectomy: a disregarded sign. J Gastrointest Surg 2008; 12:313-8. [PMID: 17952516]

8. Yoshida T, Matsumoto T, Morii Y, Aramaki M, Bandoh T, Kawano K, et al. Delayed massive intraperitoneal hemorrhage after pancreatoduodenectomy. Int Surg 1998; 83:131-5. [PMID: 9851330]

9. Boggi U, Del Chiaro M, Croce C, Amorese G, Signori S, Vistoli F, et al. Vascular complications of pancreatectomy. JOP. J Pancreas 2007; 8:102-13. [PMID: 17228142]

10. Limongelli P, Khorsandi SE, Pai M, Jackson JE, Tait P, Tierris J, et al. Management of delayed postoperative hemorrhage after pancreaticoduodenectomy: a meta-analysis. Arch Surg 2008; 143:1001-7. [PMID: 18936380]

11. Roulin D, Cerantola Y, Demartines N, Schäfer M. Systematic review of delayed postoperative hemorrhage after pancreatic resection. J Gastrointest Surg 2011; 15:1055-62. [PMID: 21267670]

12. Bassi C, Dervenis C, Butturini G, Fingerhut A, Yeo C, Izbicki J,et al. Postoperative pancreatic fistula: an international study group (ISGPF) definition. Surgery 2005; 138:8-13. [PMID: 16003309]

13. Wente MN, Veit JA, Bassi C, Dervenis C, Fingerhut A, Gouma DJ, et al. Postpancreatectomy hemorrhage (PPH): an International Study Group of Pancreatic Surgery (ISGPS) definition. Surgery 2007; 142:20-5. [PMID: 17629996]

14. Choi SH, Moon HJ, Heo JS, Joh JW, Kim YI. Delayed hemorrhage after pancreaticoduodenectomy. J Am Coll Surg 2004; 199:186-91. [PMID: 15275871]

15. Suzuki K, Mori Y, Komada T, Matsushima M, Ota T, Naganawa S. Stentgraft treatment for bleeding superior mesenteric artery pseudoaneurysm after pancreaticoduodenectomy. Cardiovasc Intervent Radiol 2009; 32:762-6. [PMID: 19184196] 16. Ginsburg M, Ferral H, Alonzo MJ, Talamonti MS. Percutaneous transhepatic placement of a stent-graft to treat a delayed mesoportal hemorrhage after pancreaticoduodenectomy. World J Surg Oncol 2014; 12:315. [PMID: 25315011]

17. Burke CT, Park J. Portal vein pseudoaneurysm with portoenteric fistula: an unusual cause for massive gastrointestinal hemorrhage. Semin Intervent Radiol 2007; 24:341-5. [PMID: 21326482]

18. Lim SJ, Park KB, Hyun DH, Hyun DH, Do YS, Park HS, et al. Stent graft placement for postsurgical hemorrhage from the hepatic artery: clinical outcome and CT findings. J Vasc Interv Radiol 2014; 25:1539-48. [PMID: 25149115]

19. Bellemann N, Sommer CM, Mokry T, Kortes N, Gnutzmann D, Gockner T, et al. Hepatic artery stent-grafts for the emergency treatment of acute bleeding. Eur J Radiol 2014; 83:1799-803. [PMID: 25059599]

20. Charvat F, Maskova J, Belina F, Buric I, Lacman J, Fuksa Z, et al. Portal vein erosion: a rare hemorrhagic complication of acute pancreatitis treated by percutaneous stent-graft placement. J Vasc Interv Radiol 2010; 21:411-2. [PMID: 20171562]

21. Ierardi AM, Berselli M, Cuffari S, Castelli P, Cocozza E, Carrafiello G. Uncommon case of a post-traumatic portal vein pseudoaneurysm treated with percutaneous transhepatic stent grafting. Cardiovasc Intervent Radiol 2016; 39:1506-1509. [PMID: 27230514]