## **ROUND TABLE**

# **Pancreatic Cancer Imaging: Which Method?**

#### **Erwin Santo**

Department of Gastroenterology and Liver Diseases, Tel Aviv Sourasky Medical Center. Tel Aviv, Israel

#### Summary

Pancreatic cancer is the 10<sup>th</sup> most common malignancy and the 4<sup>th</sup> largest cancer killer in adults. Surgery offers the only chance of curing these patients. Complete surgical resection is associated with a 5-year survival rate of between 20 and 30%.

The challenge is how to best select those patients for curative surgery.

Early studies demonstrated excellent sensitivity of EUS in detecting pancreatic tumors in comparison to CT. Similarly, EUS showed an 85-94 % accuracy rate for T staging and 70-80 % accuracy rate for N staging. Later studies report on substantially less TN staging accuracy for EUS. Possible explanations and the problem of vascular involvement assessment by EUS will be provided. Considering the role of EUS in M staging and a comparison between EUS, MRI, and positron emission tomography, scanning will be presented.

A diagnostic algorithm for the evaluation of patients with a suspected pancreatic mass will be offered, stressing the pivotal role of EUS.

## Introduction

Pancreatic cancer is the 10<sup>th</sup> most common malignancy and has a dismal prognosis, for which reason surgical resection is the only chance for cure.

The patient with suspected pancreatic malignancy poses several challenges. First,

identification of a pancreatic lesion (tumor detection) is necessary. Second, accurate preoperative tumor staging is imperative for the optimal selection of patients for curative surgery.

Since its introduction in the 1980s, endoscopic ultrasound (EUS) rapidly proved to be the most sensitive and accurate tool for pancreatic tumor detection and staging.

In recent years, we witnessed a rapid improvement in the sensitivity and accuracy of the radiological and nuclear imaging techniques: multidetector, multiphasic CT with pancreatic protocols, magnetic resonance imaging (MRI) and positron emission tomography (PET) scans.

In this presentation, the performance of the various imaging modalities in the detection and staging of pancreatic cancer will be examined. A flow diagram for the evaluation of the patient with suspected pancreatic lesions will be used to conclude.

## EUS

## **Detection**

Numerous early publications indicated that EUS is highly sensitive for the detection of pancreatic tumors with rates higher than 90% [1, 2, 3].

There was no difference between the accuracy of the radial and the linear array instruments in the assessment of pancreatic neoplasms [4]. The advantage of EUS over classical CT was especially evident for lesions less than 3 cm in size: sensitivity of EUS 99%, CT 55% [1]. This advantage of EUS continued when compared to helical CT for lesions up to 1.5 cm: EUS 100 %, CT 67% [5].

In a recent review of the literature by Hunt and Faigel [6], EUS had a clearly superior rate in the detection of pancreatic tumors: EUS 97%, helical CT 73%. A newly published retrospective study [7] evaluated the sensitivity and specificity of multiphasic thin slice helical CT in the detection of cancers 2 cm or smaller at pathological examination. The sensitivity was 97% and specificity 100%.

## <u>Staging</u>

Staging is based on the TNM classification. T stage reflects tumor characteristics and invasion into neighboring structures. N stage assesses regional lymph node involvement and M stage assesses metastatic spread. A T4 lesion usually means vascular involvement, namely portal vein, splenomesenteric confluence, superior mesenteric vein and/or artery, splenic vein and/or artery, hepatic artery or celiac trunk [8].

Assessing vascular involvement is a difficult and problematic issue because it was defined differently in the various studies.

The most specific criteria were formulated by Snady *et al.* [9] and Brugge *et al.* [10]: 1) loss of interface between the tumor and the vessel wall; 2) a tumor within the vessel lumen; 3) collateral circulation; 4) an irregular vessel wall. The specificity of these criteria is 85-100% with an accuracy of 55-94%.

It is accepted that EUS is most accurate for diagnosing portal venous and splenic venous involvement with an accuracy up to 90% [1, 10]. EUS is less accurate in visualizing superior mesenteric vein/artery invasion.

A tumor size greater than 3 cm hinders accurate vascular invasion assessment. In earlier reports, T stage accuracy varied between 74-94% and N stage accuracy between 74-80% [11, 12, 13, 14]. In several recently published studies, a significantly lower performance of EUS in TN staging was observed: T stage 64-73% and N stage 56-69% [15, 16, 17].

There are several possible explanations for these differences. Most of the earlier studies were based on small sample size (40 patients or less), and most patients underwent surgery. In recent studies, only a minority of patients went to surgery, the rest being excluded because of advanced disease on initial imaging studies. Finally, there were the problems of large tumor size and the criteria used for vascular involvement.

In conclusion, although EUS is not meant to be an appropriate tool for assessing M stage because of its limited penetration, it can detect small liver metastases and ascites not visualized by other imaging modalities [18, 19].

## EUS guided fine needle aspiration (FNA)

EUS guided FNA has been established as a sensitive, specific and safe tool for acquiring a histological diagnosis in pancreatic tumors: sensitivity 75-90%, specificity 94-100%, complication rate about 1% [20, 21, 22, 23].

A distinct advantage of EUS guided FNA over US/CT guided FNA is that the first is performed at the initial examination and it is possible to biopsy lesions not detected by CT. A shorter needle trajectory and the use of smaller needles might reduce the danger of tumor seeding.

The main debate in EUS guided FNA concentrates on proper patient selection. It is generally accepted that patients with unresectable tumors should have FNA as a prerequisite for oncological treatment.

Many experts (especially surgeons) argue that FNA is not necessary for resectable tumors. On the other hand, not all pancreatic tumors are adenocarcinomas. Lymphomas, islet cell tumors, metastases and other rare tumors may require a different management approach. Cost effective analyses also favor the use of EUS guided FNA in the diagnostic algorithm [24].

There is also the benefit of performing celiac plexus neurolysis in the same session in

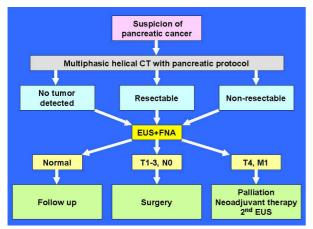

Figure 1. Evaluation of suspected pancreatic mass lesion.

patients having advanced disease with severe pain.

Last but not least, an important consideration should be the patient's desire (and his physician's as well) to positively diagnose cancer before embarking on radical surgery.

EUS guided biopsy of all pancreatic lesions has been the accepted policy at our institution for several years and it seems that the community is close to a consensus on this issue.

## EUS, CT, MRI

Older studies have indicated that CT and MRI perform equally in assessing the resectability of pancreatic cancer [25]. In a recent comparative study, MRI had a 96% accuracy versus 81% of helical CT in predicting resectability of pancreatic cancer [26]. Contrast enhanced MRI was found to be as accurate as contrast enhanced helical CT in the detection and staging of pancreatic cancer. MRI was more sensitive in the detection of small liver metastases [27].

Initially, EUS was found to be superior to MRI for the detection and staging of pancreatic tumors. In a recent publication, EUS had a positive predictive value (PPV) of 69 % versus 77% for MRI. In evaluating resectability, when both EUS and MRI agreed on resectability, PPV was 89% and the negative predictive values (NPV: prediction of unresectability) was 76% [28].

EUS was more accurate than helical CT and MRI in assessing the T stage of ampullary tumors (EUS 78%, CT 24%, MRI 46%) with no difference in N stage [29]. The main limitations of CT and MRI are that they both are also operator dependent tests and both have low sensitivity for the detection of small liver metastases (MRI is better than CT).

## РЕТ

EUS and PET were found to be more sensitive in the detection of pancreatic cancer than CT (EUS 93%, PET 87%, CT 53%). The main advantage of PET is in the detection of metastatic disease and clarifying uncertain CT findings in the liver [30].

## Conclusions

1. Advances in CT/MRI/PET improved their locoregional staging performance relative to EUS;

2. The main role of these modalities is in the detection of distant metastases;

3. EUS can detect tumors not imaged by other modalities;

4. EUS can clarify locoregional spread when CT/MR are equivocal;

5. M staging detects liver metastases and ascites;

6. Improved N staging with EUS guided FNA;

7. EUS guided celiac plexus neurolysis.

In summary, the combination of superior detection, good staging, tissue diagnosis and potential therapy makes EUS guided FNA a cost-effective modality.

An outline of the approach to the patient with suspected pancreatic neoplasm is presented in Figure 1.

**Keywords** Diagnostic Imaging; Endosonography; Pancreatic Neoplasms

## Correspondence

#### Erwin Santo Department of Gastroenterology and Liver

Diseases Tel Aviv Sourasky Medical Center 6 Weizman st. Tel Aviv Israel Phone: +972-3.697.4969 Fax: +972-3.697.4622 E-mail address: erwin@tasmc.health.gov.il

#### References

1. Rosch T, Lorenz R, Braig C, Feuerbach S, Siewert JR, Schusdziarra V, Classen M. Endoscopic ultrasound in pancreatic tumor diagnosis. Gastrointest Endosc 1991; 37:347-52. [PMID 2070987]

2. Snady H, Cooperman A, Siegel J. Endoscopic ultrasonography compared with computed tomography with ERCP in patients with obstructive jaundice or small peri-pancreatic mass. Gastrointest Endosc 1992; 38:27-34. [PMID 1612375]

3. Muller MF, Meyenberger C, Bertschinger P, Schaer R, Marincek B. Pancreatic tumors: evaluation with endoscopic US, CT, and MR imaging. Radiology 1994; 190:745-51. [PMID 8115622]

4. Gress F, Savides T, Cummings O, Sherman S, Lehman G, Zaidi S, Hawes R. Radial scanning and linear array endosonography for staging pancreatic cancer: a prospective randomized comparison. Gastrointest Endosc 1997; 45:138-42. [PMID 9040998]

5. Legmann P, Vignaux O, Dousset B, Baraza AJ, Palazzo L, Dumontier I, et al. Pancreatic tumors: comparison of dual-phase helical CT and endoscopic sonography. AJR Am J Roentgenol 1998; 170:1315-22. [PMID 9574609]

6. Hunt GC, Faigel DO. Assessment of EUS for diagnosing, staging, and determining resectability of pancreatic cancer: a review. Gastrointest Endosc 2002; 55:232-7. [PMID 11818928]

7. Bronstein YL, Loyer EM, Kaur H, Choi H, David C, DuBrow RA, et al. Detection of small pancreatic tumors with multiphasic helical CT. AJR Am J Roentgenol 2004; 182:619-23. [PMID 14975959]

8. Fleming ID, Cooper JS, Murphy GP, Sullivan BO, Sobin LH, Yarbro JW, et al. American Joint Committee on Cancer: AJCC Cancer Staging Manual. 5th ed. Philadelphia, PA, USA: Lippincott-Raven, 1997.

9. Snady H, Bruckner H, Siegel J, Cooperman A, Neff R, Kiefer L. Endoscopic ultrasonographic criteria of vascular invasion by potentially resectable pancreatic tumors. Gastrointest Endosc 1994; 40:326-33. [PMID 8056236] 10. Brugge WR, Lee MJ, Kelsey PB, Schapiro RH, Warshaw AL. The use of EUS to diagnose malignant portal venous system invasion by pancreatic cancer. Gastrointest Endosc 1996; 43:561-7. [PMID 8781933]

11. Nakaizumi A, Uehara H, Iishi H, Tatsuta M, Kitamura T, Kuroda C, et al. Endoscopic ultrasonography in diagnosis and staging of pancreatic cancer. Dig Dis Sci 1995; 40:696-700. [PMID 7895567]

12. Tio TL, Tytgat GN, Cikot RJ, Houthoff HJ, Sars PR. Ampullopancreatic carcinoma: preoperative TNM classification with endosonography. Radiology 1990; 175:455-61. [PMID 2183284]

13. Grimm H, Maydeo A, Soehendra N. Endoluminal ultrasound for the diagnosis and staging of pancreatic cancer. Baillieres Clin Gastroenterol 1990; 4:869-87. [PMID 2078789]

14. Rosch T, Braig C, Gain T, Feuerbach S, Siewert JR, Schusdziarra V, Classen M. Staging of pancreatic and ampullary carcinoma by endoscopic ultrasonography. Comparison with conventional sonography, computed tomography, and angiography. Gastroenterology 1992; 102:188-99. [PMID 1727753]

15. Buscail L, Pages P, Berthelemy P, Fourtanier G, Frexinos J, Escourrou J. Role of EUS in the management of pancreatic and ampullary carcinoma: a prospective study assessing resectability and prognosis. Gastrointest Endosc 1999; 50:34-40. [PMID 10385719]

16. Ahmad NA, Lewis JD, Ginsberg GG, Rosato EF, Morris JB, Kochman ML. EUS in preoperative staging of pancreatic cancer. Gastrointest Endosc 2000; 52:463-83. [PMID 11023561]

17. Akahoshi K, Chijiiwa Y, Nakano I, Nawata H, Ogawa Y, Tanaka M,et al. Diagnosis and staging pancreatic cancer by endoscopic ultrasound. Br J Radiol 1998; 71:492-6. [PMID 9691893]

18. Prasad P, Schmulewitz N, Patel A, Varadarajulu S, Wildi SM, Roberts S, et al. Detection of occult liver metastases during EUS for staging of malignancies. Gastrointest Endosc 2004; 59:49-53. [PMID 14722547]

19. Nguyen PT, Chang KJ. EUS in the detection of ascites and EUS guided paracentesis. Gastrointest Endosc 2001; 54:336-9. [PMID 11522974]

20. Giovannini M, Seitz JF, Monges G, Perrier H, Rabbia I. Fine-needle aspiration cytology guided by endoscopic ultrasonography: results in 141 patients. Endoscopy 1995; 27:171-7. [PMID 7601050]

21. Palazzo L, Roseau G, Gayet B, Vilgrain V, Belghiti J, Fekete F, Paolaggi JA. Endoscopic ultrasonography in the diagnosis and staging of pancreatic adenocarcinoma. Results of a prospective study with comparison to ultrasonography and CT scan. Endoscopy 1993; 25:143-50. [PMID 8491130]

22. Harewood GC, Wiersema MJ. Endosonographyguided fine needle aspiration biopsy in the evaluation of pancreatic masses. Am J Gastroenterol 2002; 97:1386-91. [PMID 12094855]

23. Williams DB, Sahai AV, Aabakken L, Penman ID, van Velse A, Webb J, et al. Endoscopic ultrasound guided fine needle aspiration biopsy: a large single centre experience. Gut 1999; 44:720-6. [PMID 10205212]

24. Chang KJ, Nguyen P, Erickson RA, Durbin TE, Katz KD. The clinical utility of endoscopic ultrasound-guided fine-needle aspiration in the diagnosis and staging of pancreatic carcinoma. Gastrointest Endosc 1997; 45:387-94. [PMID 9165320]

25. Megibow AJ, Zhou XH, Rotterdam H, Francis IR, Zerhouni EA, Balfe DM, et al. Pancreatic adenocarcinoma: CT versus MR imaging in the evaluation of resectability--report of the Radiology Diagnostic Oncology Group. Radiology 1995; 195:327-32. [PMID 7724748]

26. Sheridan MB, Ward J, Guthrie JA, Spencer JA, Craven CM, Wilson D, et al. Dynamic contrastenhanced MR imaging and dual-phase helical CT in the preoperative assessment of suspected pancreatic cancer: a comparative study with receiver operating characteristic analysis. AJR Am J Roentgenol 1999; 173:583-90. [PMID 10470884]

27. Schima W, Fugger R, Schober E, Oettl C, Wamser P, Grabenwoger F, et al. Diagnosis and staging of pancreatic cancer: comparison of mangafodipir trisodium-enhanced MR imaging and contrast-enhanced helical hydro-CT. AJR Am j Roentgenol 2002; 179:717-24. [PMID 12185052]

28. Ahmad NA, Lewis JD, Siegelman ES, Rosato EF, Ginsberg GG, Kochman ML. Role of endoscopic ultrasound and magnetic resonance imaging in the preoperative staging of pancreatic adenocarcinoma. Am J Gastroenterol 2000; 95:1926-31. [PMID 10950037]

29. Cannon ME, Carpenter SL, Elta GH, Nostrant TT, Kochman ML, Ginsberg GG, et al. EUS compared with CT, magnetic resonance imaging, and angiography and the influence of biliary stenting on staging accuracy of ampullary neoplasms. Gastrointest Endosc 1999; 50:27-33. [PMID 10385718]

30. Mertz HR, Sechopoulos P, Delbeke D, Leach SD. EUS, PET, and CT scanning for evaluation of pancreatic adenocarcinoma. Gastrointest Endosc 2000; 52:367-71. [PMID 10968852]