iMedPub Journals www.imedpub.com

DOI: 10.36648/2471-8157.7.9.153

Interventional Cardiology Journal ISSN 2471-8157 2021

Vol.7 No.10:153

Multiple Morphological Radial Artery Variants with Odds of Increased Procedural Complications in Percutaneous Coronary Procedure and Clinical Implications

Received: September 13, 2021; Accepted: November 02, 2021; Published: November 10, 2021

Abstract

Anatomic variants occurring in the radial artery often occur in singles, but occasionally may have 2 or more co-existing variants. Some of the variants may be etiologic in procedural complications when employed as vessel of choice in percutaneous coronary procedure. We present a brachioradial artery with multiple coexisting anatomic comorbidities that may increase probabilities of procedural complications when employed as vessel of choice in transradial percutaneous coronary procedure as vessel of choice in transradial percutaneous coronary procedure occurring in the left limb of a 68-year-old female cadaver. Variants encountered included high origin, the artery arising medially from the third part of the axillary artery (brachioradial), hypoplasty of the artery (diam. < 1.8 mm) plus some moderate tortuosity occurring in the artery just proximal to the cubital fossa, and more significantly, the artery presenting with a stenotic proximal origin.

Artery at origin ran medially and posteriorly placed to the ulnar nerve, then coursed superolateral, impinging on the ulnar nerve. Just proximal to the cubital fossa, artery travelled some length anteriorly placed to the median nerve before adopting the morphology of a normal radial artery in the forearm. Radial artery presenting with multiple coexisting variants will likely increase odds of procedural complications, including procedural elongation or failure in percutaneous coronary procedure. Thus, documenting radial artery variants provides surgeons, specialists, and radiologists with interventional insights.

Keywords: Percutaneous coronary procedure; High origin radial artery; Radial artery stenosis; Tortuosity; Transradial vs transfemoral procedure; Procedural complications

Olutayo Ariyo*

Department of Pathology, Thomas Jefferson University, Philadelphia, PA 19107, USA

*Corresponding author: Olutayo Ariyo

tmajor33@hotmail.com

Department of Pathology, Thomas Jefferson University, Philadelphia, PA 19107, USA

Citation: Ariyo O (2021) Multiple Morphological Radial Artery Variants with Odds of Increased Procedural Complications in Percutaneous Coronary Procedure and Clinical Implications. Interv Cardiol J Vol.7 No.10:153

Introduction

Increasingly, the radial artery (TRA) is used over the femoral artery (TFA) for percutaneous coronary procedure. Preference of TRA over TFA has resulted from more favorable outcomes, including fewer bleeding complications, better cost effectiveness, decreased hospital stay, decreased mortality or morbidity rates, and fewer access site complications [1].

Campeau (1989) was the first to use TRA as an alternative vessel of access to TFA, reporting only a 2% unsuccessful rate; from this Campeau predicted TRA may prove more effective and possibly safer than TFA [2]. Kiemeneji and Laaman (1995) considered

TRA stent implantation technique a safe approach, yielding high success rates and low incidence of bleeding complications, even during aggressive anticoagulation and confirmed TRA may be associated with increased patient comfort and may facilitate shortened hospitalization times and significant cost reduction [3].

Based on the evidence, TRA and TFA are the two main approaches used as a diagnostic and therapeutic purpose in catheterization. During a complete institutional transition from TFA to TRA, Kadev et al. (2014) compared the short- and long-term outcomes of TRA versus TFA in primary percutaneous using cardiovascular death and major adverse cardiac event (MACE) as primary end - points, a composite of death, stroke, reinfarction, and target vessel revascularization, at 30 days and 1 year. At 30 days, TRA compared to TFA was associated with a significant reduction of cardiovascular mortality, significant MACE reduction, and fewer access-site complications. At one year, the cardiovascular mortality and MACE rates also favored the TRA group [4]. Roussanov et al. (2008) employed multiple categories in determining cost-effectiveness, including access cost, catheter cost, contrast cost, closure device cost, and recovery cost for the TRA vs TFA to diagnostic cardiac catheterization; they reported that access cost was significantly higher in the Radial Group, catheter cost significantly lower in the TRA Group, contrast cost significantly lower in the Radial Group, but closure device cost significantly higher in the TRA than in TFA Group. Recovery cost was reported significantly lower in the Radial Group compared with the Femoral Group without closure device use [5].

Although TRA has numerous advantages over TFA, radial artery variants including high origin, size, tortuosity, loops, and stenosis are among the artery's morphological anatomic features reported etiologic in procedural complications, including procedural elongation and failures. Other complications include longer radiation exposure as concerns TRA [1]. The usual radial artery begins 1 cm distal to the intercondylar line at the elbow, but the artery may arise proximal to the elbow either from the axillary artery (AA), or from the brachial and are called the brachioradial artery (BRA), brachial, or superficial brachial artery (SBA). The BRA is reported occurring in 1 of 7 individuals with a 13.8% incidence, originating most frequently from the upper third brachial (65 plus or minus 4%) [6]. Thus, recognizing arterial branching variations in the upper limb can guide surgeons (orthopedics, vascular, hand) and interventional cardiologists in selecting appropriate

surgical interventions and assist neuroradiologists in interpreting of mages.

Case report

In the differential diagnosis of nonspecific abdominal pain, mesenteric ischemia is one of the first diagnoses that come to mind [5]. As in our case, typical lesions (trombus, nonocclusive lesion or embolism) were not observed in angiography of the patient with mesenteric ischemic prediagnosis, it brought to mind the diagnosis of MALS. To ensure the diagnosis before interfering the stenosis, CTA was repeated and the diagnosis was confirmed. Otherwise, if we interfered with the stenosis percutaneous, it would be impossible to open the stent where the ligament encircled and be iatrogenically embolized or the procedure would result in complication like vascular injury that we could not even think. We want to emphasize with our case that MALS should be brought to mind when interfering mesenteric arteries. The physicians dealing with vascular invasive intervention should evaluate the lesions with clinical experiences and have skeptical approach (Figure 1,2).

The main treatments of MALS are endovascular intervention, open surgery (intraperitoneal and retroperitoneal), robotic and laparoscopic surgery, coeliac ganglionectomy and percutaneous coeliac plexus blockade [6-9]. Our case recuperated with open surgery.

Conclusion

Multiple Morphological Radial Artery Variants with Odds of Increased Procedural Complications in Percutaneous Coronary Procedure and Clinical Implications is explains the proximal to

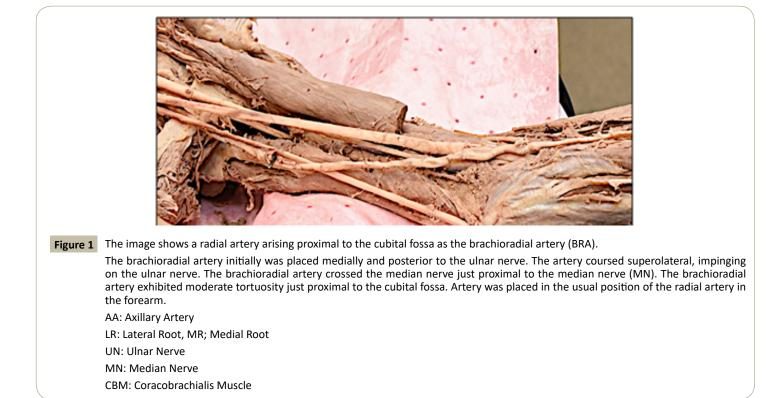

Vol.7 No.9:148

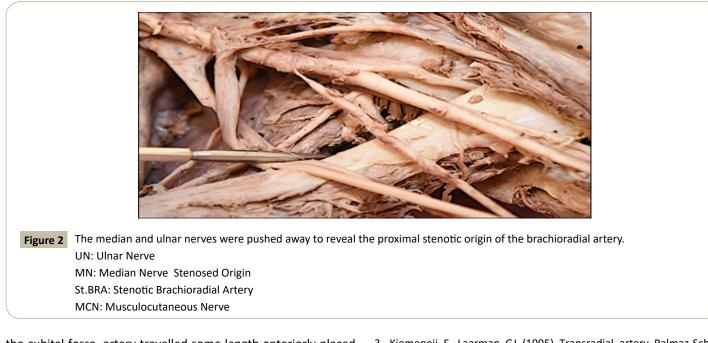

the cubital fossa, artery travelled some length anteriorly placed to the median nerve before adopting the morphology of a normal radial artery in the forearm. Radial artery presenting with multiple coexisting variants will likely increase odds of procedural complications, including procedural elongation or failure in percutaneous coronary procedure. Thus, documenting radial artery variants provides surgeons, specialists, and radiologists with interventional insights.

Acknowledgements

Dedicated to Prof. Raymond. J. Shea, a worthy mentor from whom I learned a great deal of Anatomy and for his caring mentoring. His approach to learning Anatomy, dubbed "Reconstruction and Deconstruction," is legendary. Immense thanks also to Ms Pamela Walter MFA, Jefferson College of Life Sciences for the helpful Editing and Resource guidance. To the wonderful donor, appreciation for contributing to knowledge even in death.

References

- Anjum I, Khan MA, Aadil M, Faraz A, Farooqui M, et al. (2017) Transradial vs. TransfemoralApproach in Cardiac Catheterization: A Literature Review. Cureus 9(6): e1309.
- 2. Campeau L (1989) Percutaneous radial artery approach for coronary angiography Catheter. Cardiovasc Diagn 16: 3-7.

- 3. Kiemeneij F, Laarman GJ (1995) Transradial artery Palmaz-Schatz coronary stent implantation: results of a single-center feasibility study. Am Heart J 130: 14-21.
- 4. Kedev S, Kalpak O, Dharma ST (2014) Complete transitioning to the radial approach for primary percutaneous coronary intervention: a real-world single-center registry of 1808 consecutive patients with acute ST-elevation myocardial infarction. J Invasive Cardiol 26(9): 475-8.
- Niedenfurhr MR, Vaquez T, Nearn I, Ferreira B, Parkin I, et al. (2001) Variations of the arterial pattern in the upper limb revisited : a morphological and statistical study, with a review of the literature. J Anatomy 199: 547-566.
- Lo TS, Nolan J, Fountzopoulos E, Behan M, Butler R, et al. (2009) Radial artery anomaly and its influence on transradial coronary procedure outcome. Heart 95: 410-415.
- 7. Yoo BS,Voon J, Ko JY (2005) Anatomical consideration for transradial coronary procedures: Arterial diameter, branchinganomaly and vessel tortuosity. Int J Cardio 101: 421-427.
- 8. Avdikos G, Karatasakis A, Tsoumeleas A, Lazaris E, Ziakas A, et al. (2017) Radial artery occlusion after transradial coronary catheterization. Cardiovasc Diagn Ther 7(3): 305-316.
- Peruga JP, Peruga JZ, Kasprzak JD, Kręcki R, Jankowski L, et al. (2015) Ultrasound evaluation of forearm arteries in patients undergoing percutaneous coronary intervention via radial artery access results of one year follow up. Cardiol Pol 73(7): 502-510.