Massive Lower Gastrointestinal Bleeding from Meckel's Diverticulum with Heterotopic Pancreas: Case Report and a Brief Review of the Literature

Xing Yang, Kejian Guo

Department of Pancreatic Surgery, First Affiliated Hospital of China Medical University.

Shenyang, Liaoning, China

ABSTRACT

Context Heterotopic pancreas is defined as pancreatic tissue found out of the pancreas proper with no vascular or anatomical connection. It is a rare clinical entity and can be found at any portion of the alimentary system. Case report We describe a case of Meckel's diverticulum with heterotopic pancreas who presented massive lower gastrointestinal bleeding. Conclusion Lower gastrointestinal bleeding due to Meckel's diverticulum with heterotopic pancreas is extremely difficult to make a definitive diagnosis preoperatively especially when it onsets rapidly.

INTRODUCTION

Heterotopic pancreas is defined as pancreatic tissue outside its usual location, and without vascular or anatomical continuity of pancreas proper. Other terms such as ectopic pancreas, accessory pancreas, aberrant pancreas, and pancreatic heterotopia have also been described in the literatures. The incidence of heterotopic pancreas is at 0.5-13.0% in autopsy studies [1]. It is a rare clinical entity and can be found in any site of the alimentary system. Mostly it is reported in the stomach, duodenum and jejunum; other organs include esophagus, terminal ileum, omentum, mesentery, spleen, liver, Meckel's diverticulum, colon, ampulla of Vater, gallbladder, urinary bladder, lung and lymph nodes [2, 3]. We report a case of Meckel's diverticulum with heterotopic pancreas who presented massive lower gastrointestinal bleeding.

CASE REPORT

A 23-year-old man was admitted to the First Affiliated Hospital of China Medical University with painless severe bloody stools for 6 hours accompanied by dizziness and asthenia. His medical and family records were unremarkable. He had no instance of nausea,

Received January 20th, 2013 – Accepted March 20th, 2013

Keywords Accessory pancreas [Supplementary Concept]; Choristoma; Hemorrhage; Meckel Diverticulum; Pancreas

 ${\bf Correspondence} \,\, {\bf Kejian} \,\, {\bf Guo}$

Department of Pancreatic Surgery; No.1 Affiliated Hospital of China Medical University; 155 Nanjing North Street, Heping District; Shenyang 110001, Liaoning; China

Phone: +86-139.9889.1909; Fax: +86-24.8328.3336

E-mail: medicroger@163.com

vomiting or fever. On the physical examination, there was no remarkable sign of pain or tenderness, and no mass could be palpated. Digital rectal examination was unremarkable. His hemoglobin level was 84 g/L (reference range: 120-160 g/L). Liver, renal functions, coagulation and platelet level were within normal range. The source of hemorrhage was not identified by upper gastroduodenoscopy. Bleeding required 8 units of blood infusion within 24 hours. ^{99m}Technetium pertechnetate scintigraphy, capsule endoscopy and angiography were not suggested due to the high risk for the unstable hemodynamics.

An emergency laparotomy was performed immediately. Intraoperative colonoscopy did not identify the source of bleeding. A Meckel's diverticulum was found about 60 cm proximal to the ileocecal valve on the antimesentery side. Consequently diverticulectomy was carried out. Gross examination of the specimen revealed a 1.0 cm diameter mass supplied by varicose vessels arising from the distal end of the diverticulum (Figures 1 and 2). There was an ulcer on the mucosal surface of the diverticulum. On dissection the cut surface was yellowish. Histological examination revealed the presence of pancreatic acini, ducts and islets of Langerhans (Figures 3 and 4). The patient was discharged uneventfully. At his 8-month follow-up, there was no evidence of recurrence.

DISCUSSION

Meckel's diverticulum is the vestigial remnant of yolkduct which acts as communicating tract between the embryonic yolk sac and its primitive mid-gut in the first few weeks of fetal life. Meckel's diverticulum is

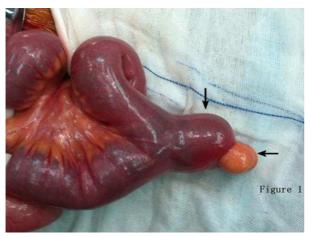

Figure 1. The mass (horizontal arrow) arised from the distal end of the diverticulum (vertical arrow).

the most common anomaly results from incomplete obliteration of the yolk- duct [4].

Hemorrhage is reported in the majority of Meckel's diverticulum in children but unusual in adult [5]. It is usually painless, which can be slow or even massive, manifesting as anemia or fresh bloody stools. The mechanism of hemorrhage is the ulceration caused by the acid or enzymes secreted from the ectopic digestive mucosa [4].

The etiology of heterotopic pancreatic tissue is still unclear, but it is believed to arise embryonically during rotation of the foregut and fusion of the dorsal and ventral pancreatic buds. Some parts are separated from it and develop into heterotopic pancreas in any portion of the alimentary system. Another best known theory is based on the pancreatic metaplasia of endodermal tissue [6].

Although heterotopic pancreas can be found in many sites throughout the body, it is usually reported in the upper gastrointestinal tract. Bleeding arising from Meckel's diverticulum with heterotopic pancreas is extremely rare described in the literatures. In our review, a retrospective research was performed for articles in the past 30 years with the keywords: choristoma, heterotopic pancreas, ectopic pancreas,

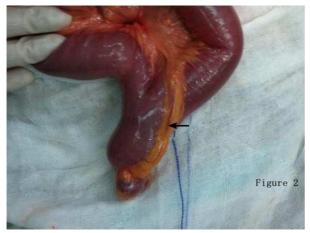

Figure 2. The mass was supplied by varicose vessel (arrow).

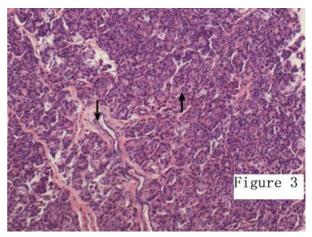

Figure 3. Histological section (H&E x100) revealed the presence of pancreatic acini (up arrow) and ducts (down arrow).

aberrant pancreas, pancreatic heterotopia, accessory pancreas, Meckel's diverticulum, hemorrhage and bleeding. Fifteen cases in English and three in Chinese were reported [7, 8, 9, 10, 11, 12, 13, 14, 15, 16, 17, 18, 19, 20, 21, 22, 23, 24]. Including our case, the study contained 11 males and 7 females (the gender of one case was not mentioned in one article [23]) between 2.5 to 73 years of age (mean equal to 33 years). Bloody stool was the main manifestation in 11 cases (57.9%), abdominal pain in 7 cases (36.8%), and one case was detected incidentally. All cases underwent laparotomy, and the diagnoses of heterotopic pancreas were confirmed based on the pathological examination. Heterotopic pancreas is usually asymptomatic unless the patient has intestinal obstruction, intussusception, inflammation or malignant change [4, 9]. The symptoms may be caused by the secretion of hormones and enzymes from the ectopic tissue. The symptoms may be caused by the inflammation, diverticulitis, ulceration and chemical irritation.

The typical endoscopic appearance is small well-circumscribed submucosal protrusion covered with normal mucosa, characterized as central umbilication which corresponds to the orifice of the duct. The characteristic endoscopic ultrasonographic features of

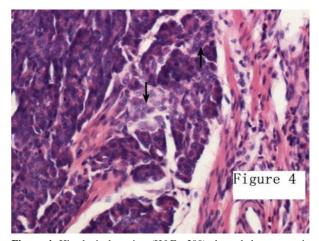

Figure 4. Histological section (H&E \times 200) showed the pancreatic acini (up arrow) and islet of Langerhans (down arrow).

ectopic pancreas include heterogeneous or mixed echogenicity, anechoic area and fourth-layer thickening which correspond to the presence of acini, duct and hypertrophy of the muscularis propria [25]. Biopsy from the surface often shows normal mucosa. The appearance of heterotopic pancreas on contrast computerized tomography is similar to pancreas proper [26]. The abdominal ultrasonography, X-ray and computerized tomography are not very specific. The routine gastroduodenoscopy and colonoscopy are limited for diagnosis of Meckel's diverticulum with heterotopic pancreas. 99mTechnetium pertechnetate scintigraphy has a high diagnostic accuracy to evaluate gastrointestinal bleeding caused by ectopic gastric mucosa, but it cannot be performed in emergency for the unstable hemodynamics [27]. Angiography can establish a definitive location of gastrointestinal hemorrhage with an accuracy ranging from 33% to 68%, when the amount of hemorrhage is more than 0.5 mL/min [28].

Despite the development of modern diagnostic methods, the definitive preoperative diagnosis still remains challenging. The definitive diagnosis is confirmed by pathological examination after resection. The Heinrich criteria are used to classify heterotypic pancreas: type 1 contains cells of exocrine glands, excretory ducts and islets of Langerhans; type 2 contains only excretory glands and excretory ducts; Type 3 contains only excretory ducts [29].

The differential diagnoses of heterotopic pancreas include gastrointestinal stromal tumor, adenomyoma, leiomyoma, lymphoma, gastrointestinal autonomic nerve tumor and carcinoid tumor.

Surgical resection and pathological examination have been required for the diagnosis for symptomatic Meckel's diverticulum. A definitive diagnosis of Meckel's diverticulum with heterotopic pancreas is extremely difficult to make preoperatively. The indication of surgical intervention for the asymptomatic case is still controversial [5]. Pancreatic adenocarcinoma arising in a Meckel's diverticulum has been described by Koh *et al.* [9]. To prevent later complications, malignant change and re-operation difficulties, surgical intervention might be chosen.

Tumor, Meckel's diverticulum, angiopathy and heterotopic pancreas are the major causes of small intestinal hemorrhage. Lower gastrointestinal bleeding from Meckel's diverticulum as a rare clinical entity in adult patient should be considered as an important differential diagnosis especially in the condition of massive painless hemorrhage.

Conflict of interest The authors have no potential conflict of interest

References

1. Song DE, Kwon Y, Kim KR, Oh ST, Kim JS. Adenocarcinoma arising in gastric heterotopic pancreas: a case report. J Korean Med Sci. 2004 Feb;19(1):145-8. [PMID 14966359]

- 2. Huang YC, Chen HM, Jan YY, Huang TL, Chen MF. Ectopic pancreas with gastric outlet obstruction: report of two cases and literature review. Chang Gung Med J 2002; 25:485-90. [PMID 12350037]
- 3. Neupert G, Appel P, Braun S, Tonus C. Heterotopic pancreas in the gallbladder. Diagnosis, therapy, and course of a rare developmental anomaly of the pancreas. Chirurg 2007; 78:261-4. [PMID 16775679]
- 4. Levy AD, Hobbs CM. From the archives of the AFIP. Meckel diverticulum: radiologic features with pathologic Correlation. Radiographics. 2004 Mar-Apr;24(2):565-87. [PMID 15026601]
- 5. Dumper J, Mackenzie S, Mitchell P, Sutherland F, Quan ML, Mew D. Complications of Meckel's diverticula in adults. Can J Surg. 2006 Oct;49(5):353-7. [PMID 17152574]
- 6. Biswas A, Husain EA, Feakins RM, Abraham AT. Heterotopic pancreas mimicking cholangiocarcinoma. Case report and literature review. JOP. 2007;8(1):28-34. [PMID 17228130]
- 7. Kitsuki H, Iwasaki K, Yoshitomi S, Matsuura Y, Natsuaki Y, Torisu M. An adult case of bleeding Meckel's diverticulum diagnosed by preoperative angiography. Surg Today. 1993;23(10):926-8. [PMID 8298239]
- 8. Xiao WD, Chen W, Yang H. Heterotopic pancreas within Meckel's diverticulum with obscure then massive gastrointestinal bleeding in a 12-year-old child: case report and review of the literature. J Int Med Res. 2009 May-Jun;37(3):967-72. [PMID 19589283]
- 9. Koh HC, Page B, Black C, Brown I, Ballantyne S, Galloway DJ. Ectopic pancreatic-type malignancy presenting in a Meckel's diverticulum: a case report and review of the literature. World J Surg Oncol. 2009;7:54. [PMID 19545406]
- 10. Kopacova M, Vykouril L, Vacek Z, Tycova V, Bartova J, Rejchrt S, et al. Inverted Meckel's diverticulum with ectopic pancreatic tissue as a source of severe gastrointestinal bleeding. J Gastrointest Surg. 2010 Mar;14(3):578-81. [PMID 19274480]
- 11. Yang JF, Sun LM, Wang XF, Dai N. Massive gastrointestinal bleeding from Meckel diverticulum with ectopic pancreatic tissue. Chin Med J (Engl). 2011 Feb;124(4):631-3. [PMID 21362295]
- 12. Song LA. Meckel's diverticulum with ectopic pancreatic tissue complicated massive low gastrointestinal bleeding. Acta Acad Med Nanjing (Chin) 1981; 1: 42-43.
- 13. Qing GX, Feng YR, Chen XC, Zhen SJ. Report of a case with massive bleeding due to ileum diverticulum with ectopic pancreatic tissue. J Hainan Med Coll (Chin) 1998; 4: 159.
- 14. Ding GS, Yang G. Report of a case with low gastrointestinal bleeding due to Meckel's diverticulum with ectopic pancreatic tissue. Pract Clin Med (Chin) 2004; 5: 35.
- 15. Thomas RA, Gibson S, Paul M, McDonald SW. Jejunal diverticulum with ectopic pancreatic mucosa: was it really a Meckel's diverticulum? Clin Anat. 2012 May;25(4):509-12. [PMID 22488999]
- 16. Zarand A, Bajtai A, Baranyai Z, Dede K, Jakab F. Inflammation of ectopic pancreatic tissue in a Meckel's diverticulum causing acute abdominal symptoms: a case report and review of the literature. Int J Surg Pathol. 2011 Jun;19(3):359-63. [PMID 19223375]
- 17. Baysoy G, Balamtekin N, Uslu N, Karavelioglu A, Talim B, Ozen H. Double heterotopic pancreas and Meckel's diverticulum in a child: do they have a common origin? Turk J Pediatr. 2010 May-Jun;52(3):336-8. [PMID 20718198]
- 18. Mandal S, Mandal AK. Heterotopic pancreas presenting as a tumour nodule along with perforation and peritonitis is rare: report of two cases. ANZ J Surg. 2008 Aug;78(8):725. [PMID 18796045]
- 19. Monedero MD, Ripolles T, Nicolau MJ, Martinez-Perez MJ. Pancreatic pseudotumor in Meckel diverticulum. Abdom Imaging. 2006 Nov-Dec;31(6):688-90. [PMID 16465569]
- 20. Cates JM, Williams TL, Suriawinata AA. Intraductal papillary mucinous adenoma that arises from pancreatic heterotopia within a meckel diverticulum. Arch Pathol Lab Med. 2005 Mar;129(3):e67-9. [PMID 15737052]

- 21. Parsons S, Chow CW. Heterotopic pancreas without exocrine elements in the Meckel's diverticulum of an insulin-dependant diabetic. Pathology. 2003 Feb;35(1):83-5. [PMID 12701693]
- 22. Mourra N, Tiret E, Caplin S, Gendre JP, Parc R, Flejou JF. Involvement of Meckel diverticulum in Crohn disease associated with pancreatic heterotopia. Arch Pathol Lab Med. 2003 Feb;127(2):E99-E100. [PMID 12562264]
- 23. Schier F, Sauerbrey A, Kosmehl H. A Meckel's diverticulum containing pancreatic tissue and nesidioblastosis in a patient with Beckwith-Wiedemann syndrome. Pediatr Surg Int. 2000;16(1-2):124-7. [PMID 10663860]
- 24. Taylor RH, Owen DA. Acute inflammation of pancreatic tissue in a Meckel's diverticulum. Can J Surg. 1982 Nov;25(6):656-7. [PMID 7139421]
- 25. Ryu DY, Kim GH, Park do Y, Lee BE, Cheong JH, Kim DU, et al. Endoscopic removal of gastric ectopic pancreas: an initial

- experience with endoscopic submucosal dissection. World J Gastroenterol. 2010 Sep 28;16(36):4589-93. [PMID 20857531]
- 26. Kim JY, Lee JM, Kim KW, Park HS, Choi JY, Kim SH, et al. Ectopic pancreas: CT findings with emphasis on differentiation from small gastrointestinal stromal tumor and leiomyoma. Radiology. 2009 Jul;252(1):92-100. [PMID 19561251]
- 27. Kiratli PO, Aksoy T, Bozkurt MF, Orhan D. Detection of ectopic gastric mucosa using 99mTc pertechnetate: review of the literature. Ann Nucl Med. 2009 Feb;23(2):97-105. [PMID 19225931]
- 28. Kitsuki H, Iwasaki K, Yoshitomi S, Matsuura Y, Natsuaki Y, Torisu M. An adult case of bleeding Meckel's diverticulum diagnosed by preoperative angiography. Surg Today. 1993;23(10):926-8. [PMID 8298239]
- 29. Heinrich H. Ein Beitrag zur Histologie des sogen akzessorischen Pankreas. Virchows Arch Path Anat Physiol. 1909;198:392–401