# **CASE REPORT**

# Malignant Insulinoma Arising from Intrasplenic Heterotopic Pancreas

Carmen M Hernández Cárdenas<sup>2</sup>, Ismael Domínguez<sup>1</sup>, Manuel Campuzano<sup>1</sup>, Paulina Bezaury<sup>5</sup>, María Iñiguez-Rodríguez<sup>5</sup>, Armando Gamboa-Domínguez<sup>4</sup>, Luis F Uscanga<sup>3</sup>

Departments of <sup>1</sup>Surgery, <sup>2</sup>Internal Medicine, <sup>3</sup>Gastroenterology, <sup>4</sup>Pathology and <sup>5</sup>Radiology, National Institute of Medical Sciences and Nutrition "Salvador Zubirán".

Tlalpan, México DF, Mexico

#### **ABSTRACT**

Context Heterotopic pancreas is defined as ectopic pancreatic tissue without vascular or anatomic continuity with the normal pancreas. The spleen is a rare site of origin. This case report describes a patient with a malignant insulinoma which originated from an intrasplenic heterotopic pancreas. Case report A 46-year-old man with three previous episodes of neuroglucopenic and adrenergic symptoms was referred to our hospital. A fasting test was performed and discontinued due to hypoglycemic symptoms. Preoperative studies failed to demonstrate any pancreatic lesions. However, a heterogeneous encapsulated tumor in the spleen was found on MRI. During surgery, only the splenic tumor was found, with neither vascular nor anatomical connections to the normal pancreas. Pathology reported a malignant insulinoma. Insulin and proinsulin were documented by immunohistochemistry. After one year of follow up, the patient is free of symptoms and no recurrent disease has been documented. Discussion Only seven cases of splenic heterotopic pancreas have been reported, six with cystic mucinous neoplasms. In addition, only one case of a malignant insulinoma arising from heterotopic pancreas has previously been described. This is the second case reported of an insulinoma arising from heterotopic pancreas and the first to originate from intrasplenic heterotopia.

## INTRODUCTION

Pancreatic neuroendocrine neoplasms are rare tumors with an annual incidence of 2-5 cases per million [1]. Insulinoma represents approximately 33 to 40% of all resected pancreatic neuroendocrine neoplasms and is the most frequent among the functional group. However, recently, it has been demonstrated that it is no longer the most frequent resected pancreatic neuroendocrine neoplasm, non-functional tumors being the most frequent [2, 3].

Most insulinomas are benign with only 5.8 to 8% demonstrating malignant behavior [4, 5]. Heterotopic pancreas incidence in reported autopsy series ranges from 0.55 to 13.7% [6]. They arise from the upper gastrointestinal tract (duodenum and stomach),

Received January 3<sup>rd</sup>, 2009 - Accepted February 23<sup>rd</sup>, 2009

Key words Insulinoma; Pancreas; Spleen

Correspondence Luis F Uscanga

Instituto Nacional de Ciencias Médicas y Nutrición "Salvador Zubirán", Vasco de Quiroga No. 15, Tlalpan 14000, México DF, México

Phone: +0152-(55)5487.0900 ext 2304.2310;

Fax: +0152-(55)5573.2184

E-mail: uscanga@quetzal.innsz.mx; barbercillo@hotmail.com

Document URL http://www.joplink.net/prev/200905/16.html

jejunum, liver, colon and lymph nodes. The spleen is a very rare site of origin [7, 8].

This case report describes a patient with a malignant insulinoma originating from an intrasplenic heterotopic pancreas.

#### **CASE REPORT**

We report the case of a 46-year-old man who was referred to our hospital for further evaluation after three episodes of neuroglucopenic and adrenergic symptoms. These episodes were characterized by dizziness, blurred vision, headache and confusion, improving after ingestion of simple carbohydrates. In addition, a low serum glucose level was documented in the last episode (less than 50 mg/dL; reference range: 65-103 mg/dL).

A fasting test was performed and discontinued at 9.5 hours due to hypoglycemic symptoms with a serum glucose level of 38 mg/dL, insulin 53  $\mu U/mL$  (reference range: 0-25  $\mu U/mL$ ), proinsulin greater than 200 pmol/L (reference range: 0-23.2 pmol/L) and C-peptide 4.4 ng/mL (reference range: 0.80-3.90 ng/mL). A CT scan, EUS, MRI and 185MBq SC- $^{99m}$ Tc scintigraphy failed to demonstrate any pancreatic lesion. However, a heterogeneous encapsulated tumor in the inferior splenic pole was found at MRI (Figure 1).

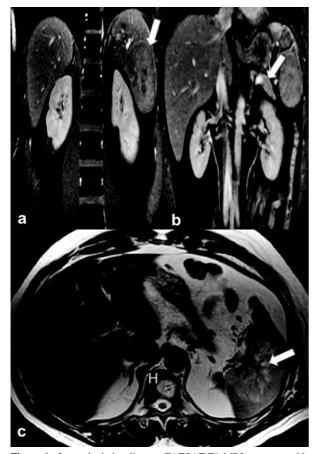

**Figure 1.** -Intrasplenic insulinoma. FATSAT T1-MRI sequence with gadolinium. Intrasplenic lesion (**a.** arrow). Distal pancreatic tail without neoplasic infiltration (**b.** arrow). Axial MRI intrasplenic lesion (**c.** arrow).

After negative screening tests for multiple endocrine neoplasia (MEN-1), surgery was performed. During the procedure, a well-encapsulated tumor in the inferior splenic pole and hilum was found. There were neither anatomical nor vascular connections to the normal pancreas.

Following the splenectomy, further intra-operative exploration of the entire pancreas was performed without finding any additional tumors.

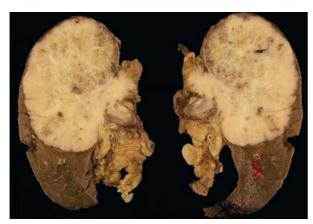

Figure 2. Macroscopic aspect of a intrasplenic neuroendocrine carcinoma with hilum invasion.

Macroscopic examination revealed a 7.6x4.4 cm white-colored nodular heterogeneous tumor with abundant adipose tissue in the splenic hilum where five lymph nodes were resected (Figure 2).

From the microscopic standpoint, perineural and vascular invasion were present in addition to three metastatic lymph nodes. His mitotic rate was 4 per 10 HRF and positive immunohistochemistry for insulin and proinsulin were documented. In this regard, the histological diagnosis was consistent with a malignant, moderately differentiated insulinoma arising from intrasplenic heterotopic pancreas (Figure 3).

The patient tolerated the surgical procedure without complications. After one year of follow-up, he is free of symptoms and no recurrent disease has been documented in follow-up laboratory and imaging tests (CT scan, MRI and scintigraphy).

### DISCUSSION

Heterotopic pancreas is defined as aberrant pancreatic tissue without vascular or anatomic continuity with the normal pancreas [8]. The splenic location of heterotopic pancreas has an incidence of 0.4 to 1% suggested by autopsy studies [6, 9]. They are usually small and subcapsular.

Up to now, seven cases of splenic heterotopic pancreas have been reported, six with cystic mucinous neoplasms present within them [7, 8, 10].

Hennings J *et al.* described the case of a 3 cm malignant insulinoma arising from heterotopic pancreas adjacent to the ligament of Treitz and separated from the pancreas. Following tumor resection, the patient recovered well and has been symptom-free [11].

There was controversy in our case that the insulinoma may have originated from the normal pancreatic tail and invaded the splenic hilum and inferior pole, as was the case of Wang H *et al.*, who reported a malignant non-functional endocrine neoplasm originating from the pancreatic tail with invasion to the spleen. During

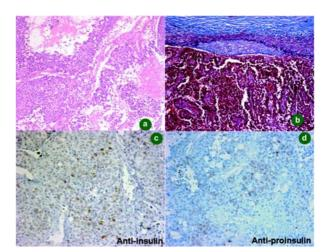

**Figure 3.** A moderately differentiated neuroendocrine carcinoma with *en masse* necrosis and atypical mitoses (**a.**). Tumor venous invasion is documented with Masson-Verhoeff's stains (**b.**), and insulin (**c.**) and proinsulin (**d.**) synthesis with immunohistochemistry.

resection, they found the pancreatic tail scarcely connected to the splenic blood vessels and penetrating into the red substance of the spleen. A distal pancreatectomy with splenectomy was performed in this case and, after two years of follow-up, the patient is free from recurrence and metastasis [12].

On the contrary, in our case, the tumor was surrounded by splenic tissue and, in concordance with the case reported by Hennings *et al.*, separated from the normal pancreas without vascular or anatomic continuity. To our knowledge, this is the second case reported of an insulinoma arising from heterotopic pancreas and the first originating from intrasplenic heterotopia.

Even though splenic heterotopic pancreas and malignant insulinoma are rare entities they must be kept in mind by specialized surgical teams interested in pancreatic neoplasm management. This also points out the importance of surgical treatment and intraoperative exploration in the context of a hormonal syndrome, despite failure to find any pancreatic lesion in preoperative imaging studies.

**Conflict of interest** The authors have no potential conflicts of interest

**Acknowledgments** Joakim Hennings M.D. for his helpful advice

#### References

- 1. Jensen RT. Pancreatic neuroendocrine tumors: overview of recent advances and diagnosis. J Gastrointest Surg 2006; 10:324-6. [PMID 16622982]
- 2. Vagefi PA, Razo O, Deshpande V, McGrath DJ, Lauwers GY, Thayer SP, et al. Evolving patterns in the detection and outcomes of pancreatic neuroendocrine neoplasms: the Massachusetts General

- Hospital experience from 1977 to 2005. Arch Surg 2007; 142:347-54. [PMID 17438169]
- 3. Alexakis N, Neoptolemos JP. Pancreatic neuroendocrine tumours. Best Pract Res Clin Gastroenterol 2008; 22:183-205. [PMID 18206821]
- 4. Service FJ, McMahon MM, O'Brien PC, Ballard DJ. Functioning insulinoma--incidence, recurrence, and long-term survival of patients: a 60-year study. Mayo Clin Proc 1991; 66:711-9. [PMID 1677058]
- 5. Nikfarjam M, Warshaw AL, Axelrod L, Deshpande V, Thayer SP, Ferrone CR, Fernández-del Castillo C. Improved contemporary surgical management of insulinomas: a 25-year experience at the Massachusetts General Hospital. Ann Surg 2008; 247:165-72. [PMID 18156937]
- 6. Dolan RV, ReMine WH, Dockerty MB. The fate of heterotopic pancreatic tissue. A study of 212 cases. Arch Surg 1974; 109:762-5. [PMID 4420439]
- 7. Nisar PJ, Zaitoun AM, Lobo DN, Rowlands BJ. Heterotopic pancreas in the spleen: malignant degeneration to mucinous cystadenocarcinoma. Eur J Gastroenterol Hepatol 2002; 14:793 -6. [PMID 12169992]
- 8. Elsayes KM, Narra VR, Lewis JS Jr, Abu El Abbas HA, Brown JJ. MRI of heterotopic pancreatic tissue in the spleen. AJR Am J Roentgenol 2005; 185:816-7. [PMID 16120942]
- 9. Barbosa JC, Dockerty M, Waugh JM. Pancreatic heterotopia. Review of the literature and reports of 41 authenticated surgical cases, of which 25 were clinically significant. Surg Gynecol Obstet 1946; 82:527-42.]
- 10. Satake K, Uchima K, Yamashita K, Yoshimoto T, Umeyama K. Pancreatic cystadenoma of the spleen. Am J Surg 1979; 137:670-2. [PMID 453461]
- 11. Hennings J, Garske U, Botling J, Hellman P. Malignant insulinoma in ectopic pancreatic tissue. Dig Surg 2005; 22:377-9. [PMID 16432300]
- 12. Wang HJ, Zhao ZW, Luo HF, Wang ZY. Malignant nonfunctioning islet cell tumor of the pancreas with intrasplenic growth: a case report. Hepatobiliary Pancreat Dis Int 2006; 5:471-3. [PMID 16911954]