Hydatid Disease of the Pancreas

Miguel Echenique-Elizondo, José Antonio Amondarain Arratíbel

Department of Surgery, Donostia Hospital. School of Medicine, Basque Country University.

San Sebastián, Spain

A 34 year old woman was treated for abdominal discomfort. A CT of the abdomen showed a cyst on the tail of the pancreas (Image 1). A diagnosis of a cystic neoplasm of the pancreas was made. She was operated on and a distal pancreatectomy and splenectomy were performed. A specimen revealed the presence of a hydatid cyst affecting the tail of the pancreas and splenic hylus (Image 2). Recovery was uneventful and she was discharged from hospital on the seventh postoperative day. No other locations of hydatid disease could be demonstrated on extensive studies. She is free of the disease after a 8 year follow-up.

Hydatid disease produced by *Echinococcus* granulosus remains an important sanitary problem in many regions of the world (countries bordering on the Mediterranean Sea, South America and Oceania) despite the large body of knowledge regarding parasitic

biology which has led to adequate sanitary preventive measures, and the introduction and widespread use of chemotherapeutic agents [1]. A variety of hydatid disease produced by Echinococcus multilocularis is also endemic in some specific areas (Bavaria, Alaska). First, the liver, and then the lung are the organs most commonly involved by parasitic growth as a unique site (primary form) or associated with other locations (associated form). A correct diagnosis is crucial in distinguishing it from other cystic processes and has important therapeutic and prognostic consequences. Moreover, current population flows and increased travel are the reasons why new cases of hydatid disease are being observed in areas in which there was no previous prevalence and where it can be considered a clinical rarity [2]. Atypical localization has been reported in a growing incidence ranging from 3.9 to 12.5%,

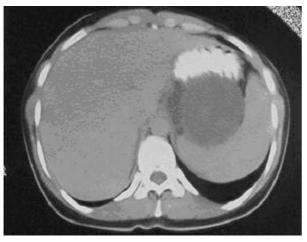

Image 1

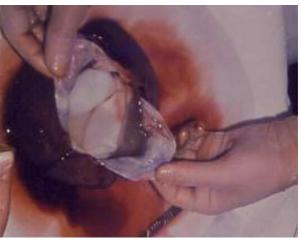

Image 2

according to registered series. The presence of hydatid disease must be considered for a correct management of the problem when considering cystic pathology.

Hydatid disease in the pancreas may be a disturbing diagnostic problem and must be distinguished from cystic neoplasms of pancreatic origin [3]. The pancreas may also be involved in inflammatory processes (acute pancreatitis) secondary to liver hydatid disease when intracystic debris is eliminated through the biliary tree.

Received November 28th, 2003 - Accepted December 2nd, 2003

Keywords Case Reports; Cysts; Echinococcosis; Neoplasms, Cystic, Mucinous, and Serous; Pancreas; Pancreatic Cyst; Pancreatic Neoplasms; Pancreatic Pseudocyst

Correspondence

Miguel Echenique-Elizondo Basque Country University School of Medicine Donostia Hospital Department of Surgery Paseo Dr. Begiristain, 105 20014 San Sebastián Spain

Phone: +34-943.017.319 Fax: +34-943.017.330

E-mail address: gepecelm@sc.ehu.es

References

- 1. W.H.O. Guidelines for treatment of cystic and alveolar echinococcosis in humans. Working Group on Echinococcosis. Bull World Health Organ 1996; 74:231-42. [PMID 8789923]
- 2. Ito A, Okamoto M, Ishiguro T, Ma L, Suzuki H, Yasui A, et al. Short report: An imported case of cystic echinococcosis in Japan diagnosed by imaging and serology with confirmation of Echinococcus granulosus-specific DNA sequences. Am J Trop Med Hyg 1998; 58:790-2. [PMID 9660465]
- 3. Van Nieuwkerk KJM, Veenstra J, Wassenaar RP, Blaauwgeers HLG. Pancreatitis causes by rupture of liver hydatid cyst. Eur J Gastroenterol Hepatol 1993; 5:563-5.