# Embolization for Insulinoma in Complicated Severe Obesity: Description of an Inoperable Case and Review of the Literature

# Chiara Mele<sup>1,3</sup>, Amelia Brunani<sup>2</sup>, Bruno Damascelli<sup>4</sup>, Vladimira Tichà<sup>5</sup>, Gianluca Aimaretti<sup>3</sup>, Massimo Scacchi<sup>1</sup>, Paolo Marzullo<sup>1,3</sup>

<sup>1</sup>Division of General Medicine and <sup>2</sup>Division of Rehabilitation Medicine. Istituto Auxologico Italiano, Ospedale S. Giuseppe, Piancavallo (VB), Italy

<sup>3</sup>Department of Translational Medicine, University of Piemonte Orientale, Novara, Italy

<sup>4</sup>Department of Interventional Radiology, EMO GVM Centro Cuore Columbus, Milan, Italy

<sup>5</sup>Radiology and Interventional Radiology Unit, ASST Santi Paolo e Carlo, San Carlo Borromeo Hospital, Milan, Italy

#### ABSTRACT

**Context** Insulinoma is a rare cause of obesity. In severely obese patients, high anesthesiological risk can prompt the use of local non-surgical ablative therapies. **Case report** A seventy-two-year old female patient was referred to our institution for morbid complicated obesity by insulinoma of the pancreas head, sized  $1.5 \times 1.7$  cm as assessed by computed tomography scan. Because the patient was considered inoperable due to progressively worsening comorbidities and was poorly responsive to diazoxide and other medical treatments, she was subjected to selective trans-catheter embolization. Due to partial disease control, the procedure was repeated, and led to shrinkage and partial necrosis of the tumor, followed by recovery of hypoglycemia. As a result, the patient lost 28 kg in bodyweight with marked reduction of abdominal adiposity, and achieved a significant clinical improvement. Four years post-procedure, mild recurrence of insulinoma-related symptoms was documented and diazoxide was restarted with full symptom response. At present, after 10-year follow-up, the patient is stable and the residual disease remains well controlled. Analysis of Literature suggests that selective trans-catheter embolization is a feasible, safe and repeatable procedure in patients who are elderly or poor candidate to surgery or if they refuse surgery, when harbouring single, well-defined, localized insulinoma. **Conclusion** Considering its positive outcomes, non-surgical ablation of symptomatic insulinomas is a feasible, safe and beneficial alternative to surgery in selected patients.

# INTRODUCTION

Insulinomas are the most common functioning pancreatic neuroendocrine tumor (pNET) and account for 20-30% of cases [1]. Most insulinomas are sporadic and develop as benign, solitary intrapancreatic lesions, while ectopic and aggressive forms are extremely rare

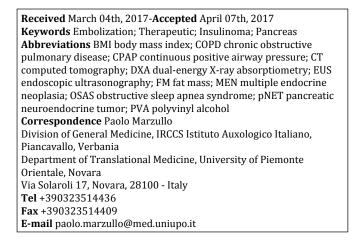

[2, 3]. The overall clinical hallmark of insulinoma is the Whipple's triad, which typically includes glucoseresponsive hypoglycaemia with neuroglycopenia [4]. Cognitive dysfunction can be as severe as to trigger seizures, unconsciousness, coma or even permanent brain damage, or simulate a cerebrovascular event [4]. Because snacking helps insulinoma-bearing patients to compensate for recurrent hypoglycaemia, a potential consequence of insulinoma is bodyweight accrual. This affects up to 40% of patients, and often mimics the clinical course of the metabolic syndrome [5, 6, 7].

Upon insulinoma localization, surgery by enucleation or distal pancreasectomy represents the therapeutic mainstay in nearly 98% of cases; yet postsurgical complications can occur in 16-43% of patients, particularly if abdominally obese [2, 8, 9]. Medical alternatives, such as diazoxide, calcium channel blockers, hydrochlorothiazide and somatostatin analogues, are available for those who are inoperable, show persistent postsurgical disease, or necessitate clinical improvement prior to undergoing surgery [10]. Unresponsiveness to medical therapies or adverse events usually prompt to explore alternative therapies for insulinoma. However, evidence on feasibility and usefulness of non-surgical ablative interventions is sparse. This case report illustrates the multifold therapeutic approach for an elderly obese patient with insulinoma, in whom control of disease symptoms was achieved by selective embolization. In addition, we have summarized currently available literature on the safety and usefulness of non-surgical ablative approaches in insulinoma-bearing patients.

## **CLINICAL PRESENTATION**

In March 2007, a 72-year old woman was referred to Istituto Auxologico Italiano, Verbania, Italy, for complicated diet-resistant obesity. Her clinical record was noticeable for arterial hypertension, treated since 1997 with calcium channel blocker, obstructive sleep apnea syndrome (OSAS) treated since 2004 with continuous positive airway pressure (CPAP) ventilotherapy, mild depression well controlled with benzodiazepines. She reported two fullterm pregnancies and physiological menopause at the age of 52 years. In 1996, she had started complaining of episodic dizziness and hyperidrosis responsive to sugary snacks. In 1999, she was diagnosed with a transient ischemic attack. Narratively, in that occasion, her blood glucose on admission was 9 mg/dl. In 2005, the patient was referred to an endocrine centre to perform a diagnostic workup. She underwent a prolonged fasting test, which was stopped after 16 hours because of symptomatic hypoglycaemia accompanied by inappropriately high insulin and c-peptide levels. Sulfonylurea metabolites screening was negative. Abdominal CT scan visualized a single lesion located in the pancreas head, while radiolabelled octreotide scintigraphy showed no uptake. Consistent with the diagnosis of insulinoma and because of high anesthesiological risk, she was discharged on diazoxide therapy, progressively increased up to 800 mg daily.

On admission to our clinic, the patient referred that she had withdrawn diazoxide therapy because of lack of efficacy. She appeared fatigued and suffered from oxygen desaturation. BMI was 50.3 kg/m<sup>2</sup> with abdominal obesity, and trunk fat mass (FM) by dual-energy X-ray absorptiometry (DXA) was 46.7% of total trunk. A fasting test was interrupted after 6 hours for hypoglycemia. There was no report of other endocrine disorders. A summary of clinical data is shown in Table 1. Echocardiography showed left ventricular hypertrophy with abnormal diastolic filling, left atrial enlargement, pulmonary hypertension (45 mmHg), mild mitral and aortic regurgitation. Pulmonary function tests indicated chronic obstructive pulmonary disease (COPD). Ultrasonography (Figure 1) and CT scan (Figure 2a) showed a solitary hypervascularized, well-defined, homogenous 1.5 by 1.7 cm large lesion with arterial enhancement located in the head of the pancreas. close to the medial wall of the duodenum and the main pancreatic duct. No nodal involvement was visible (Figure 2b).

Because of her overall poor medical conditions and unresponsiveness to short-term s.c. octreotide treatment, the patient was referred to the Istituto Nazionale Tumori in Milan for trans-catheter arterial embolization of the pancreatic tumor in May 2007. During the procedure, performed by experienced dedicated radiologists (BD and VT), arteriography via right femoral approach of the celiac trunk and the gastroduodenal artery showed in the late arterial phase a hypervascular mass in the pancreas head (Figure 3a). After selective microcatheterization of the gastroduodenal artery, tumor embolization was performed using blood flow exclusively to direct 2 ml of tris-acryl gelatine-coated 40 µm microspheres diluted with contrast material and saline solution, which were slowly injected in portions until stasis of blood flow in the tumor was obtained (Figure 3b). The procedure was well tolerated with the exception of transient pain and abdominal discomfort associated with hyperamylasaemia and a mild increase in lipase levels, which subsided spontaneously within two weeks. CT scan at 6 months post-embolization showed a partly necrotic tumor, and the patient remained

**Table 1.** Summary of anthropometric and biochemical data relating to pre-treatment and post-treatment period and during the last follow up evaluation.

Parameters	Before embolization - 2007	After embolization - 2009	Last follow up - 2017
Weight (kg)	119.4	82.5	104
Height (cm)	154	154	154
BMI (kg/m²)	50.3	34.8	43.8
Waist (cm)	138	116	123
Hip (cm)	125	120	123
WHR	1.1	0.96	1
FM (%)	52.3	47.4	48.2
FFM (kg)	57.1	46.5	53.9
REE (kcal/24 hour)	1575	1428	na
Fasting Glucose (mg/dL)	49	67	78
Fasting Insulin (mU/L)	40.5	6.7	18.1

BMI body mass index; FFM free fat mass; FM fat mass; REE resting energy expenditure; WHR Waist-to-hip ratio

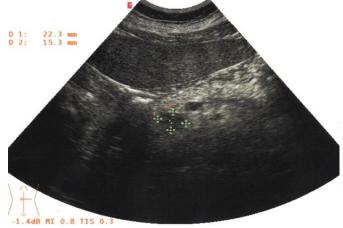

**Figure 1.** Insulinoma on pre-treatment abdomen ultrasonography: the pancreatic lesion appeared as a hypoechoic circular lesion.

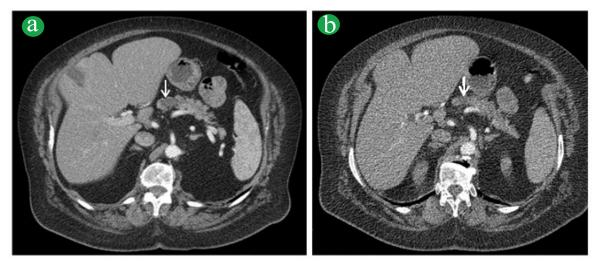

**Figure 2.** Abdominal CT. **(a)**. Insulinoma on pre-treatment CT (arrow): the pancreatic lesion was 1.5 cm × 1.7 cm large. **(b)**. Insulinoma on post-treatment CT: the pancreatic lesion appeared markedly reduced in size with necrotic behaviour.

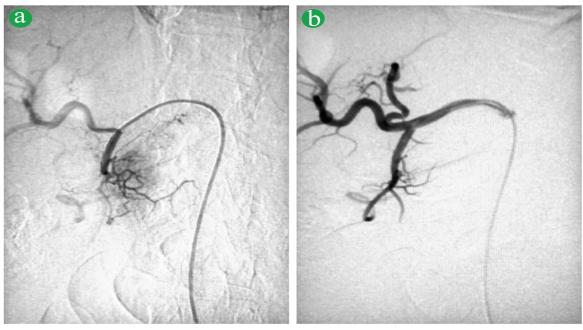

Figure 3. Angiogram of gastroduodenal artery. (a). In the late arterial phase the insulinoma appears as hypervasculated mass. (b). Angiogram 5 min after embolization demonstrates the insulinoma completely devascularized.

free of endocrine symptoms for 8 month. Due to residual tumor activity with mild symptom recurrence, she underwent repeat embolization in June 2008 without complications, which led to full biochemical and clinical control of the disease (Table 1). As a result, she lost a significant 28 kg in bodyweight with marked reduction of abdominal adiposity (trunk FM, 36.5%), and achieved significant improvements in echocardiography, oxygen saturation and pulmonary function tests. CT at 6 months post-embolization documented a marked reduction of the insulinoma size, which appeared as a hypovascular partly necrotic mass (Figure 2b) and remained unaltered for the following years. In 2012, however, recurrence of mild insulinoma-related symptoms led us to restart diazoxide therapy (up to 200 mg/die) with complete symptom control. Despite the lack of biochemical or clinical signs of multiple endocrine neoplasia (MEN), in 2014, due to the detection of isolated hypogonadotropinemia, the patient underwent pituitary MRI, which revealed the presence of a microadenoma. No abnormalities in the secretion of the other anterior pituitary hormones were disclosed. Genetic analysis performed on MEN1 and CDKN1B genes encoding menin and p-27(Kip1) respectively, ruled out mutations linked to MEN 1. Up to now, the patient undergoes regular yearly follow-ups at our centre, and residual disease remains biochemically well controlled on diazoxide therapy.

#### DISCUSSION

This case describes an inoperable insulinoma-bearing elderly patient with multiple comorbidities from severe obesity, who could achieve control of her life-threatening disease by undergoing selective trans-catheter embolization of the lesion.

Despite the predominant benign nature of insulinomas in >90% of cases, uncontrolled insulin hypersecretion causes

hypoglycaemia and leads to compensatory carbohydraterich overfeeding. Diagnostic delay may trigger obesity [6] and thus prompt severe complications, which significantly increase cardiometabolic risk [11, 12]. In the case herein reported, abdominal obesity and progressive onset of arterial hypertension, hypertrophic cardiomyopathy with valve disease, pulmonary hypertension, and ventilatory disorders with OSAS were leading features, suggestive of an unfavorable clinical outcome and high anesthesiological risk [12].

According to the European Neuroendocrine Tumor Society guidelines [13], the use of ablative therapy (ethanol injection or radiofrequency) can be successfully used in patients with localized insulinoma who are not candidate to surgery. These procedures can use endoscopic or percutaneous approach, and be assisted by endoscopic ultrasonography (EUS) or CT guidance. Trans-catheter embolization is an alternative approach which has been reportedly used so far in 5 cases. A summary of available literature on these ablative approaches is provided in Table 2. In 1982, Moore et al. described the case of a young patient who underwent surgical resection of an insulinoma with a recurrence one year later, treated with embolization using microfibrillar collagen [14]. Ten years later, Uflacker et al. reported embolization with small polyvinyl alcohol (PVA) particles in 2 cases of insulinoma patients [15]. In 2008, Rott et al. described the case of an elderly woman with a symptomatic insulinoma who refused surgery and was treated using trisacryl gelatin microspheres as a definitive treatment [16]. The last case was reported by Peppa et al., who described a young patient with MEN 1 and recurrent insulinoma, considered inoperable due to tumor adhesions to large blood vessels and prior repeated surgeries. The patient was treated by repeated embolization using spherical polyvinyl alcohol particles, resulting in shrinkage of the tumor and improvement in the frequency and severity of the hypoglycaemic episodes [17]. Compared to these previous reports, our case patient is characterized by high degree of adiposity, increasing severity of systemic complications, and long follow-up duration.

The lack of comparative data among the different ablative techniques reviewed herein (Table 2) does not allow to discriminate which procedure achieves the best outcome for this rare disease. Indeed, our choice of trans-arterial embolization depended on the extensive operators' experience and the high degree of abdominal adiposity of our patient. In fact, alternative methods such as EUS-guided ethanol injection, could have been difficult to perform with precision in this case and ethanol injection is not free of complications due to the scarce control of its diffusion. Because islet cells are surrounded by a rich blood supply and receive about 10-15% of the pancreatic blood flow, this case seems to confirm that insulinoma is a suitable target for transcatheter embolization, alternative to surgical treatment in insulinoma-bearing patients with advanced age, severe obesity, comorbidities and with increased risk for postoperative complications. High-quality microcatheters and precisely applicable embolization materials minimize the risk of severe or long-term complication [16]. Transcatheter embolization for insulinomas is also favoured by minimal invasiveness,

<b>Table 2.</b> Summary of the main case reports related to minimally invasive therapeutic procedures of benign insulinomas.	

Therapeutic Procedure	Author	N° of cases	Age	Gender	Tumor Size (mm)	Location of Tumor	Rationale for foregoing resection	Comorbidities	N° of treatments	Post-procedure complications	Follow up (months)	Recurrence	Time of Recurrence (months)									
	Moore [14]							None	1	- Low-back pain												
		1	38	F	20	Head	Surgical failure			- Nausea	11	No	-									
										- ↑ in liver enzyme values												
			56	М	18	Head	Refusal of surgery	Obesity	2	- Abdominal pain	18	No										
	Uflacker [15]	2	50	141						- Hyperamylasaemia												
			49	М	20	Body	Emergency	Not specified	1	None	40	No	-									
	Rott [16]					Head	Refusal of surgery	Not specified	1	- Abdominal pain	12	No										
		1	84	F	14					- Mild pancreatitis			-									
Embolization										- Transitory mild diabetes												
	Peppa [17]				30	Peripancreatic	Recurrence			Abdominal pain	12	Yes										
		1	30	М			after total pancreasectomy	MEN 1	1				12									
		1														paneleaseecomy	- Morbid abdominal obesity		- Abdominal pain			
				2 F	17		Presence of	- Cardiopulmonary problems														
	Our case		72			Head	significant	(hypertensive	2		108	Yes	48									
							comorbidities	cardiomyopathy, OSAs, COPD,		- Mild pancreatitis												
								pulmonary														
								hypertension)														

	Jürgensen [18]	1	78	F	13	Body	Refusal of surgery		1	- Abdominal pain - Mild acute pancreatitis	34	No	-
	Deprez [19]	1	78	F	20	Head	Presence of significant comorbidities	- Arterial hypertension - Severe aortic stenosis - Overweight	1	- Mild pancreatitis - Ulcer of the duodenal wall	24	No	-
	Vleggaar [20]	1	82	F	9.5	Body	High risk of complication	Heart failure	1	None	6	No	-
			67	М	11	Head	Refusal of surgery	Not specified	1	None	16	No	-
			72	F	17	Head	Refusal of surgery	- Thyroid cancer - COPD	3	None	13	Yes	13
			60	М	14	Head	Refusal of surgery	Not specified	1	- Fluid collection - Pseudocyst	35	No	-
			82	М	23	Tail	Presence of significant comorbidities	Not specified	2	None	13	Yes	13
	Levy [21]	8	80	F	21	Body	Presence of significant comorbidities	Not specified	2	None	12	No	-
			57	F	9	Head	Refusal of surgery	Not specified	2	None	38	Yes	38
			34	М	16	Head	Multiple previous abdominal operations	MEN 1	2	None	5	No	-
			79	F	15	Head	Intraoperative bleeding during attempted	Not specified	1	- Pancreatitis - Pseudocyst	7	No	
Ethanol Ablation	Lee [22]	1	26	F	17 (multiple lesions)	Head, body, tail	resection	MEN 1	1	None	12	No	
			48	F	10	Head	Elective	Not specified	1	None	6	No	-
			56	F	5.4	Head	Elective	Not specified	1	None	4	No	-
	Qin [23]	4	56	М	11.8	Junction of head and body	Elective	Not specified	1	None	5	No	-
			66	F	10	Body	Elective	Not specified	1	None	2	No	
							Presence of significant comorbidities		2 (n=1)	N/A	17.3 (mean)		
	Yang [24]	4	59 (mean age)	N/A	N/A	N/A	Surgical failure	N/A	1 (n=3)		(range, 2-30)	1	N/A
							Refusal of surgery						
			99	М	9	Head	Age	Not specified	1	None	Not specified	No	-
	Paik [25]	3	20	М	11	Head	Not specified	Not specified	1	None	Not specified	No	-
			32	М	14	Head	Surgical failure	Not specified	2	Abdominal pain	6	No	-
	Trikudanathan [26]	1	66	М	14	Head	Presence of significant comorbidities	- Decompensated heart failure - Atrial fibrillation - Asthma and COPD - Post-traumatic stress disorder	1	None	1.5	No	-

								- Obesity		None			
	Limmer [27]	1	80	F	15	Tail	High surgical risk	<ul> <li>Arterial</li> <li>hypertension</li> <li>Ischemic</li> <li>cardiomiopathy</li> <li>Cholecystolithiasis</li> <li>Epilepsy and meningeoma</li> </ul>	1		7	No	-
								- Breast cancer					
								- Obesity		Transitory diabetes			
Radiofrequency Ablation	Procházka [28]	1	75	F	17	Body Uncinate	Presence of significant comorbidities Presence of significant comorbidities	- Arterial hypertension - Chronic ischemic heart disease	1		3	No	-
				F				- Liver steatosis					
								- Anxiodepressive syndrome					
	Waung [29]	1	70					- Atrial fibrillation	3	None	10	No	
	Wuung [29]	1						- COPD	5		10	NO	
			42	М	14	Body	Risk associated with poor cardiac status	- Chronic pancreatitis - Cardiomiopathy	1	None	12	No	-
	Lakhtakia [30]	3	41	М	17	Genu	Risk associated with obesity	- Morbid obesity	1	None	12	No	-
			52	М	22 (multiple lesions)	Head, body, tail	Concern over major surgery	Not specified	1	None	12	No	-
								- Non-small cell lung cancer		None			
Donauto							Presence of	- Atrial fibrillation					
Percutaneous Microwave Ablation	Chen [31]	1	60	М	32	Neck	significant comorbidities and limited life	- COPD and OSA	1		3	No	-
							expectancy	- Morbid obesity					
								- Prior pulmonary embolism					

COPD chronic obstructive pulmonary disease; MEN 1 multiple endocrine neoplasia type 1; OSA obstructive sleep apnea

repeatability, limited hospital stay, and lower risk of postprocedural complications as compared to surgical treatment, including abdominal pain, mild pancreatitis and transitory mild diabetes [14, 15, 16, 17]. Although transcatheter embolization carries the risk of conventional angiography plus the complication of inadvertent embolization of nontargeted structures, these adverse effects can be avoided by obtaining a super selective arterial approach to the tumor area and performing embolization with permanent particles under fluoroscopic and angiographic control. In our patient, only a mild transiently elevation of amylase and lipase was observed, which subsided spontaneously within 2 weeks.

Our 10-yr experience with this patient suggests that trans-catheter embolization was able to induce partial tumor necrosis, contributing to control hypoglycaemic symptoms and consequently improved intractable obesity and its comorbidities.

Considering such positive outcomes and based on literature data [14, 15, 16, 17, 18, 19, 20, 21, 22, 23, 24, 25, 26, 27, 28, 29, 30, 31, 32, 33], we are inclined to suggest that non-

surgical ablation of symptomatic insulinomas is a feasible, safe and repeatable procedure in patients who are elderly or poor candidate to surgery or if they refuse surgery, when harbouring single, well-defined, localized insulinoma.

## Funding

This research did not receive any specific grant from any funding agency in the public, commercial or not-forprofit sector.

# **Declaration of Interest**

The authors declare that there is no conflict of interest that could be perceived as prejudicing the impartiality of the research reported.

# **Conflict of Interest**

The authors have declared that no competing interests exist.

#### References

1. Service FJ, McMahon MM, O'Brien PC, Ballard DJ. Functioning insulinoma – incidence, recurrence, and long-term survival of patients: a 60-year study. Mayo Clin Proc 1991; 66:711-9. [PMID: 1677058]

2. Grant CS. Insulinoma. Best Pract Res Clin Gastroenterol 2005; 19:783-98. [PMID: 16253900]

3. Mehrabi A, Fischer L, Hafezi M, Dirlewanger A, Grenacher L, Diener MK, et al. A systematic review of localization, surgical treatment options, and outcome of insulinoma. Pancreas 2014; 43:675-86. [PMID: 24921202]

4. Pourmotabbed G, Kitabchi AE. Hypoglycemia. Obstet Gynecol Clin North Am 2001; 28:383-400. [PMID: 11430183]

5. Dizon AM, Kowalyk S, Hoogwerf BJ. Neuroglycopenic and other symptoms in patients with insulinomas. Am J Med 1999; 106:307-10. [PMID: 10190379]

6. Goldin SB, Aston J, Wahi MM. Sporadically occurring functional pancreatic endocrine tumors: review of recent literature. Curr Opin Oncol 2008; 20:25-33. [PMID: 18043253]

7. Inadera H, Ito S, Ishikawa Y, Shinomiya M, Shirai K, Saito Y, et al. Visceral fat deposition is seen in patients with insulinoma. Diabetologia 1993; 36:91. [PMID: 8436261]

8. Arnold R, Rinke A, Anlauf M. Persistent hyperinsulinemic hypoglycaemia (PHH) in adults: insulinoma and nesidioblastosis. In: Modlin IM, Oberg K, editors. A century of advances in neuroendocrine tumor biology and treatment. Felsenstein CCCP; 2007:76-85.

9. Solcia E, Capella C, Kloppel G. Tumors of the pancreas. AFIP Atlas of tumor pathology, third series, fascicle 20. Armed Forces Institute of pathology, Washington DC; 1997.

10. Tucker ON, Crotty PL, Conlon KC. The management of insulinoma. Br J Surg 2006; 93:264-75. [PMID: 16498592]

11. Calle EE, Thun MJ, Petrelli JM, Rodriguez C, Heath CW. Body-mass index and mortality in a prospective cohort of U.S. adults. N Engl J Med 1999; 341:1097-105. [PMID: 10511607]

12. Lotia S, Bellamy MC. Anaesthesia and morbid obesity. Continuing Education in Anaesthesia, Critical Care & Pain; 2008.

13. Falconi M, Eriksson B, Kaltsas G, Bartsch DK, Capdevila J, Caplin M, et al. Vienna consensus conference participants. Enets consensus guidelines update for the management of patients with functional pancreatic neuroendocrine tumors and non-functional pancreatic neuroendocrine tumors. Neuroendocrinology 2016; 103:153-71. [PMID: 26742109]

14. Moore TJ, Peterson LM, Harrington DP, Smith RJ. Successful arterial embolization of an insulinoma. JAMA 1982; 248:1353-5. [PMID: 6287050]

15. Uflacker R. Arterial embolization as definitive treatment for benign insulinoma of the pancreas. J Vasc Interv Radiol 1992; 3:639-44. [PMID: 1446125]

16. Rott G, Biggemann M, Pfohl M. Embolization of an insulinoma of the pancreas with trisacryl gelatin microspheres as definitive treatment. Cardiovasc Intervent Radiol 2008; 31:659-62. [PMID: 17922161]

17. Peppa M, Brountzos E, Economopoulos N, Boutati E, Pikounis V, Patapis P, et al. Embolization as an alternative treatment of insulinoma in a patient with multiple endocrine neoplasia type 1 syndrome. Cardiovasc Intervent Radiol 2009; 32:807-11. [PMID: 19184198]

18. Jürgensen C, Schuppan D, Neser F, Ernstberger J, Junghans U, Stölzel U. EUS-guided alcohol ablation of an insulinoma. Gastrointest Endosc 2006; 63:1059-62. [PMID: 16733126]

19. Deprez PH, Claessens A, Borbath I, Gigot JF, Maiter D. Successful endoscopic ultrasound-guided ethanol ablation of a sporadic insulinoma. Acta Gastroenterol Belg 2008; 71:333-7. [PMID: 19198582]

20. Vleggaar FP, Bij de Vaate EA, Valk GD, Leguit RJ, Siersema PD. Endoscopic ultrasound-guided ethanol ablation of a symptomatic sporadic insulinoma. Endoscopy 2011; 43:E328-9. [PMID: 22020710]

21. Levy MJ, Thompson GB, Topazian MD, Callstrom MR, Grant CS, Vella A. US-guided ethanol ablation of insulinomas: a new treatment option. Gastrointest Endosc 2012; 75:200-6. [PMID: 22078104]

22. Lee MJ, Jung CH, Jang JE, Hwang JY, Park DH, Park TS, et al. Successful endoscopic ultrasound-guided ethanol ablation of multiple insulinomas accompanied with multiple endocrine neoplasia type 1. Intern Med J 2013; 43:948-50. [PMID: 23919339]

23. Qin SY, Lu XP, Jiang HX. EUS-guided ethanol ablation of insulinomas: case series and literature review. Medicine (Baltimore) 2014; 93:e85. [PMID: 25255024]

24. Yang D, Inabnet WB, Sarpel U, DiMaio CJ. EUS-guided ethanol ablation of symptomatic pancreatic insulinomas. Gastrointest Endosc 2015; 82:1127. [PMID: 26232361]

25. Paik WH, Seo DW, Dhir V, Wang HP. Safety and efficacy of EUS-guided ethanol ablation for treating small solid pancreatic neoplasm. Medicine (Baltimore) 2016; 95:e2538. [PMID: 26825894]

26. Trikudanathan G, Mallery SJ, Amateau SK. Successful endoscopic ultrasound-guided alcohol ablation of sporadic insulinoma using threedimensional targeting (with Video). Clin Endosc 2016; 49:399-401. [PMID: 27000426]

27. Limmer S, Huppert PE, Juette V, Lenhart A, Welte M, Wietholtz H. Radiofrequency ablation of solitary pancreatic insulinoma in a patient with episodes of severe hypoglycemia. Eur J Gastroenterol Hepatol 2009; 21:1097-101. [PMID: 19685572]

28. Procházka V, Hlavsa J, Andrašina T, Starý K, Muckova K, Kala Z, et al. Laparoscopic radiofrequency ablation of functioning pancreatic insulinoma: video case report. Surg Laparosc Endosc Percutan Tech 2012; 22:e312-5. [PMID: 23047416]

29. Waung JA, Todd JF, Keane MG, Pereira SP. Successful management of a sporadic pancreatic insulinoma by endoscopic ultrasoundguided radiofrequency ablation. Endoscopy 2016; 48 Suppl 1:E144-5. [PMID: 27081874]

30. Lakhtakia S, Ramchandani M, Galasso D, Gupta R, Venugopal S, Kalpala R, et al. EUS-guided radiofrequency ablation for management of pancreatic insulinoma by using a novel needle electrode (with videos). Gastrointest Endosc 2016; 83:234-9. [PMID: 26394384]

31. Chen OT, Dojki FK, Weber SM, Hinshaw JL. Percutaneous microwave ablation of an insulinoma in a patient with refractory symptomatic hypoglycemia. J Gastrointest Surg 2015; 19:1378-81. [PMID: 25941027]

32. Horton KM, Hruban RH, Yeo C, Fishman EK. Multi-detector row CT of pancreatic islet cell tumors. Radiographics 2006; 26:453-64. [PMID: 16549609]

33. Muscatiello N, Salcuni A, Macarini L, Cignarelli M, Prencipe S, Di Maso M, et al. Treatment of a pancreatic endocrine tumor by ethanol injection guided by endoscopic ultrasound. Endoscopy 2008; 40 Suppl 2:E258-9. [PMID: 19090457]