# Diagnosis of a Metastatic Phyllodes Tumor of the Pancreas using EUS-FNA

Tiing Leong Ang<sup>1</sup>, Victor Weng Leong Ng<sup>2</sup>, Kwong Ming Fock<sup>1</sup>, Eng Kiong Teo<sup>1</sup>, Chee Keong Chong<sup>3</sup>

<sup>1</sup>Division of Gastroenterology, Department of Medicine; <sup>2</sup>Department of Laboratory Medicine; <sup>3</sup>Department of Surgery, Changi General Hospital. Singapore, Singapore

## **ABSTRACT**

Context Phyllodes tumors are rare fibro-epithelial lesions which make up less than 1% of all breast neoplasms. After curative surgery, distant metastases may occur without local recurrence; the typical sites of the metastases being the lungs and the bones. Endoscopic ultrasound (EUS) and EUS-guided fine needle aspiration (EUS-FNA) has emerged as the leading modalities for the evaluation of pancreatic masses. Until now, there have been no published reports on the use of EUS-FNA to diagnose recurrent phyllodes tumors metastatic to the pancreas.

Case report A 55-year-old female was hospitalized for the problem of painless obstructive jaundice due to a pancreatic head mass causing biliary obstruction. She had a past history of a left breast phyllodes tumor treated with mastectomy. The diagnostic dilemma was whether this was a case of primary pancreatic cancer or a recurrent phyllodes tumor presenting as a pancreatic metastasis. EUS-FNA of the mass was performed and it revealed a metastatic phyllodes tumor. The patient was treated with palliative biliary stenting and was referred for palliative chemotherapy.

**Conclusion** This is the first report of a recurrent phyllodes tumor metastatic to the

pancreas diagnosed using EUS-FNA. It highlights the utility of EUS-FNA in characterizing the nature of pancreatic head masses.

## **INTRODUCTION**

Phyllodes tumors are rare fibro-epithelial lesions which make up less than 1% of all breast neoplasms [1]. After curative surgery, distant metastases may occur without local recurrence; the typical sites of the metastases being the lungs and the bones. Until now, only 2 case reports have been published concerning the rare occurrence of a phyllodes tumor metastasizing to the pancreas [2, 3]. In both instances, histological confirmation was obtained after surgical resection. Endoscopic ultrasound (EUS) and EUS-guided fine needle aspiration (EUS-FNA) have emerged as the leading modalities for the evaluation of pancreatic masses, both for primary for pancreatic tumors and suspected metastases [4, 5]. We believe this to be the first report of the use of EUS-FNA for the diagnosis of a recurrent phyllodes tumor metastatic to the pancreas.

## **CASE REPORT**

A 55-year-old female was hospitalized for the problem of painless obstructive jaundice. She

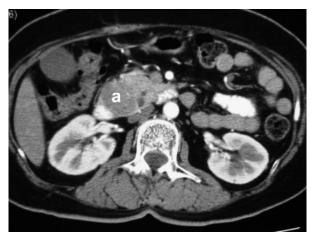

Figure 1. Pancreatic head mass (a) seen on CT.

had a history of left breast phyllodes tumor treated with mastectomy 3 years earlier. On examination, she was afebrile but deeply jaundiced and cachectic. Courvoisier's sign was positive. Total serum bilirubin was 205 µmol/L (reference range: 3-24 µmol/L) and alkaline phosphatase was 480 U/L (reference 32-103 range: U/L). Contrast-enhanced computer tomography showed dilatation due to a hypodense lesion in the pancreatic head (Figure 1). The diagnostic dilemma was whether this was a case of primary pancreatic cancer or a recurrent phyllodes tumor presenting as pancreatic metastasis, which is very rare. She underwent linear echoendoscope EUS a (GFUC160P, Olympus, Tokyo, Japan) and it revealed an isolated hypodense pancreatic mass measuring 2.8x2.9 cm, with proximal

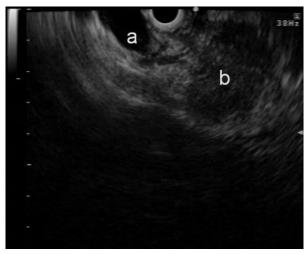

**Figure 2.** EUS showing a dilated common bile duct (a) due to a pancreatic head mass (b).

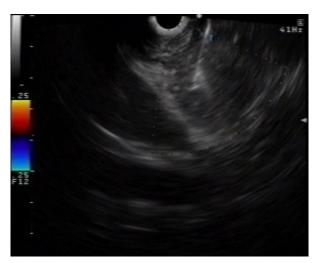

Figure 3. EUS-FNA of a pancreatic head mass.

biliary dilatation (Figure 2). EUS-FNA (Figure 3) was performed using a 22-gauge needle (1-22 Echotip®; Wilson-Cook Medical, Winston-Salem, NC, USA) and a diagnosis of metastatic phyllodes tumor was made (Figure 4). The patient was treated with palliative biliary stenting and was referred for palliative chemotherapy.

#### **DISCUSSION**

Phyllodes tumors are very rare fibroepithelial breast neoplasms which exhibit a spectrum of clinical behavior ranging from benign tumors which may be indistinguishable from fibroadenomas and which may cured by local surgery to aggressive malignant tumors which have a propensity for rapid growth and

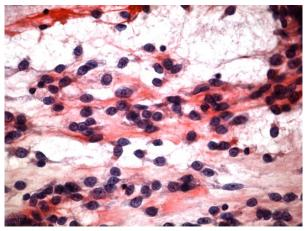

**Figure 4.** Cytological confirmation of a recurrent phyllodes tumor. There are many stromal cells showing cytological atypia, having nuclear enlargement, irregular chromatin and an irregular nuclear membrane.

metastatic spread [1]. Local recurrence rates have been reported to range from 8% [6] to 40% [7] while recurrence with distant metastases has been reported to occur in up to 21% of cases [8]. Most recurrences with distant metastases occur without evidence of local recurrence [9]. The most common sites of metastases are the lungs and the bones, although there have also been rare reports of metastases to the duodenum [10], the brain [11] and the pancreas [2, 3]. In the rare instances of metastases to the pancreas reported in the literature, histological confirmation of phyllodes tumors was obtained after surgical resection.

In the context of an isolated pancreatic head mass with biliary obstruction, the diagnostic concern would be whether the mass was benign or malignant and, if malignant, whether it represented primary pancreatic cancer or a metastasis to the pancreas. This is of prognostic significance, because primary pancreatic head cancer may be potentially resectable whereas the prognosis of tumors metastatic to the pancreas is usually dismal. In the case of metastatic phyllodes tumors in particular, no long term survival has been reported [1].

EUS and EUS-FNA have emerged as the leading modality for the evaluation of pancreatic masses. The utility of EUS in the evaluation of pancreatic metastases was first evaluated by Fritscher-Ravens et al. in a single centre study in Germany [4]. One hundred and fourteen consecutive patients with focal pancreatic masses detected on CT underwent EUS-FNA. Carcinomas were identified in 68 cases, 56 of pancreatic origin and 12 from distant primary tumors. The echo-texture was heterogeneous hypoechoic in all cases and resembled that of the primary tumors. Six of the 12 patients with metastatic disease had a prior diagnosis of cancer (breast: 3; renal cell: 2; salivary gland: 1). Six patients without a prior diagnosis of cancer had metastases from renal cell. colonic, ovarian, and esophageal carcinomas; one metastasis was from an unknown primary tumor and another was

from a malignant lymphoma. The authors concluded that pancreatic metastasis was an important cause of focal pancreatic lesions, but the EUS features were not diagnostic and EUS-FNA was required to reach a cytological diagnosis. In a multicenter study from the United States, DeWitt et al. analyzed 24 patients with pancreatic metastases who underwent EUS-FNA [5]. Diagnoses included metastases from primary kidney (n=10), skin (n=6), lung (n=4), colon (n=2), liver (n=1), and stomach (n=1) cancer. Compared with primary cancer, pancreatic metastases were significantly more likely to have well-defined margins. No statistically significant differences between the two populations were noted for tumor size, echogenicity, consistency, location, or lesion number.

It is frequently impossible to differentiate between primary pancreatic cancer and a metastasis to the pancreas based solely on clinical or radiological features. This is the first report of a recurrent phyllodes tumor metastatic to the pancreas diagnosed by EUS-FNA. It highlights the utility and importance of EUS-FNA in characterizing the nature of pancreatic head masses in order to guide treatment options.

Received October 11<sup>th</sup>, 2006 - Accepted November 4<sup>th</sup>, 2006

**Keywords** Endosonography; Neoplasm Metastasis; Phyllodes Tumor

### Correspondence

Tiing Leong Ang
Division of Gastroenterology
Department of Medicine
Changi General Hospital
2 Simei Street 3
Singapore 529889
Phone: 165, 6850, 3558

Phone: +65-6850.3558 Fax: +65-6781.6202

E-mail: tiing\_leong\_ang@cgh.com.sg

Document URL: http://www.joplink.net/prev/200701/05.html

#### References

- 1. Parker SJ, Harries SA. Phyllodes tumours. Postgrad Med J 2001; 77:428-35. [PMID 11423590]
- 2. Yu PC, Lin YC, Chen HM, Chen MF. Malignant phyllodes tumor of the breast metastasizing to the pancreas: case report. Chang Gung Med J 2000; 23:503-7. [PMID 11039254]
- 3. Wolfson P, Rybak BJ, Kim U. Cystosarcoma phyllodes metastatic to the pancreas. Am J Gastroenterol 1978; 70:184-7. [PMID 213968]
- 4. Fritscher-Ravens A, Sriram PV, Krause C, Atay Z, Jaeckle S, Thonke F, et al. Detection of pancreatic metastases by EUS-guided fine-needle aspiration. Gastrointest Endosc 2001; 53:65-70. [PMID 11154491]
- 5. DeWitt J, Jowell P, Leblanc J, McHenry L, McGreevy K, Cramer H, et al. EUS-guided FNA of pancreatic metastases: a multicenter experience. Gastrointest Endosc 2005; 61:689-96. [PMID 15855973]
- 6. Contarini O, Urdaneta LF, Hagan W, Stephenson SE Jr. Cystosarcoma phylloides of the breast: a new

- therapeutic proposal. Am Surg 1982; 48:157-66. [PMID 6282155]
- 7. Hines JR, Murad TM, Beal JM. Prognostic indicators in cystosarcoma phylloides. Am J Surg 1987; 153:276-80. [PMID 3030151]
- 8. Cohn-Cedermark G, Rutqvist LE, Rosendahl I, Silfversward C. Prognostic factors in cystosarcoma phyllodes. A clinicopathologic study of 77 patients. Cancer 1991; 68:2017-22. [PMID 1655234]
- 9. Palmer ML, De Risi DC, Pelikan A, Patel J, Nemoto T, Rosner D, Dao TL. Treatment options and recurrence potential for cystosarcoma phyllodes. Surg Gynecol Obstet 1990; 170:193-6. [PMID 2154867]
- 10. Asoglu O, Karanlik H, Barbaros U, Yanar H, Kapran Y, Kecer M, Parlak M. Malignant phyllodes tumor metastatic to the duodenum. World J Gastroenterol 2006; 12:1649-51. [PMID 16570365]
- 11. Hlavin ML, Kaminski HJ, Cohen M, Abdul-Karim FW, Ganz E. Central nervous system complications of cystosarcoma phyllodes. Cancer 1993; 72:126-30. [PMID 8389663]