iMedPubJournals www.imedpub.com

DOI: 10.36648/2471-8165.6.1.87

# Large Clitoridal Inclusion Cyst Following Female Genital Mutilation/Cutting - A Case Report

### **Abstract**

Introduction: Epithelial inclusion cyst is a common type of cutaneous cyst that results from implantation of epidermal elements in the dermis and can occur throughout the body. It is often seen in the perineum and posterior vaginal wall, and lined by stratified squamous epithelium. This desquamates and produces secretions to form a cystic mass. This is called clitoridal inclusion cyst when it involves the clitoris. It is usually a complication of female genital mutilation/ cutting.

Case presentation: She was a 27-year-old young woman, who presented to the gynaecological clinic with a 15-year history of progressive swelling in her perineum. She was circumcised at the age of 10 years. She had surgical excision under anaesthesia, and was discharged home in good health condition.

**Conclusion:** Evaluation of clitoridal inclusion cyst requires careful assessment by a good history, detailed physical examination and necessary imaging modality, as this will help to rule out differential diagnosis and manage the patient better.

**Keywords:** Clitoridal inclusion cyst; Female genital mutilation/cutting; Surgical excision

# Orisabinone IB and Oriji PC\*

Department of Obstetrics and Gynaecology, Federal Medical Centre, Yenagoa, Bayelsa State, Nigeria

\*Corresponding author: Dr. Oriji PC

Department of Obstetrics and Gynaecology, Federal Medical Centre, Yenagoa, Bayelsa State, Nigeria.

Tel: +234 803 067 7372

Citation: Orisabinone IB, Oriji PC (2020) Clitoridal Inclusion Cyst Following Female Genital Mutilation/Cutting - A Case Report.
Gynecol Obstet Case Rep Vol.6No.1:6

Received: February 06, 2020; Accepted: March 02, 2020; Published: March 09, 2020

# Introduction

Epithelial inclusion cyst is a common type of cutaneous cyst that results from implantation of epidermal elements in the dermis and can occur throughout the body [1]. It is often seen in the perineum and posterior vaginal wall, and lined by stratified squamous epithelium [2]. This is called clitoridal inclusion cyst when it involves the clitoris. It is common in Nigeria and other parts of Africa, Middle East and Asia [3-5] due to the prevailing cultural practices in these environments. Clitoridal inclusion cyst accounts for 5.7% of gynaecological cases in Benin, South-South Nigeria [6] and 4% in Eastern Sudan [7]. Clitoridal inclusion cyst usually occurs as a result of female genital mutilation/cutting [8,9] trauma, or infection [1]

# **Case Report**

She was a 27-year-old woman, who presented to the gynaecological clinic with a 15-year history of progressives welling in her perineum. Fifteen years prior to presentation, a swelling was noticed at the anterior aspect of the vulva. This swelling was initially small but had gradually and progressively increased in

size. The swelling had not bothered her until 10 months prior to presentation as the size increased significantly, with recurrent ulceration. There was no associated, pain, discharge, bleeding or itching. Her external genitalia were normal before circumcision at the age of 10 years. There was no swelling in any other part of the body, acne, deepening of voice or abnormal hair distribution. She attained menarche at the age of 16 years, and menstruated for 5 days in a regular cycle of 28 days. There was no history of dysmenorrhea, menorrhagia or abnormal vaginal discharge. She had not attained coitarche.

Physical examination revealed a healthy-looking young woman, not pale, afebrile, anicteric, not dehydrated no pedal oedema and no peripheral lymphadenopathy. The pulse rate was 78 beats/min, and the blood pressure was 110/60 mmHg. The liver and spleen were not palpably enlarged and her kidneys were not ballotable. Perineal examination revealed a 12 cm by 8 cm cystic, mobile, non-tender, rounded, well-circumscribed mass in the peri-clitoral area (**Figure 1**). The labia minora, majora, urethral orifice, vaginal orifice, and hymen were normal. There was no bleeding or discharge.

Digital rectal examination revealed good perineal hygiene, normal sphincteric tone, freely mobile rectal mucosal, normal sized uterus, with no palpable adnexal mass. Examining finger was stained with normal stool. Pelvic ultrasound scan reported a normal-sized uterus. Both adnexae were free and the pouch of Douglas was empty. The clitoris was enlarged with thickened wall and cystic space within it suggestive of fluid collection. Other tissues were normal.

She was counselled on her condition, the possible cause and management of the condition. A written informed consent was obtained for surgical excision under anaesthesia. Theatre was booked for the procedure. Anaesthesia was administered and patient was placed in lithotomy position. After routine cleaning and draping, and insertion of size 16 Foley's urethral catheter, the surrounding skin of the clitoral cyst was infiltrated with adrenaline to reduce blood loss. A circumferential incision was made around the base of the cyst and deepened to the fascial plane of the cyst wall. Figure 2 shows the procedure in progress. Bleeding points were secured using mosquito artery forceps and ligated with chromic 3/0 catgut. By blunt and sharp dissections, the cyst was freed from the surrounding skin and subcutaneous tissue. It was also freed from its attachment at the base, and bleeding vessels were ligated with 3/0 chromic catgut. The dead space was obliterated using 3/0 chromic catgut. The redundant skin was then excised and the skin closed with interrupted stitches of 3/0 chromic catgut (Figure 3). The operation was well tolerated. Blood loss was minimal. The cyst (Figure 4) was sent for histological examination. She had analgesics and prophylactic antibiotics. She recovered from anaesthesia, and her immediate postoperative condition was satisfactory. Foley's urethral catheter was left in situ for 24 hours to prevent urinary retention from pain. There was no dysuria, urinary retention and frequency. She was discharged home on the second post- operative day, and was given a two-week followup appointment to the gynaecological clinic.

Histopathologic evaluation reported a cyst lined by stratified

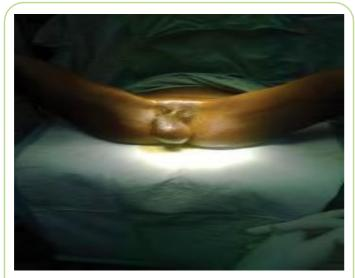

Figure 1 Clitoridal epidermal

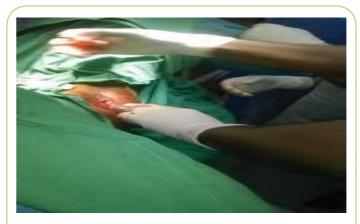

Figure 2 During the

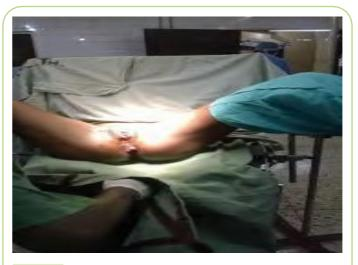

Figure 3 After

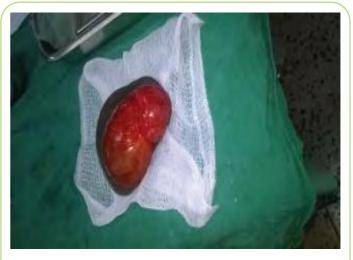

Figure 4 The excised

squamous epithelium. The cavity contained keratinous debris. The wall showed numerous congested vascular channels. These corresponded to epidermal inclusion cyst. There was no evidence of malignancy.

### **Discussion**

They commonly present as a complication of infantile or early childhood circumcision [3,7,10] as occurred in the case presented, or as late complication of female circumcision [11,12]. Associated complications depend on the severity of the mutilation [13]. Some of these complications are immediate while others may manifest years after the mutilation [13]. Clitoridal inclusion cyst rarely occurs in females in the absence of a previous history of circumcision [14]. However, there have been reports of spontaneous occurrence of clitoridal inclusion cyst without any declared previous female genital mutilation [15,16].

The commoner pathophysiology of clitoridal inclusion cyst is the invagination of the epithelial islands of cells during the time of healing at the site of the excised clitoris. Application of herbal substances after operation and infections also contribute to the formation of the cysts [4,12]. This implanted skin fragments which contain active sebaceous glands result in cyst formation from accumulated sebaceous secretions. This condition is usually asymptomatic; pain may be as a result of complication. They may become inflamed or secondarily infected and ulcerated if it is large in size. Rarely, malignancies, including basal cell carcinoma, Bowen disease, squamous cell carcinoma, and mycosis fungoides, have developed within epidermoid cysts.

Differential diagnosis of clitoridal inclusion cyst include Gartner's duct cyst, cyst of the canal of Nuck and cyst of Skene's glands, true hermaphroditism, adrenal hyperplasia, clitoral, ovarian, and adrenal neoplasms, stromal hyperthecosis, polycystic ovarian

syndrome, and exogenous androgen exposure [1,17]. With a detailed history and good clinical examination, the diagnosis of clitoridal inclusion cyst is most times correct. In the patient presented, the diagnosis was based on the history of a painless central mass, completely replacing the clitoris, history of circumcision and the absence of the cyst prior to circumcision. The history of absence of the cyst at birth and prior to circumcision as well as the histology report which revealed a cyst wall lined by stratified squamous keratinized epithelium confirmed the diagnosis. Pelvic ultrasound scan is done occasionally to rule out differential diagnoses.

The treatment of choice in this condition is surgical with enucleation of the cyst and its capsule or marsupialization [1-2,11] However, great care must be taken not to traumatize the urethral orifice and the surrounding vulvae tissues. Sometimes haemorrhage may be a complication [11] hence care was taken to identify bleeding points at the bed of the cyst and were ligated while the flap of redundant tissue left was trimmed off and the wound closed with obliteration of dead space. Though surgery in clitoridal inclusion cyst is mainly for cosmetic reasons, cases of divorce resulting from coital difficulties due to the large cyst have been reported [17].

### Conclusion

Evaluation of clitoridal inclusion cyst requires careful assessment by a good history, detailed physical examination and necessary imaging modality, as this will help to rule out differential diagnosis and manage the patient better.

### References

- Hughes JW, Guess MK, Hittelman A, Yip S, Astle J, et al. (2013)Clitoral Epidermoid cyst presenting as pseudoclitoromegaly of pregnancy. Am J Perinatol Rep. 3(1): 57-62.
- Young WC, Shakya R, Sanders BT, Lind J (2013) Clitoral inclusion cyst: A complication to Type 1 Female Genital Mutilation. J Obstet Gynaecol 24(1): 98-99.
- 3 Badejo OA (1983) Complication of circumcision: The Ife experience, Nig Med pract 5: 103-106.
- 4 Dine MA, Lindmask G (1991) A hospital study of the complication of circumcision. Tropical Doctor 5: 146-148.
- 5 Diejomaoh FME, Faal MKB, Ajabor LN (1982) Paediatric and adolescent gynaecological disorders seen at the University of Benin Teaching Hospital, Benin City. Trop J Obstet Gynaecol 5: 57-61.
- 6 Osifo OD (2010) Post genital mutilation giant clitoral epidermoid inclusion cyst in Benin City, Nigeria. J Peadiatr Adolesc Gynaecol 23(6): 336-340.
- 7 Kroll Gl, Miller L (2000) Vulvar epithelial inclusion cyst as a late complication of childhood female radiational genital surgery. Am J Obstet Gynaecol 183(2): 509-510.
- 8 Ibrahim LA, Opeyemi AS, Ekine AA (2013) Knowledge, attitude and practice of female genital mutilation among doctors and nurses in Bayelsa State, Niger-Delta of Nigeria. Int J Med Biomed Res 2(1): 40-47.
- 9 Bjalkande O, Grant DS, Berggren V, Bathija H, Almroth L (2013)

- Female genital mutilation in Sierra Leone: Forms, reliability of reported status, and accuracy of related demographic and health survey questions. Obstet Gynecol Int.
- 10 Asante A, Omurtag K, Roberts C (2010) Epidermal inclusion cyst of the clitoris 30 years after female genital mutilation. Fertil Steril 94(3): 1097.e1-3.
- 11 Rouzi AA, Sindi O, Radhan BF, Ba'aqeel H (2001) Epidermal clitoral inclusion cyst after type I female genital mutilation. Am J Obstet Gynaecol 185(3): 569-571.
- 12 Sule ST (1997) Female genital mutilation: The enormity of the problem. Nig J Med 6(2): 54-56.
- 13 Oriji PC, Allagoa DO, Omietimi JE, Tekenah ES, Njoku C (2020) Clitoral retention cyst following female genital mutilation/cutting: A case report. Yen Med J 2(1): 183-185.
- 14 Anderson-Mueller BE, Laudenschlager MD, Hansen KA (2009) Epidermoid cyst of the clitoris: an unusual cause of clitoromegaly in a patient without history of previous female circumcision. J Pediatr Adolesc Gynaecol 22(5): e130-132.
- 15 Al-Ojaimi EA, Abdullai MM (2013) Giant epidermoid inclusion cyst of the clitoris mimicking clitoromegaly. J low Genit Tract Dis 17(1): 58-60.
- 16 Lamber B (2011) Epidermoid cyst of the clitoris: A case report. J low Genit Tract Dis 15(2): 161-162.
- 17 Linck D, Hayes MF (2002) Clitoral cyst as a cause of ambiguous genitalia. Obstet Gynecol 99: 963-966.