# An Appraisal of Current Guidelines for Managing Malignancy in Pancreatic Intraductal Papillary Mucinous Neoplasm

Kazuki Takakura<sup>1</sup>, Yuichi Torisu<sup>1</sup>, Yuji Kinoshita<sup>1</sup>, Yoichi Tomita<sup>1</sup>, Masanori Nakano<sup>1</sup>, Tsunekazu Oikawa<sup>1</sup>, Shintaro Tsukinaga<sup>2</sup>, Kazuki Sumiyama<sup>2</sup>, Guido Eibl<sup>3</sup>, Masayuki Saruta<sup>1</sup>

<sup>1</sup>Division of Gastroenterology and Hepatology, Department of Internal Medicine, <sup>2</sup>Department of Endoscopy, The Jikei University School of Medicine, Tokyo, Japan <sup>3</sup>Department of Surgery, David Geffen School of Medicine, University of California at Los Angeles, USA

#### ABSTRACT

Pancreatic intraductal papillary mucinous neoplasm was originally regarded as a benign mucinous cystic tumor but certainly has a marked malignant potential. With the array of high-resolution imaging modalities that are now available, more frequent incidental asymptomatic intraductal papillary mucinous neoplasm patients can be diagnosed. Until now, our clinicians have been managing intraductal papillary mucinous neoplasm patients can be diagnosed. Until now, our clinicians have been managing intraductal papillary mucinous neoplasm patients by referring to the international consensus guidelines which have been revised twice or American Gastroenterological Association guidelines. The aim of this review is to reassess the current guidelines for the management of malignancy in intraductal papillary mucinous neoplasm. Furthermore, we specifically discuss the problems to be solved for establishing more refined guideline for the early detection, risk stratification and better management of pancreatic cancer in intraductal papillary mucinous neoplasm patients.

# **INTRODUCTION**

Intraductal papillary mucinous neoplasm (IPMN) of the pancreas is characterized by rich mucus production and various degrees of dysplasia and is considered to be a premalignant lesion. Although pancreatic adenocarcinoma (PDAC) in IPMN grows significantly slower and is less invasive than ordinary PDAC [1], the incidence of PDAC in patients with IPMN is higher than that of the general population. By the time PDAC is discovered in patients with IPMN, it has frequently progressed to an unresectable advanced stage [2, 3, 4, 5]. Although IPMN was originally regarded as a benign mucinous cystic tumor, it has marked malignant potential to become an invasive carcinoma in all three types of macroscopic morphologies, including main duct type (MD-IPMN), branch duct type (BD-IPMN) and mixed type [6]. According to previous data, the mean frequency of malignancy in MD-IPMN is approximately 60-100%, whereas in BD-IPMN, it is approximately 25% [7, 8]. The progression time to the invasive stage of MD-IPMN is estimated to be within the range of 5 to 7 years, although the accurate rate of cell transition from benign to malignant

Received June 24th, 2018 – Accepted July 28th, 2018 **Keywords** Endosonography; Guideline; Pancreatic Neoplasms **Abbreviations** EUS endoscopic ultrasonography; IPMN intraductal papillary mucinous neoplasm; PDAC pancreatic adenocarcinoma **Correspondence** Kazuki Takakura Division of Gastroenterology and Hepatology Department of Internal Medicine, The Jikei University School of Medicine 3-25-8, Nishi-Shimbashi, Minato-ku, Tokyo 105-8461, Japan **Phone** +81-3-3433-1111 **Fax** +81-3-3435-0569 **E-mail** ktakakura@jikei.ac.jp is still unclarified [7]. With the array of available highresolution imaging modalities, more frequent incidental asymptomatic IPMN patients can be diagnosed when studies are performed for unrelated targets [9]. Taken together, the accurate diagnosis, early detection and risk stratification of cancerous lesions from IPMN, especially BD-IPMN due to the difficulty of diagnosis, that present with worrisome features by some imaging modalities is critical for subsequent definitive surgery.

#### **Current Guidelines for Managing IPMN of the Pancreas**

The first international guidelines for the management of IPMN of the pancreas, known as the Sendai criteria, were established in 2006 [6] and advocated surgical resection if one high-risk feature was identified: cyst size > 3 cm, dilated main pancreatic duct (MPD) > 10 mm, and/ or the presence of an associated solid component to the cysts. If any of these criteria were met, then they were recommended for endoscopic ultrasonography (EUS), as described by the subsequent Fukuoka criteria in 2012 [7]. Further minor revisions of international guidelines for the management of IPMN of the pancreas was published in 2017 to specify notably in the surveillance of BD-IPMN and mural nodule size in BD-IPMN [10]. According to the revised guidelines, the occurrence of over 5 mm mural nodules are presently regarded as the most striking factor for predicting malignancy in IPMN (Figure 1). However, the proposed 6-month interval of surveillance in the revised guidelines is still questionable because of the lost window of opportunity for diagnosing PDAC while the IPMN patient is still in the curable stage [11, 12]. In addition, the guidelines published from the American

Gastroenterological Association (AGA) in 2015 referred to IPMN by using a Grading of Recommendations Assessment Development and Evaluation (GRADE) framework and recommended EUS for cysts with at least two high-risk characteristics as mentioned above (Figure 2) [13]. According to these guidelines, cystic lesions with at least two high-risk features justified further investigation by EUS, whereas other cases should be followed by less-invasive magnetic resonance imaging (MRI). Nevertheless, it is also a fact that there are several reports showing the limitations of EUS in terms of their negative predictive value and the failure to identify several different high-risk lesions [14, 15]. From the above, Sahar et al. suggested that AGA guidelines are prone to be under-diagnosis of pre-malignant lesions and to be over-diagnosis of benign lesions [15]. Recently, a notable, evidence-based guidelines on pancreatic cystic neoplasms (PCN) was published for the improvement of the management of PCN including IPMN from the European Study Group on Cystic Tumours of the Pancreas [16].

## Comparison of Available Diagnostic Modalities for Predicting Malignancy in IPMN

Until now, several cross-sectional abdominal imaging modalities have been commonly used such as ultrasonography (US), computed tomography (CT), MRI, endoscopic retrograde cholangiopancreatography (ERCP) and EUS for the detection and comparative study of cancerous lesions in IPMN. Although an increasing amount of studies have reported a predominance of EUS in relation to the other available imaging modalities [17, 18, 19], a study demonstrated that the detectability by contrastenhanced CT, contrast-enhanced MRI and EUS were equivalent for predicting malignancy in IPMN [20]. Others studies showed that MRI was a better diagnostic tool than EUS for differentiating malignant from benign IPMN [21] and that a higher specificity was possible with multidetector CT scans than with contrast EUS for predicting malignancy (100% and 80%, respectively) [22]. Thus, we think that the assessment of morphologic characteristics of IPMN using the current diagnostic modalities is still controversial for the prediction of malignancy.

With the advantage of high spatial and contrast resolution, EUS is considered the most trusted imaging modality for evaluating pancreatic cystic diseases. Allowing for the visualization of the internal structures, including mural nodules, EUS most reliably allows for the identification of malignancy in IPMN [19, 23, 24]. In reference to the guidelines and several previous studies, it is a certainty that the presence of mural nodules is one of the most crucial factors for predicting malignancy [7, 14, 25, 26, 27, 28]. One report showed a marked 43% decrease in the ability to detect PDAC in IPMN using CT and MRI after successful detection with EUS. It indicates the important role of EUS in the early detection of PDAC despite the distinctive weakness of observer dependency, especially by using contrast-enhanced harmonic EUS [29].

We agree that the cytological assessment of pancreatic juice obtained from ERCP or pancreatic sample from EUS-guided fine-needle aspiration (EUS-FNA) should undoubtedly be the gold standard examination for the diagnosis of malignancy in IPMN. However, in this paper, we simply focused on the efficacy of imaging diagnostic modalities, such as EUS, and the disadvantages of these approaches in revealing disorders, such as acute pancreatitis, bleeding, needle track seeding of malignant cells, the operator-dependency and the relatively low sensitivity of 10-50% [30, 31, 32]. In addition, we made a comparative review of the specific differences between the international guidelines and AGA guidelines for the management of IPMN.

# Advocated Problems for Current Guidelines with Respect to IPMN Management

"High risk stigmata" related with IPMN ✓ Enhancing mural nodule ≥ 5 mm Yes No I Enhancing mural nodule < 5 mm</p> Surgical 'Worrisome features" related with IPMN Increased serum level of CA19-9 resection ✓ Cyst growth rate ≥ 5 mm/2 years Yes Yes No ÷ No EUS The size of largest cyst 1. Mural nodule 2. MPD involvement 3. Malignant positive cytology Inconclusive <1cm 2~3cm 1~2cm >3cm EUS/MRI CT/MRI CT/MRI EUS every 2 years every 1 year up to 1 year every 3-6 months

✓ : newly added indexes in the most recent guidelines

Figure 1. Algorithm of revised international guidelines for BD-IPMN in 2017.

The timing of the follow-up surveillance depends on the morphological changes of IPMN; however, the selection of the imaging modalities and the interval duration of

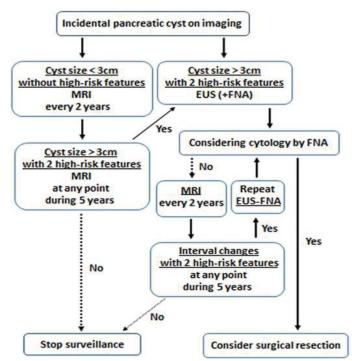

Figure 2. Algorithm of the American Gastroenterological Association (AGA) guidelines for BD-IPMN in 2015.

the surveillance are differently indicated in the current guidelines.

First, the Sendai criteria recommend surgical resection of the majority of BD-IPMN with cyst sizes larger than 3 cm, even without mural nodules, atypia in cyst, or the presence of symptoms, whereas conservative management was proposed for asymptomatic, small (less than 3 cm) BD-IPMN. Second, the subsequent Fukuoka criteria recommend that BD-IPMN should be surgically resected, even though BD-IPMN is associated with a comparatively lower risk of malignancy (Figure 1). In addition, the concept of risk stratification to apply surgical resection for IPMN patients was considered for the first time in the Fukuoka guidelines, based on the previous study reevaluating the Sendai guidelines related to surveillance and surgery [33]. Specifically, "worrisome features" (cyst size > 3 cm, thickened and enhanced cyst walls, nonenhanced mural nodules, MPD size 5-9 mm, an abrupt change in the MPD caliber with distal pancreatic atrophy, and adjacent lymphadenopathy on imaging examinations and acute pancreatitis) and "high-risk stigmata" (obstructive jaundice, enhanced solid component and MPD size > 10 mm) were distinguished. Interestingly, a paper assessed the guidelines regarding to MPD diameter in IPMN [34]. Third, it is notable that the definition of "highrisk stigmata" and "worrisome features" was nothing changed in most recent guidelines in 2017 (Table 1). Subject to this distinction, performing EUS in the case of IPMN with "worrisome features" was recommended in the guidelines. In brief, minor revisions about size of enhancing mural nodule, serum level of CA19-9 and cyst growth rate were simply added in the revised international guidelines in 2017 (Figure 1). Thus, EUS has started to play a definitive role in the clinical course of IPMN patients. It seems that the concept of these revised guidelines is to identify malignancy in IPMN as often as possible. However, whether the new indexes, such as the growth speed of the cyst diameter or the age dependency of therapeutic options should be included or not is still controversial. Moreover, further analyses of the validity of the terms "worrisome features" and "high-risk stigmata" are needed.

Meanwhile, the AGA guidelines recommend that surveillance by EUS for IPMN with at least two high-risk features (cyst size > 3 cm, dilated MPD > 10 mm, and/or the presence of an associated solid component) is adequate. In addition, they strongly suggested that high-risk IPMN patients should be gathered in specialized centers for surgical treatment and postoperative surveillance by non-invasive MRI and should be followed every two years (Figure 2). According to the successive amendments of the guidelines, the guidelines have gradually been shifted to select less aggressive surgical treatment for BD-IPMN and more cost-effective surveillance and/or treatment. On the other hand, it is also true that high-risk IPMN patients have been overlooked or not followed, leading to malignant progression. It seems that the background concept of the AGA guidelines has shifted to have a greater emphasis on the cost effectiveness of the surveillance. Finally, the most recent revisions of international guidelines raised questions of invasive carcinoma and high-grade dysplasia from IPMN, the appropriate way of surveillance and postoperative follow-up of IPMN [10].

# Future Initiatives for the Next Guidelines and Clinical Trials of IPMN Management

After the first proposal of the international guidelines for the management of IPMN in 2006, the adjusted guidelines were published for the better analysis of the indications for surgical treatment and for postoperative

Table 1. Current Internationa	I Guidelines for IPMN.
-------------------------------	------------------------

<b>Current International Guidelines</b>	(Fukuoka criteria) for IPMN

#### High-risk stigmata

- 1. Pancreatic head cystic lesions with obstructive jaundice
- 2. Enhanced solid components in pancreatic cystic lesions
- 3. Main puncreatic duct size  $\geq 10$ mm

#### Worrisome features

- 1. Pancreatic cyst size ≥ 30mm
- 2. Thickened and enhanced cyst walls
- 3. Non-enhanced mural nodules
- 4. Main pancreatic duct size 5-9 mm
- 5. Main pancreatic duct stenosis with distal pancreatic atrophy
- 6. Adjacent lymphadenopathy on imaging examinations
- 7. Acute pancreatitis

surveillance in invasive IPMN patients and of the followup period in low-risk IPMN patients. However, we think that better detection of malignancy in IPMN should be managed by EUS and/or the other imaging modalities. This may be a controversial matter, and some reconsideration to the current consensus guidelines is necessary to allow more accurate prediction of malignancy in IPMN.

We should re-evaluate whether the duration of 2-3 years of follow-up surveillance by CT/MRI for the cases of low risk IPMN (cyst size < 1 cm), which was decided in the revised international guidelines, is appropriate or not. Additionally, whether the suspension of surveillance after 5 years of unaltered disease condition, as described in the AGA guidelines, is really acceptable or not should also be reassessed in consideration of the notion that IPMN has a marked malignant potential. Furthermore, current international guidelines give no definitive guidance for when the surveillance of malignancy in IPMN can be stopped. The other matter of concern is that all of the guidelines were established on the basis of just a few reliable sources. Consequently, further consideration will be needed to yield any findings about the differences between the guidelines. The differences in malignancy frequency depending on the presence or absence of "worrisome features" or "high-risk stigmata" should be clarified, and the results should be included in future guidelines.

In addition, we suggest that the differences between IPMN-derived PDAC and IPMN-concomitant PDAC should be mentioned in future guidelines due to the difficulty in distinguishing PDAC occurrence from adjacent areas of IPMN. A study from a group of the Japan Pancreas Society demonstrated the clinicopathological features of these two entities and compared them with those of ordinary PDAC [1]. Actually, cases of IPMN-concomitant PDAC were reported [2, 3], and the development of PDAC apart from IPMN has also been reported [4, 5]. Thereafter, the sensitivity and the specificity of imaging modalities including EUS, US, CT and MRI in identifying IPMN-derived PDAC and IPMN-concomitant PDAC were compared, and the comparative superiority of EUS was demonstrated in the study [17]. Taken together, the differences between IPMN-derived PDAC and IPMN-concomitant PDAC are ambiguous, and clear criteria are needed.

In other respects, we cannot neglect recent studies that demonstrated that positive *GNAS* mutations can be

useful markers for differential diagnosis of IPMN with a malignancy potential from the other innocuous pancreatic cysts; these mutations can also be conservatively followedup [35, 36]. To confirm the utility of molecular analysis, we must determine the clinical benefits, safety and risk of EUS-FNA based on the several pros and cons reports [37, 38, 39, 40].

## CONCLUSION

We reviewed the differences between the current guidelines and the diagnostic significance of EUS for the management of malignancy in IPMN. Because the current available guidelines are still insufficient and contain several inconsistencies that preclude us from achieving our ultimate purpose of detecting malignancy in IPMN at a curable stage without any misdiagnoses, further investigations and ameliorations focusing on the correct timing for surgery, post-operative surveillance in invasive IPMN patients and follow-up period in low-risk IPMN patients are needed to establish trustworthy, universal criteria for the management of malignancy in IPMN of the pancreas.

## **Funding Sources**

The project described was supported by the National Institutes of Health through grant numbers NIH/NCI P01 CA163200-01A1.

#### **Conflicts of Interest**

The authors declare that they have no conflicts of interest associated with this article.

#### References

1. Yamaguchi K, Kanemitsu S, Hatori T, Maguchi H, Shimizu Y, Tada M, et al. Pancreatic ductal adenocarcinoma derived from IPMN and pancreatic ductal adenocarcinoma concomitant with IPMN. Pancreas 2011; 40:571-580. [PMID: 21499212]

2. Yamaguchi K, Ohuchida J, Ohtsuka T, Nakano K, Tanaka M. Intraductal papillary mucinous tumor of the pancreas concomitant with ductal carcinoma of the pancreas. Pancreatology 2002; 2:484-490. [PMID: 12378117]

3. Kamisawa T, Tu Y, Egawa N, Nakajima H, Tsuruta K, Okamoto A. Malignancies associated with intraductal papillary mucinous neoplasm of the pancreas. World J Gastroenterol 2005; 11:5688-5690. [PMID: 16237766]

4. Uehara H, Nakaizumi A, Ishikawa O, Iishi H, Tatsumi K, Takakura R, et al. Development of ductal carcinoma of the pancreas during follow-up of branch duct intraductal papillary mucinous neoplasm of the pancreas. Gut 2008; 57:1561-1565. [PMID: 18477671]

5. Tada M, Kawabe T, Arizumi M, Togawa O, Matsubara S, Yamamoto N, et al. Pancreatic cancer in patients with pancreatic cystic lesions: a prospective study in 197 patients. Clin Gastroenterol Hepatol 2006; 4:1265-1270. [PMID: 16979953]

6. Tanaka M, Chari S, Adsay V, Fernandez-del Castillo C, Falconi M, Shimizu M, et al. International Association of Pancreatology: International consensus guidelines for management of intraductal papillary mucinous neoplasms and mucinous cystic neoplasms of the pancreas. Pancreatology 2006; 6:17-32. [PMID: 16327281]

7. Tanaka M, Fernández-del Castillo C, Adsay V, Chari S, Falconi M, Jang JY, et al. International Association of Pancreatology: International consensus guideline 2012 for the management of IPMN and MCN of the pancreas. Pancreatology 2012; 12:183-197. [PMID: 22687371]

8. Nagai K, Doi R, Ito T, Kida A, Koizumi M, Masui T, et al. Single-institution validation of the international consensus guidelines for treatment of branch duct intraductal papillary mucinous neoplasms of the pancreas. J Hepatobiliary Pancreat Surg 2009; 16:353-358. [PMID: 19280108]

9. Grützmann R, Niedergethmann M, Pilarsky C, Klöppel G, Saeger HD. Intraductal papillary mucinous tumors of the pancreas: biology, diagnosis, and treatment. Oncologist 2010; 15:1294-1309. [PMID: 21147870]

10. Tanaka M, Fernández-Del Castillo C, Kamisawa T, Jang JY, Levy P, Ohtsuka T, et al. Revisions of international consensus Fukuoka guidelines for the management of IPMN of the pancreas. Pancreatology 2017; 17:738-753. [PMID: 28735806]

11. Tanaka M. Controversies in the management of pancreatic IPMN. Nat Rev Gastroenterol Hepatol 2011; 8: 56-60. [PMID: 21212775]

12. Tamura K, Ohtsuka T, Ideno N, Aso T, Kono H, Nagayoshi Y, et al. Unresectable pancreatic ductal adenocarcinoma in the remnant pancreas diagnosed during every-6-month surveillance after resection of branch duct intraductal papillary mucinous neoplasm: A case report. JOP 2013; 14: 450-453. [PMID: 23846946]

13. Vege SS, Ziring B, Jain R, Moayyedi P. Clinical Guidelines Committee; American Gastroenterology Association: American gastroenterological association institute guideline on the diagnosis and management of asymptomatic neoplastic pancreatic cysts. Gastroenterology 2015; 148: 819-822. [PMID: 25805375]

14. Goh BK, Thng CH, Tan DM, Low AS, Wong JS, Cheow PC, et al. Evaluation of the Sendai and 2012 International Consensus Guidelines based on cross-sectional imaging findings performed for the initial triage of mucinous cystic lesions of the pancreas: a single institution experience with 114 surgically treated patients. Am J Surg 2014; 208: 202-209. [PMID: 24530043]

15. Sahar N, Razzak A, Kanji ZS, Coy DL, Kozarek R, Ross AS, et al. New guidelines for use of endoscopic ultrasound for evaluation and risk stratification of pancreatic cystic lesions may be too conservative. Surg Endosc 2018; 32: 2420-2426. [PMID: 29288277]

16. 16. European Study Group on Cystic Tumours of the Pancreas. European evidence-based guidelines on pancreatic cystic neoplasms. Gut 2018; 67:789-804. [PMID: 29574408]

17. Kamata K, Kitano M, Kudo M, Sakamoto H, Kadosaka K, Miyata T, et al. Value of EUS in early detection of pancreatic ductal adenocarcinomas in patients with intraductal papillary mucinous neoplasms. Endoscopy 2014; 46: 22-29. [PMID: 24218310]

18. Ohno E, Hirooka Y, Itoh A, Ishigami M, Katano Y, Ohmiya N, et al. Intraductal papillary mucinous neoplasms of the pancreas: differentiation of malignant and benign tumors by endoscopic ultrasound findings of mural nodules. Ann Surg 2009; 249: 628-634. [PMID: 19300203]

19. Kubo H, Nakamura K, Itaba S, Yoshinaga S, Kinukawa N, Sadamoto Y, et al. Differential diagnosis of cystic tumors of the pancreas by endoscopic ultrasonography. Endoscopy 2009; 41: 684-689. [PMID: 19670136]

20. Choi SY, Kim JH, Yu MH, Eun HW, Lee HK, Han JK. Diagnostic performance and imaging features for predicting the malignant potential of intraductal papillary mucinous neoplasm of the pancreas: a comparison of EUS, contrast-enhanced CT and MRI. Abdom Radiol 2017; 42: 1449-1458. [PMID: 28144718]

21. Hwang J, Kim YK, Min JH, Jeong WK, Hong SS, Kim HJ. Comparison between MRI with MR cholangiopancreatography and endoscopic ultrasonography for differentiating malignant from benign mucinous neoplasms of the pancreas. Eur Radiol 2018; 28: 179-187. [PMID: 28779397]

22. Yamashita Y, Ueda K, Itonaga M, Yoshida T, Maeda H, Maekita T, et al. Usefulness of contrast-enhanced endoscopic sonography for discriminating mural nodules from mucous clots in intraductal papillary mucinous neoplasms: a single-center prospective study. J Ultrasound Med 2013; 32: 61-68. [PMID: 23269711]

23. Kobayashi N, Sugimori K, Shimamura T, Hosono K, Watanabe S, Kato S, et al. Endoscopic ultrasonographic findings predict the risk of carcinoma in branch duct intraductal papillary mucinous neoplasms of the pancreas. Pancreatology 2012; 12: 141-145. [PMID: 22487524]

24. Yoon WJ, Daglilar ES, Mino-Kenudson M, Morales-Oyarvide V, Pitman MB, Brugge WR. Characterization of epithelial subtypes of intraductal papillary mucinous neoplasm of the pancreas with endoscopic ultrasound and cyst fluid analysis. Endoscopy 2014; 46: 1071-1077. [PMID: 25208034]

25. Seo N, Byun JH, Kim JH, Kim HJ, Lee SS, Song KB, et al. Validation of the 2012 International Consensus Guidelines Using Computed Tomography and Magnetic Resonance Imaging: Branch Duct and Main Duct Intraductal Papillary Mucinous Neoplasms of the Pancreas. Ann Surg 2016; 263: 557-564. [PMID: 25822687]

26. Jang JY, Park T, Lee S, Kang MJ, Lee SY, Lee KB, et al. Validation of international consensus guidelines for the resection of branch duct-type intraductal papillary mucinous neoplasms. Br J Surg 2014; 101: 686-692. [PMID: 24668442]

27. Kim KW, Park SH, Pyo J, Yoon SH, Byun JH, Lee MG, et al. Imaging features to distinguish malignant and benign branch-duct type intraductal papillary mucinous neoplasms of the pancreas: a meta-analysis. Ann Surg 2014; 259: 72-81. [PMID: 23657084]

28. Walter TC, Steffen IG, Stelter LH, Maurer MH, Bahra M, Faber W, et al. Implications of imaging criteria for the management and treatment of intraductal papillary mucinous neoplasms - benign versus malignant findings. Eur Radiol 2015; 25: 1329-1338. [PMID: 25433414]

29. Sakamoto H, Kitano M, Komaki T, Imai H, Kamata K, Kimura M, et al. Small invasive ductal carcinoma of the pancreas distinct from branch duct intraductal papillary mucinous neoplasm. World J Gastroenterol 2009; 15: 5489-5492. [PMID: 19916181]

30. Yamaguchi K, Nakamura M, Shirahane K, Kawamoto M, Konomi H, Ohta M, et al. Pancreatic juice cytology in IPMN of the pancreas. Pancreatology 2005; 5: 416-421. [PMID: 15985766]

31. Yamaguchi T, Shirai Y, Ishihara T, Sudo K, Nakagawa A, Ito H, et al. Pancreatic juice cytology in the diagnosis of intraductal papillary mucinous neoplasm of the pancreas. Cancer 2005; 104: 2830-2836. [PMID: 16287152]

32. Hibi Y, Fukushima N, Tsuchida A, Sofuni A, Itoi T, Moriyasu F, et al. Pancreatic juice cytology and subclassification of intraductal papillary mucinous neoplasms of the pancreas. Pancreas 2007; 34: 197-204. [PMID: 17312458]

33. Nguyen AH, Toste PA, Farrell JJ, Clerkin BM, Williams J, Muthusamy VR, et al. Current recommendations for surveillance and surgery of intraductal papillary mucinous neoplasms may overlook some patients with cancer. J Gastrointest Surg 2015; 19:258-65. [PMID: 25373706]

34. Sugimoto M, Elliott IA, Nguyen AH, Kim S, Muthusamy VR, Watson R, et al. Assessment of a Revised Management Strategy for Patients With Intraductal Papillary Mucinous Neoplasms Involving the Main Pancreatic Duct. JAMA Surg 2017; 152:e163349. [PMID: 27829085]

35. Wu J, Matthaei H, Maitra A, Dal Molin M, Wood LD, Eshleman JR, et al. Recurrent GNAS mutations define an unexpected pathway for pancreatic cyst development. Sci Transl Med 2011; 20: 92ra66. [PMID: 21775669]

36. Singhi AD, Nikiforova MN, Fasanella KE, McGrath KM, Pai RK, Ohori NP, et al. Preoperative GNAS and KRAS testing in the diagnosis of pancreatic mucinous cysts. Clin Cancer Res 2014; 15: 4381-4389. [PMID: 24938521]

37. Hirooka Y, Goto H, Itoh A, Hashimoto S, Niwa K, Ishikawa H, et al. Case of intraductal papillary mucinous tumor in which endosonography-guided fine-needle aspiration biopsy caused dissemination. J Gastroenterol Hepatol 2003; 18: 1323-1324. [PMID: 14535994]

38. Ahmed K, Sussman JJ, Wang J, Schmulewitz N. A case of EUS-guided FNA-related pancreatic cancer metastasis to the stomach. Gastrointest Endosc 2011; 74: 231-233. [PMID: 21168837]

39. Ngamruengphong S, Xu C, Woodward TA, Raimondo M, Stauffer JA, Asbun HJ, et al. Risk of gastric or peritoneal recurrence, and long-term outcomes, following pancreatic cancer resection with preoperative endosonographically guided fine needle aspiration. Endoscopy 2013; 45: 619-626. [PMID: 23881804]

40. Yoon WJ, Daglilar ES, Fernández-del Castillo C, Mino-Kenudson M, Pitman MB, Brugge WR. Peritoneal seeding in intraductal papillary mucinous neoplasm of the pancreas patients who underwent endoscopic ultrasound-guided fine-needle aspiration: the PIPE Study. Endoscopy 2014; 46: 382-387. [PMID: 24619804]