## CASE REPORT

# A Case of Lipomatous Pseudohypertrophy of the Pancreas Diagnosed by Typical Imaging

Mikihiko Yasuda<sup>1</sup>, Yusuke Niina<sup>1</sup>, Masahiko Uchida<sup>1</sup>, Nao Fujimori<sup>1</sup>, Taichi Nakamura<sup>1</sup>, Takamasa Oono<sup>1</sup>, Hisato Igarashi<sup>1</sup>, Kousei Ishigami<sup>2</sup>, Yumi Yasukouchi<sup>3</sup>, Kazuhiko Nakamura<sup>1</sup>, Tetsuhide Ito<sup>1</sup>, Ryoichi Takayanagi<sup>1</sup>

Departments of <sup>1</sup>Medicine and Bioregulatory Science, <sup>2</sup>Clinical Radiology, and <sup>3</sup>General Internal Medicine, Graduate School of Medical Sciences, Kyushu University. Fukuoka, Japan

## ABSTRACT

**Context** Lipomatous pseudohypertrophy of the pancreas is an extremely rare disease, and is characterized by the replacement of pancreatic acinar cells with adipose tissue, although the pancreatic duct and islets are preserved. **Case report** We report the case of a 64-year-old female who was undergoing treatment for Hashimoto's disease at a nearby clinic. For the previous two years, she had experienced an unpleasant feeling in the upper abdominal area after eating oily foods. For the previous six months, she had also suffered from lower-back pain, and presented at our hospital. Abdominal computed tomography and magnetic resonance imaging revealed marked fat replacement over the entire pancreas. Endoscopic retrograde cholangiopancreatography revealed no anatomical abnormality or narrowing of the main pancreatic duct; the main pancreatic duct was normal up to the pancreatic tail and the branches of the pancreatic duct did not show any abnormalities. While the serum levels of the pancreatic enzymes were considerably low, according to the data of the pancreatic exocrine function test (N-benzoyl-tyrosyl-p-aminobenzoic acid test), endocrine function was maintained. On the basis of the abovementioned findings, we diagnosed lipomatous pseudohypertrophy of the pancreas is a very rare disease characterized by the disappearance of pancreatic exocrine tissue due to adipose tissue replacement, although the pancreatic duct and islets remain intact. Even though it has been suggested that the diagnosis of lipomatous pseudohypertrophy of the pancreas may be diagnosed solely by typical imaging findings and serological data.

## INTRODUCTION

Lipomatous pseudohypertrophy of the pancreas is an extremely rare disease, and only about a dozen cases of typical lipomatous pseudohypertrophy of the pancreas without abnormality or narrowing of the pancreatic duct have been reported. Lipomatous pseudohypertrophy of the pancreas is characterized by the replacement of pancreatic acinar cells with adipose tissue, although the pancreatic duct and islets are preserved [1, 2]. We recently treated a patient with lipomatous pseudohypertrophy of the pancreas who presented with symptoms of dyspepsia. The patient had

Received April 1st, 2010 - Accepted May 11th, 2010							
Keywords Endoscopic Pancreas	Adipose Retrograde;			ancreatography, Insufficiency;			
Correspondence Tetsuhide Ito Department of Medicine and Bioregulatory Science, Graduate School of Medical Sciences, Kyushu University, 3-1-1 Maidashi, Higashi-ku, Fukuoka 812-8582, Japan Phone: +81-92.642.5285; Fax: +81-92.642.5287 E-mail: itopapa@intmed3.med.kyushu-u.ac.jp Document URL http://www.joplink.net/prev/201007/10.html							

concurrent Hashimoto's disease and marked exocrine dysfunction which was indicated by the typical imaging findings of lipomatous pseudohypertrophy of the pancreas. We herein present a report of this case with lipomatous pseudohypertrophy of the pancreas diagnosed solely by typical imaging findings and serological data.

## CASE REPORT

A 64-year-old female presented with epigastric abdominal pain as her principal complaint and a past history of hypothyroidism, which was diagnosed at the age of 50 years; she was undergoing treatment at a nearby clinic. Her familial history revealed that her father had colorectal cancer, her mother had thyroid disease, and her brother had esophageal cancer. The patient did not smoke or drink. For the previous two years, she had experienced an unpleasant epigastric feeling after eating oily foods. She had suffered from regular episodes of lower-back pain for the previous six months, and presented at our hospital. Computed tomography (CT) images revealed fatty replacement over the entire pancreas; hence, the patient was hospitalized for detailed examination and treatment. At

Tabla 1	Laboratory	data on	admission.
Table L	, Laboratory	uata on	aumission.

	Value	Reference range			
Peripheral blood					
White blood cells	5,280 μL <sup>-1</sup>	(3,500-9,000)			
Neutrophils	48.7%	(40.0-70.0)			
Lymphocytes	46.2%	(18.0-53.0)			
Monocytes	3.2%	(2.0-12.0			
Eosinophils	1.5%	(1.0-4.0)			
Basophils	0.4%	(0-1.0)			
Red blood cells	$452 \text{ x} 10^4 / \mu \text{L}$	(385-465)			
Hemoglobin	11.5 g/dL	(12.0-16.0)			
Platelets	$17.3 \times 10^4 / \mu L$	(14.0-44.0)			
Serum		(2.1.0 1.1.0)			
Total proteins	6.6 g/dL	(6.7-8.3)			
Albumin	4.2 g/dL	(4.0-5.0)			
Total bilirubin	0.8  mg/dL	(0.3-1.2)			
AST	27 IU/L	(13-33)			
ALT	21 IU/L	(6-30)			
LDH	179 IU/L	(119-229)			
Alkaline phosphatase	341 IU/L	(115-359)			
GGT	16 IU/L	(119-35))			
Total cholesterol	199 mg/dL	(128-219)			
Triglyceride	138 mg/dL	(30-149)			
Blood urea nitrogen	130  mg/dL 19 mg/dL	(8-22)			
Chemistry	1) IIIg/uL	(0 22)			
Na	142 mmol/L	(138-146)			
K	4.0 mmol/L	(3.6-4.9)			
Cl	106 mmol/L	(99-109)			
Ca	9.2  mg/dL	(8.7-10.3)			
HbA1c	6.0%	(4.3-5.8)			
Fasting blood sugar	123 mg/dL	(69-109)			
Pancreatic amylase	2 U/L	(8-54)			
Lipase	2 U/L 8 U/L	(16-51)			
TSH	2.74 µU/mL	(0.27-4.20)			
Free-T4	1.32 ng/dL	(1.00-1.80)			
CRP	0.10  mg/dL	(0-0.10)			
Immunology	0.10 mg/uL	(0-0.10)			
Thyroid antibody	Less than 1.0 U/L	(0-1.0)			
Anti thyroid peroxydase	59.5 U/mL	(0-1.0)			
antibody	59.5 0/IIIL	(0-7.0)			
Thyroglobulin antibody	3.4 U/mL	(0-0.3)			
HBV antigen	Negative	(0-0.5)			
		-			
HCV antibody Negative - 75g-OGTT impaired glucose tolerance pattern					
HOMA-R	3.0	(0-2.5)			
	5.0	(0-2.3)			
Glucagon test	15 ng/mI	(Greater than 1.2)			
Delta C-peptide reaction	1.5 ng/mL	(Greater than 1.2)			

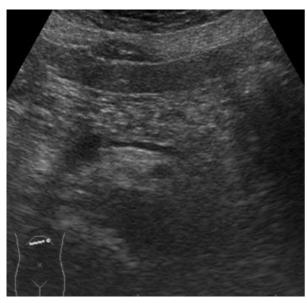

**Figure 1**. Ultrasonography. The pancreatic parenchyma is markedly heterogeneous and demarcated from the neighboring tissues by a hazy borderline. The main pancreatic duct is not narrowed or enlarged, and no space-occupying lesion is visible.

the time of admission, her height was 159 cm, weight was 54 kg; and body-mass index was 21.6 kg/m<sup>2</sup>. Furthermore, physical examination did not show any abnormalities. Hematology and serum chemistry analysis (Table 1) revealed normal levels of white blood cells and platelets, mild anemia, normal levels of total protein, albumin and hepatobiliary enzymes, and a marked decrease in pancreatic amylase and lipase levels. Pancreatic exocrine function determined by an N-benzoyl-tyrosyl-p-aminobenzoic acid (BT-PBA) test was substantially low at 28.1%. The 75-gram oral glucose tolerance test (OGTT) revealed a borderline diabetic pattern; however, the preprandial blood glucose level was normal and HbA1c was slightly elevated to 6.0%. Endocrine insulin secretion determined by the glucagon tolerance test was within the normal range, with a delta C-peptide reaction of 1.5 ng/mL.

An esophagogastroduodenoscopy showed normal findings. Diseases such as reflux esophagitis and gastric ulcer were not observed. Ultrasonography (Figure 1) revealed a markedly heterogeneous pancreatic parenchyma demarcated from the neighboring tissues. The main pancreatic duct was not narrowed or dilated, and no tumor was detected. A CT image is shown in Figure 2. Plain CT (Figure 2a)

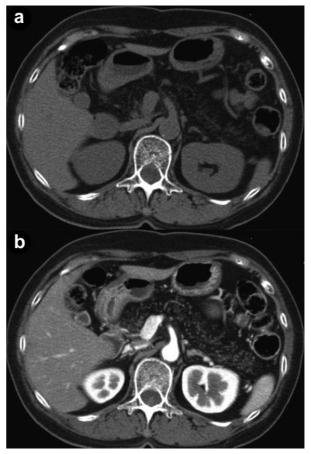

Figure 2. Computed tomography. a. Plain: the density of the pancreatic parenchyma is uniformly decreased to the same level as that of the surrounding fatty tissue. b. Contrast-enhanced: the entire pancreatic parenchyma is absent and only a contrast-enhancing net-like shadow is observed.

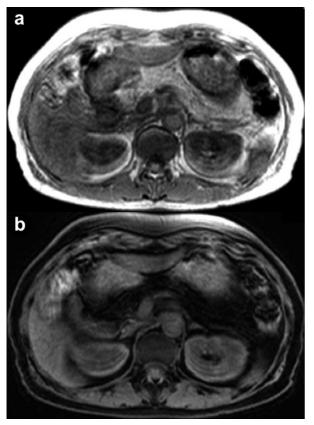

Figure 3. Magnetic resonance imaging. a. T1-weighted image b. T1-weighted image (fat suppression): the entire pancreas is completely absent.

revealed that the density of the pancreatic parenchyma had uniformly decreased to the same level as that of the surrounding fatty tissue. Contrast-enhanced CT (Figure 2b) revealed that the entire pancreatic parenchyma was absent and only a contrast-enhancing net-like shadow was visible. The magnetic resonance imaging (MRI) image is shown in Figure 3. The T1-weighted image could confirm that the entire pancreas was completely absent on T1-weighted images (fat suppression) (Figure 3). Endoscopic retrograde cholangiopancreatography (ERCP; Figure 4) showed no anomalous arrangement of the pancreaticobiliary ducts or pancreatic duct anomaly. Furthermore, obstruction, narrowing or dilatation of the main pancreatic duct was not observed. The branches of the pancreatic ducts appeared normal on the ERCP image. No abnormalities were observed in the bile duct.

On the basis of the above findings, we diagnosed the case as lipomatous pseudohypertrophy of the pancreas for the following reasons: the entire pancreas was substantially replaced with fat and pancreatic exocrine dysfunction was noted while pancreatic endocrine function was maintained; moreover, no anomaly of the pancreatic duct or obstruction of the main pancreatic duct was found. Since the patient showed the signs and symptoms of pancreatic exocrine dysfunction, we started treatment with an appropriate dose of digestive enzymes (berizyme 6 g/day and pancreatin 6 g/day). The patient showed improvement and is now receiving treatment at the outpatient clinic.

## DISCUSSION

The replacement of the entire pancreas with increasing amounts of adipose tissue and the consequent enlargement of the pancreas were first described by Hantelmann [1] in 1931. This disease was later named lipomatous pseudohypertrophy of the pancreas. Siegler [2] characterized lipomatous pseudohypertrophy of the pancreas as follows: 1) increase in the size and weight of the pancreas and morphologically uniform enlargement of the pancreas; 2) almost complete absence of the pancreatic exocrine tissue due to pathological replacement with adipose tissue; and 3) preservation of the system of ducts and islets.

Lipomatous pseudohypertrophy of the pancreas might be caused by viral infection and an abnormal metabolism [3], but the specific etiology remains unknown due to the very low number of cases. Complication with chronic hepatic disease is relatively common, and only a few researchers have confirmed the association between lipomatous pseudohypertrophy of the pancreas and hepatic illness [4, 5, 6]. However, some patients do not have any hepatic disorders, as in this case, and therefore, further investigation of this topic is required.

When making a differential diagnosis, the following disorders need to be considered in relation to lipomatous pseudohypertrophy of the pancreas: obesity, diabetes and age-related pancreatic fat infiltration. Olsen [7] investigated the autoptic findings of 349 cases and observed that different levels of pancreatic fat infiltration were present in all cases, indicating that pancreatic infiltration is associated with aging and obesity. Many patients with diabetes often show similar fat infiltration. However, the imaging findings of these patients revealed a remnant pancreatic parenchyma with uneven fat infiltration, which is

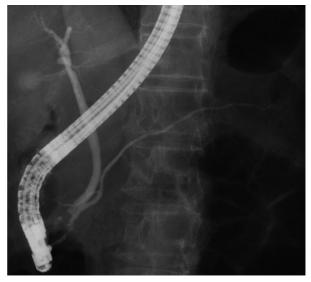

Figure 4. Endoscopic retrograde cholangiopancreatography: There is no anomalous arrangement of the pancreaticobiliary ducts or any anomaly of the pancreatic ducts. Obstruction, narrowing or dilatation of the main pancreatic duct is not observed. The pancreatic duct branches appear normal. No abnormalities of the bile duct are observed.

different from the uniform fatty replacement obtained in the present case. Meanwhile, fatty replacement associated with the obstruction of the main pancreatic duct induced by pancreatic cancer or chronic pancreatitis should be distinguished from lipomatous pseudohypertrophy of the pancreas. In the present case, ERCP did not reveal any narrowing or obstruction of the main pancreatic duct, and CT, MRI and endoscopic ultrasonography did not indicate any tumor in the pancreas. Further, liposarcoma should also be distinguished from lipomatous pseudohypertrophy of the pancreas; factors such as the presence/absence of jaundice, morphological uniformity/non-uniformity, and imaging of the pancreatic ducts are useful in identifying lipomatous pseudohypertrophy of the pancreas.

Lipomatous pseudohypertrophy of the pancreas was originally discovered and reported in many young patients [1, 3]; however, in recent years, middle-aged and elderly people have commonly been reported to have lipomatous pseudohypertrophy of the pancreas [5, 8, 9]. In several patients, lipomatous pseudohypertrophy of the pancreas was diagnosed during autopsy or surgery [1, 3, 4, 5, 6, 8, 9, 10, 11]. In our case, lipomatous pseudohypertrophy of the pancreas was diagnosed by CT and MRI which showed typical images of fatty replacement over the entire pancreas. Given the recent advances in diagnostic imaging technology, additional cases of lipomatous pseudohypertrophy of the pancreas patients will be able to be diagnosed by imaging examinations, as in our case. It is important to confirm that the pancreatic ducts appear normal in CT and MRI images and no abnormality be detected in ERCP. Further, more pancreatic endocrine/ exocrine function test results should indicate more damage to pancreatic exocrine function as compared to endocrine function. Until now, few cases with malignant diseases have been reported. Altinel et al. have recently reported five cases of lipomatous pseudohypertrophy of the pancreas [12], but information about the main pancreatic duct was not noted. In this report, 4 patients underwent surgical resection, 3 of whom were diagnosed preoperatively as having ductal adenocarcinoma. The differences between lipomatous pseudohypertrophy of the pancreas and pancreatic cancer will have to be examined and compared when more case reports are available.

Since lipomatous pseudohypertrophy of the pancreas is a benign disease, follow-up observation is the basic approach after diagnosis. However, considerable pancreatic exocrine dysfunction is often present in lipomatous pseudohypertrophy of the pancreas, and certain symptoms may be induced as observed in this case. An appropriate dose of digestive enzymes should be prescribed for such patients. Furthermore, since the cause of lipomatous pseudohypertrophy of the pancreas is unknown and there have been few reports, periodic and strict follow-up observation is considered important. In conclusion, we have reported a case of lipomatous pseudohypertrophy of the pancreas presenting with indigestion, marked impairment of pancreatic exocrine function, and demonstrating typical imaging findings of lipomatous pseudohypertrophy of the pancreas. It has been suggested that the diagnosis of lipomatous pseudohypertrophy of the pancreas be based on histological findings, but this case has indicated the possibility that lipomatous pseudohypertrophy of the pancreas may be diagnosed solely by typical imaging findings and serological data.

**Conflict of interest** The authors have no potential conflict of interest

## References

1. Hantelmann W. Fettsucht und Atrophie der Bauchspecicheldruse bei Jungendlichen. Virchows Arch 1931; 282:630-42.

2. Siegler DI. Lipomatous pseudohypertrophy of the pancreas associated with chronic pulmonary suppuration in an adult. Postgrad Med J 1974; 50:53-5. [PMID 4464502]

3. Hoyer A. Lipomatous pseudohypertrophy of the pancreas with complete absence of exocrine tissue. J Pathol Bacteriol 1949; 61:93-100.

4. Yoshimura N, Hayashi S, Fukushima Y. Diffuse Mallory bodies in the liver, diffuse Lewy bodies in the brain and diffuse fat replacement (lipomatous pseudohypertrophy) of the pancreas in a patient with juvenile Parkinson's disease. Acta Pathol Jpn 1992; 42:826-31. [PMID 1471530]

5. Sasaki M, Nakanuma Y, Ando H. Lipomatous pseudohypertrophy of the pancreas in a patient with cirrhosis due to chronic hepatitis. Pathol Int 1998; 48:566-8. [PMID 9701022]

6. Kuroda N, Okada M, Toi M, Hiroi M, Enzan H. Lipomatous pseudohypertrophy of the pancreas: further evidence of advanced hepatic lesion as the pathogenesis. Pathol Int 2003; 53:98-101. [PMID 12588437]

7. Olsen TS. Lipomatosis of the pancreas in autopsy material and its relation to age and overweight. Acta Pathol Microbiol Scand A 1978; 86:367-73. [PMID 716899]

8. Nakamura M, Katada N, Sakakibara A, Okumura N, Kato E, Takeichi M, et al. Huge lipomatous pseudohypertrophy of the pancreas. Am J Gastroenterol 1979; 72:171-4. [PMID 474558]

9. Bralet MP, Terris B, Brégeaud L, Ruszniewski P, Bernades P, Belghiti J, Fléjou JF. Squamous cell carcinoma and lipomatous pseudohypertrophy of the pancreas. Virchows Arch 1999; 434:569-72. [PMID 10394894]

10. Robson HN, Scott GB. Lipomatous pseudohypertrophy of the pancreas. Gastroenterology 1953; 23:74-81. [PMID 13021337]

11. Beresford OD, Owen TK. Lipomatous pseudohypertrophy of the pancreas. J Clin Pathol 1957; 10:63-6. [PMID 13406076]

12. Altinel D, Basturk O, Sarmiento JM, Martin D, Jacobs MJ, Kooby DA, Adsay NV. Lipomatous pseudohypertrophy of the pancreas: a clinicopathologically distinct entity. Pancreas 2010; 39:392-7. [PMID 19904221]