# CASE REPORT

# A Case of a Solid Renal Mass Together with a Cystic Pancreatic Lesion in a 50-Year-Old Patient

Asunción María Gonzalvez Gasch<sup>1</sup>, Carlos Mirete Ferrer<sup>3</sup>, Raquel Laveda Cano<sup>2</sup>, Javier Satorres Rosas<sup>1</sup>

<sup>1</sup>Department of Internal Medicine and <sup>2</sup>Department of Gastroenterology, San Jaime Hospital. Torrevieja, Alicante, Spain. <sup>3</sup>Department of Internal Medicine, San Vicente Hospital. Alicante, Spain

### ABSTRACT

**Context** Pancreatic cysts may be incidentally detected in asymptomatic patients evaluated for other clinical manifestations. Microcystic adenomas are particularly rare among pancreatic cyst neoplasms. They are benign lesions and can present as solitary pancreatic tumors or as a radiological manifestation combined with other cystic and tumoral lesions affecting different organs.

Case report A 50-year-old man presented with hematuria. A computed tomography scan of the abdomen showed a 9-centimeter renal mass in the left kidney consistent with a renal-cell carcinoma as well as a cystic lesion of pancreas. the head the The histopathological study of the cystic mass, following a computed tomography guided biopsy, showed a microcystic adenoma. Therefore, further studies were performed so as to assess the relationship between both lesions and determine the final diagnosis.

**Conclusions** Microcystic adenomas are exceedingly rare tumors among pancreatic cysts. The combination of a solid renal mass and a pancreatic cystic lesion should lead to a broad differential diagnosis. Pancreatic magnetic resonance imaging has been proven to be particularly useful in evaluating cystic

masses. The presence of walls and internal septations in the pancreatic mass with gadolinium enhancement should raise the possibility of an underlying Von Hippel-Lindau syndrome.

## **INTRODUCTION**

Renal-cell carcinoma is responsible for most solid renal lesions, hematuria being the most common clinical presentation (50-60%) [1]. However, early-warning signs are often missing, resulting in a delayed diagnosis and advanced metastatic disease. Dynamic intravenous contrast-enhanced computed tomography (CT) is used in the evaluation of every renal mass to define its characteristics and determine the extent of the lesion [2]. Abdominal CT may depict a pancreatic lesion which has remained asymptomatic until that point. In fact, this condition has been reported as the most usual way of presenting pancreatic cystic lesions [3]. Although cystic neoplasms represent less than 10% of the pancreatic neoplasms [4], cystic pancreatic lesions are increasingly being detected owing the generalized use of abdominal to ultrasonography, CT and magnetic resonance imaging (MRI) for the evaluation of different conditions. Microcystic adenoma is a rare pancreatic cystic lesion [4, 5] and when

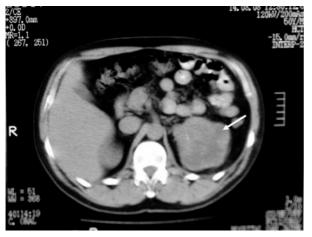

**Figure 1.** An abdominal computed tomography scan shows a large solid renal mass in the left kidney (white arrow).

renal-cell linked with carcinoma. the possibility of a neoplasia syndrome may arise. Von Hippel-Lindau disease (VHLD) results from a mutation in the VHL gene leading to the development of several benign and malignant lesions in different organs, characteristically, cystic and vascular lesions [6]. We describe the case of a patient presenting with hematuria due to a renal-cell carcinoma in which a pancreatic lesion was visualized on the imaging study of the renal mass.

### **CASE REPORT**

A 50-year-old man was admitted to the San Jaime Hospital (Torrevieja, Alicante, Spain) following a two-day history of hematuria without back or abdominal pain. He also did not show dysuria, tenesmus, fever, weight loss or anorexia.

The patient had been well until three months earlier when he presented with back pain and hematuria in another institution. He was successfully treated with antibiotics and remained asymptomatic thereafter.

His past medical history revealed hypercholesterolemia and a 50 g alcohol daily intake. He had had a right renal cyst operated on 12 years before.

On physical examination, he was a healthyappearing patient. He was afebrile with normal blood pressure and abdomen exploration was unremarkable. The initial laboratory findings revealed no abnormalities except for creatinine 1.3 mg/dL (115 mmol/L; reference range: 44.25-110 mmol/L), total cholesterol 239 mg/dL (6.1 mmol/L; reference range: 3.7-5.18 mmol/L), LDL cholesterol 162 mg/dL (4.1 mmol/L; reference range: 0-3.79 mmol/L) and uric acid 7.7 mg/dL (0.45 mmol/L; reference range: 0.14-0.41 mmol/L). Urinalysis was positive for blood, and a urine culture was negative.

An abdominal ultrasonography was performed in the Emergency Room showed a solid 8x8 cm mass in the left kidney and a simple cyst in the right kidney.

The admitting diagnosis of the treating physician was hematuria due to a renal cell carcinoma. Abdominal CT for extension study identified a 9 cm renal mass in the left kidney with areas of necrosis (Figure 1) and a heterogeneous mass in the head of the pancreas measuring 5 cm in diameter. Thus, a new medical approach was needed.

Cancer antigen (CA) 19.9 level was normal. A fine needle aspiration of the pancreatic mass was performed; however, the sample was not suitable for pathological diagnosis. We therefore asked for a CT-guided biopsy of the pancreatic mass. In the meantime between both pathological studies, a pancreatic MRI was performed, revealing clusters of simple cysts all over the pancreas (head, corpus and tale) as well as a 5 cm lobulated mass at the head of the pancreas containing multiple cysts with thin walls and internal septations,

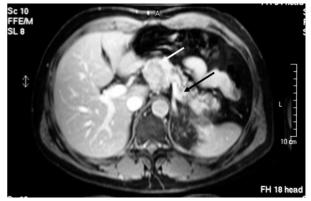

**Figure 2.** Abdominal magnetic resonance imaging reveals a lobulated mass in the head of the pancreas (white arrow) containing cysts and clusters of simple cysts over the pancreas (black arrow).

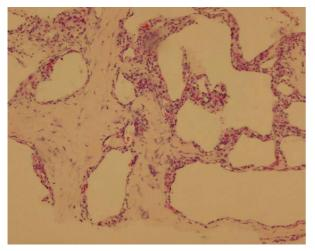

**Figure 3.** Pancreatic microcystic adenoma. Hematoxylin-eosin (H&E) staining.

showing high signal on T2-weighted images and with gadolinium enhancement of septations (Figure 2). These findings suggested a microcystic adenoma which was later confirmed in the pathological specimen (Figures 3 and 4). Signs for VHLD were then actively searched for.

No retinal angiomas were seen on dilated eye examination. A cerebellar hemangioblastoma measuring 1 cm in diameter was easily assessed by contrast-enhanced T1-weighted craniospinal MRI (Figure 5). A second welldefined lesion, also with 1 cm in diameter was found in the spinal cord (Figure 6). Without typical contrast-enhancement in the MRI, the most probable radiological diagnosis is a cyst. The final diagnosis was, therefore, VHLD.

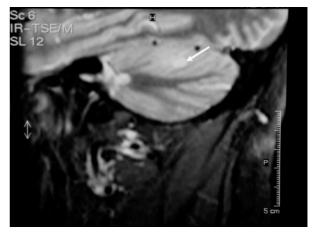

**Figure 5.** Craniospinal magnetic resonance imaging demonstrates a cerebellar haemangioblastoma (white arrow).

#### DISCUSSION

Renal-cell carcinoma accounts for 80-85% of malignant kidney tumors [1]. All potentially malignant localized lesions require surgery [7], allowing pathological diagnosis of the tissue obtained at surgery. Although other histologic types of renal cancer could present as a 9 cm heterogeneous renal mass [1], they are treated in the same way as renal-cell Therefore, since carcinoma. renal-cell carcinoma is responsible for most malignant renal lesions, the differential diagnosis was focused on the pancreatic mass whose etiology was far more doubtful.

As in many other cases, the patient showed no particular signs or symptoms related to the

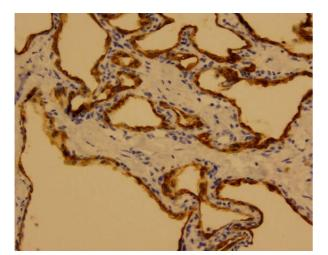

**Figure 4.** Pancreatic microcystic adenoma. Immunohistochemical study.

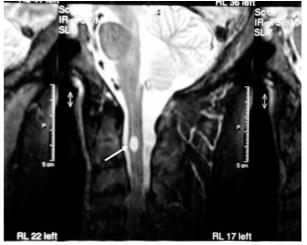

Figure 6. Craniospinal magnetic resonance imaging demonstrates a spinal cord cyst (white arrow).

cystic pancreatic lesion which had been detected by the abdominal CT performed for the evaluation of the renal mass [3]. Despite the fact that his past medical history showed no recurrent attacks of upper abdominal pain and he had never been admitted for acute pancreatitis, the possibility of a pancreatic pseudocyst or chronic pancreatitis had to be considered in the differential diagnosis of the cystic pancreatic mass owing to the alcohol abuse. Similarities in the radiological presentation have previously been described with pancreatic cysts, pancreatic pseudocysts [8] and chronic pancreatitis [9].

Pancreatic metastasis from renal-cell carcinoma is a rare presentation. However, this condition has already been reported [10, 11]; in fact, the most common primary tumor origin of solitary pancreatic metastasis is renal-cell carcinoma. A pathological study is required to differentiate primary and secondary pancreatic tumors.

Although dynamic intravenous contrastenhanced CT is an accurate technique for detecting and characterizing a pancreatic mass [2], an MRI with intravenous gadolinium is superior to CT in evaluating some findings. MRI may depict additional septa or enhancement [12, 13]. The evaluation of the pancreatic mass with MRI in this particular patient identified the cystic lesion and was particularly useful in determining the presence of thin walls and internal septations with gadolinium enhancement, which is

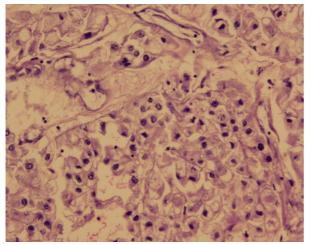

**Figure 7.** Renal-cell carcinoma. Hematoxylin-eosin (H&E) staining.

typical in microcystic adenomas [14]. Pancreatic cysts occur in approximately 40% of patients with VHLD while microcystic adenomas are less common, with a reported incidence of 4% [5]. Interestingly, a recent review article of pancreatic cystic neoplasms [4] adds a lot of information regarding the pathology, diagnosis and management of these tumors. Chromosomal alterations of the gene for VHLD have been found in DNA extracted from many microcystic adenomas in several series [15]. They are benign lesions [16] and, although management has not been fully established, if the likelihood of these lesions becoming symptomatic is very low, treatment non-invasive with continued radiological observation is acceptable [4, 17]. Hemangioblastomas of the central nervous system are the most common tumors in VHLD, affecting 60-80% of all patients [18]. They are normally placed in the cerebellum or the spinal cord, and associated cysts occur in 30-80% of hemangioblastomas. A cerebellar hemangioblastoma was found in our patient together with a well-defined spinal lesion consistent with a cyst.

The combination of renal-cell carcinoma, pancreatic microcystic adenoma, pancreatic cysts and cerebellar hemangioblastoma provides the diagnosis of VHLD. The patient had no past familiar history of VHLD, suggesting a type 1 VHLD. It is an autosomal dominant neoplasia syndrome resulting from a mutation in the VHL gene on chromosome This mutation leads 3 [19]. to the development of benign and malignant lesions in many different organs [6], including: the system central nervous (brainstem, cerebellum. spinal cord), retina. endolymphatic sac, adrenal glands, pancreas, kidnevs. epididymis (male) and broad ligament (female). In 1996, there were more than 137 distinct mutations reported in affected families, including missense, nonsense, microdeletion, insertion, deletion and splice site [20]. Any of these mutations can be detected in nearly 100% of the affected families [21]; however, genetic testing is a challenge in de novo cases. Only 20% of such patients test positive in genetic studies [22].

Although genetic studies are not needed for the diagnosis of VHLD, the patient was found to have a deletion of exon 3 of the VHL gene. His relatives are now being tested for VHLD; he has no children to be studied.

Since the renal-cell carcinoma was 9 cm in diameter and perinephric fat was involved, the kidney could not be preserved and a total nephrectomy (including perirenal fat) was performed as recommended [23]. The diagnosis was confirmed by the pathological sample (Figure 7). The patient is now symptom-free and is being followed in outpatient consultation. Because VHLD is a chronic problem with a high frequency of new lesions arising with time and the recurrence of those already treated [17], patients need to be included in a routine scheduled follow-up for screening and early diagnosis which has been proven to increase median survival [24]. The recommended tests [17] in VHLD type 1 are: ophtalmoscopy, plasma or 24 h urinary catecholamines, MRI of craniospinal axis and abdomen (both radiological CT of after explorations before and contrast infusion) and audiological function tests only if clinically indicated. All the screening tests are performed yearly.

However, the optimal screening test for abdominal manifestations of patients with VHLD remains unclear though. Abdominal ultrasound has poor sensitivity and a negative predictive value especially for adrenal and pancreatic lesions. CT abdominal examination remains an excellent test for screening and is fully accepted by most physicians [17], who use MRI only in patients with renal impairment or contrast allergy. However, many authors believe that MRI provides high definition abdominal imaging without radiation risk [14], which is especially important in young patients with VHLD who need yearly screening radiological tests. Furthermore, MRI allows one to perform abdominal and craniospinal imaging in the same visit with only one injection of contrast, making it easier for the patient to cope with this chronic problem. It has also recently been reported [13] that MRI can provide more accurate information regarding renal cysts

than CT but additional studies are needed for the appropriate interpretation of MRI imaging of renal cysts.

With approximately 1 per 36,000 people affected [25], VHLD is a rare syndrome commonly affecting young patients with a mean age onset of symptoms and signs at 31 years of age [24]. Although in the present case the patient was a 50-year-old and he was admitted because of hematuria due to a renalcell carcinoma (that is know to be the main cause of death [24]), he is still alive.

In conclusion, our case illustrates two rare conditions. First, the delayed presentation of the symptoms and second, the presence of a pancreatic microcystic adenoma, which has only been reported in 4% of patients as noted above.

Received December 15<sup>th</sup>, 2004 - Accepted January 10<sup>th</sup>, 2005

**Keywords** Carcinoma, Renal Cell; Pancreas; Pancreatic Neoplasms

Abbreviations CA: cancer antigen; VHLD: Von Hippel Lindau disease

### Correspondence

Carlos Mirete Ferrer Avenida Oscar Esplá 11, 1°, pta. 1. 03130 Santa Pola, Alicante Spain Phone: +34-965.413.031 Fax: +34-965.677.072 E-mail: mirete\_car@gva.es

#### References

1. Kosary CL, McLaughlin JK. Kidney and renal pelvis. In: Miller BA, Ries LAG, Hankey BF, eds: SEER cancer statistics review, 1973-1990. Bethesda, MD, USA: National Cancer Institute, 1993. (NIH publication no. 93-2789, XI.1-XI.22).

2. Warshauer DM, McCarthy SM, Street L, Bookbinder MJ, Glickman MG, Richter J, et al. Detection of renal masses: sensitivities and specificities of excretory urography/linear tomography, US and CT. Radiology 1988; 169:363-5. [PMID 3051112] 3. Bassi C, Salvia R, Molinari E, Biasutti C, Faleoni M, Pederzoli P. Management of 100 consecutive cases of pancreatic serous cystadenoma: wait for symptoms and see at imaging or viceversa? World J Surg 2003; 27:319-23. [PMID 12607059]

4. Brugge WR, Lauwers GY, Sahani D, Fernandezdel Castillo C, Warshaw AL. Cystic neoplasms of the pancreas. N Engl J Med 2004; 351:1218-26. [PMID 15371579]

5. Hough DM, Stephens DH, Johnson CD, Binkowitz LA. Pancreatic lesions in von Hippel-Lindau disease: prevalence, clinical significance and CT findings. AJR Am J Roentgenol 1994; 162:1091-4. [PMID 8165988]

6. Friedrich CA. Von Hippel-Lindau syndrome: a pleomorphic condition. Cancer 1999; 86(11 suppl):2478-82. [PMID 10630173]

7. Robson CJ, Churchill BM, Anderson W. The results of radical nephrectomy for renal cell carcinoma. J Urol 1969; 101:297-301. [PMID 5765875]

8. Warshaw AL, Rutledge PL. Cystic tumors mistaken for pancreatic pseudocysts. Ann Surg 1987; 205:393-8. [PMID 3566376]

9. Luetmer PH, Stephens DH, Ward EM. Chronic pancreatitis: reassessment with current CT. Radiology 1989; 171:353-7. [PMID 2704799]

10. Yachida S, Fukushima N, Kanai Y, Nimura S, Shimada K, Yamamoto J, Sakamoto M. Pancreatic metastasis from renal cell carcinoma extending in the main pancreatic duct: a case report. Jpn J Clin Oncol 2002; 32:315-7. [PMID 12411571]

11. Robbins EG 2nd, Franceschi D, Barkin JS. Solitary metastasic tumors to the pancreas: a case report and review of the literature. Am J Gastroenterol 1997; 91:2414-7. [PMID 8931428]

12. Semelka RC, Shoenut JP, Magro CM, Kroeker MA, MacMahon R, Greenberg HM. Renal cancer staging: comparison of contrast-enhanced CT and gadolinium–enhancing fat-supressed spin-echo and gradient-echo MR imaging. J Magn Reson Imaging 1993; 3:597-602. [PMID 8347952]

13. Israel GM, Hindman N, Bosniak M. Evaluation of cystic renal masses: comparison of CT and MRI by using the Bosniak Classification System. Radiology 2004; 231:365-71. [PMID 15128983]

14. Tattersall DJ, Moore NR. Von Hipple-Lindau Disease: MRI of abdominal manifestations. Clin Radiol 2002; 57:85-92. [PMID 11977939]

15. Mohr VH, Vortmeyer AO, Zhuang Z, Libutti SK, Walther MM, Choyke PL, et al. Histopathology and molecular genetics of multiple cysts and microcysts (serous) adenomas of the pancreas in von Hippel-Lindau patients. Am J Pathol 2000; 157:1615-21. [PMID 11073821]

16. Hamilton SR, Aaltonen LA. Pathology and genetics of tumours of the digestive system. World Health Organization Cassification of Tumours. Vol 2. Lyon, France: IARC Press, 2000.

17. Lonser RR, Glenn GM, Walther M, Chew EY, Libutti SK, Linehan WM, et al. Von Hippel-Lindau disease. Lancet 2003; 361:2059-67. [PMID 12814730]

18. Wanebo JE, Lonser RR, Glenn GM, Oldfield EH. The natural history of central nervous system hemangioblastomas in patients with von Hipple-Lindau disease. J Neurosurg 2003; 98:82-94. [PMID 12546356]

19. Linehan WM, Lerman MI, Zbar B. Identification of the von Hippel-Lindau (VHL) gene. Its role in renal cancer. JAMA 1995; 273:564-70. [PMID 7837390]

20. Zbar B, Kishida T, Chen F, Schmidt L, Maher ER, Richards FM, et al. Germline mutation in the von Hippel-Lindau diease (VHL) gene in families from North America, Europe and Japan. Hum Mutat 1996; 8:348-57. [PMID 8956040]

21. Stolle C, Glenn G, Zbar B, Humphrey JS, Choyke P, Walther M, et al. Improved detection of germline mutations in the von Hipple-Lindau disease tumour suppressor gene. Hum Mutat 1998; 12:417-23. [PMID 9829911]

22. Sgambati MT, Stolle C, Choyke PL, Walther MM, Zbar B, Linehan WM, et al. Mosaicism in von Hippel-Lindau disease: lessons from kindreds with germline mutations identified in offspring with mosaic parents. Am J Human Genet 2000; 66:84-91. [PMID 10631138]

23. Motzer RJ, Bander NH, Nanus DM. Renal-cell carcinoma. N Engl J Med 1996; 335:865-75. [PMID 8778606]

24. Maher ER, Yates JR, Harries R, Benjamin C, Harris R, Moore AT, et al. Clinical features and natural history of von Hippel-Lindau disease. Q J Med 1990; 77:1151-63. [PMID 2274658]

25. Neumann HP, Wiestler OD. Clustering of features of von Hippel-Lindau syndrome: evidence for complex genetic locus. Lancet 1991; 337:1052-54. [PMID 1673491]